18062024-110612AM  
PREETI SHRASWAR

**Exam**

Accession #  
Exam Date  
Description  
Operator

18-06-2024





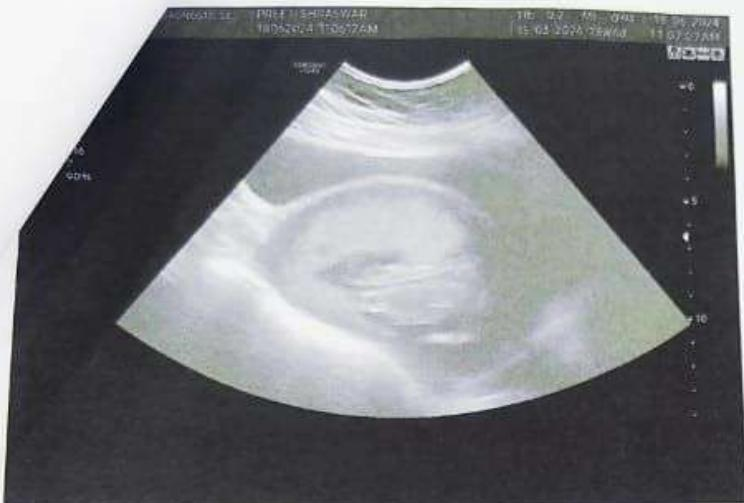

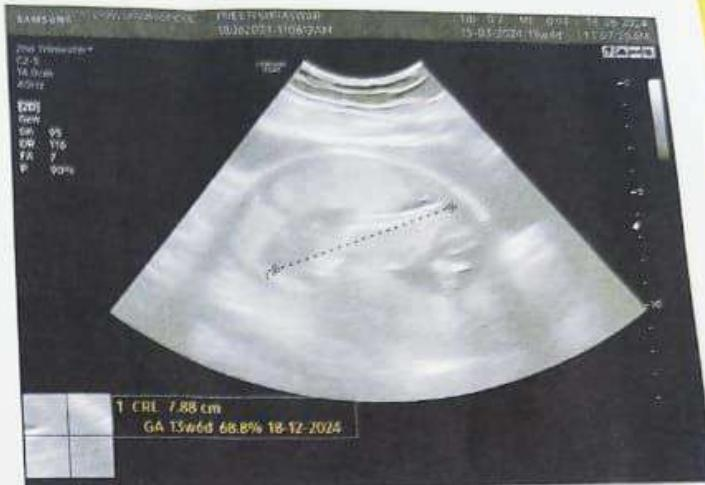

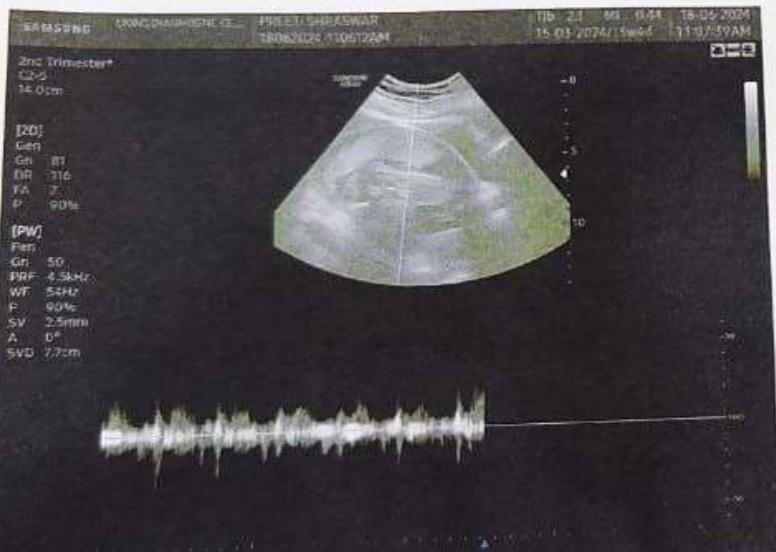

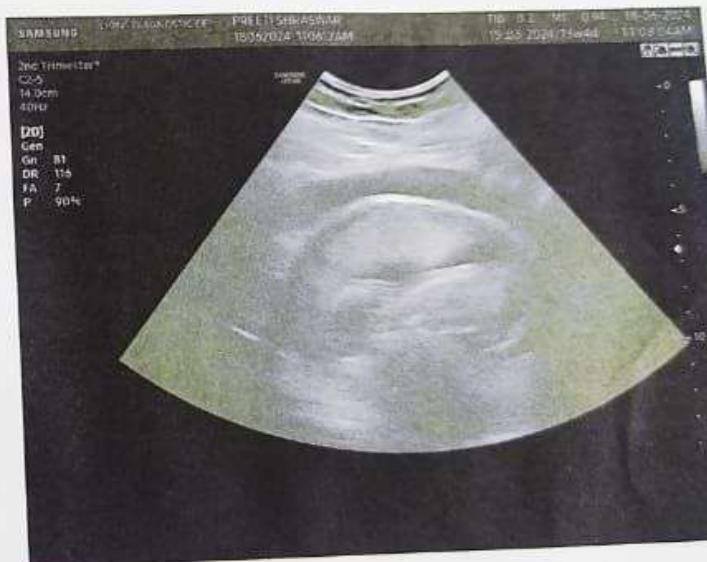

LION'S DIAGNOSTIC CENTER  
CANTONMENT BOARD GENERAL HOSPITAL  
CHAVANI AURANGABAD.

NAME : PREETI SHIRASWAL  
AGE : 30 YRS.  
SEX : F  
DATE : 18.06.2024

REF. BY DR. GEETA MALU MADAM  
M.B.B.S., D.G.O. (OBGY)  
STUDY : OBSTETRICS  
EXAMINED BY DR. JAYA SHINGARE  
M.B.B.S., D.M.R.E.

OBSTETRIC USG

L.M.P. 15.03.2024, G.A. 13 WEEKS 04 DAYS, E.D.D. 20.12.2024

E/O GESTATIONAL SAC +,  
E/O FOETAL POLE +,  
E/O CARDIAC ACTIVITY +,  
CRL - 7.88 CM

CORRESPONDING TO 13 WEEKS 06 DAYS.

EDD BY TODAYS USG - 18/12/2024

NUCHAL TRANSLUCENCY - 0.19 CM

NO ADNEXAL MASS  
NO POD COLLECTION

IMPRESSION - EARLY LIVE INTRA UTERINE PREGNANCY OF 13 WEEKS 06 DAYS MATURITY.

I DECLARE THAT I HAVE NEITHER DETECTED NOR DISCLOSED THE SEX OF THE FOETUS.

*J.S.*  
DR. JAYA SHINGARE  
M.B.B.S., D.M.R.E.

DR. JAYA M. SHINGARE  
MBBS DMRE (2002/08/2047)