

noble

IMAGING & DIAGNOSTIC CENTRE

107, Motiya Talab Road, Near GPO, Pathar Wali Gali, Bhopal (M.P.)
Ph.: 0785-4900503, 2740115, 2772215 Mob.: 9479531572, 8109384407, 8103206596



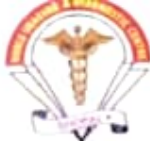

Dr. Sandeep Bansal
M.B.B.S., D.M.R.D. (Radiodiagnosis)
Consultant Radiologist & Ultrasonologist
Former Radiologist
Pt. Jyoti (Jyoti) Upadhyay Hospital, New Delhi
Lawahar Lal Hospital, Bhopal, Madhya Pradesh
Mob.: 9425338188
Email: sandeepbansal@gmail.com

| | | | |
|-----------|---|----------|------------------|
| Pt. Name: | MRS. SONALI | Age/Sex: | 25 Years /Female |
| Ref. By: | DR. SUGANDHA VERMA MD (OBS & GYNE) REG NO 5532 | Date: | 21/Jun/2024 |

USG EARLY OBSTETRIC

LMP- 11/04/2024, GA by LMP-10 weeks 1 day, EDD by LMP-16/01/2025

Gestational Parameters

CRL - 38.7 mm 10 wks 5 days +/- 0 wk 6 days.
GS - 44.2 mm 9 wks 3 days +/- 0 wk 6 days.

- FHR - 160 BPM.
- Yolk sac is seen
- EDD by USG-17/01/2025
- Placenta - Well formed decidual reaction noted around the gestational sac.
- Internal OS - Closed.
- Bilateral adnexa are normal.

IMPRESSION: - Real time USG study reveals:

- A single live intrauterine embryo corresponding to mean gestational age of 10 wks 0 days.
- NT measures 0.99 mm.

Kindly correlate clinically

Declaration of Doctor / Person conducting U.S.G./Image Scanning

I, DR. SANDEEP BANSAL declare that while conducting U.S.G. on MRS. SONALI, I have neither declared nor disclosed the sex of her foetus to anybody in any manner.

DR. SANDEEP BANSAL
MBBS, DMRD
(Consultant Radiology)

SCIENCE OF RADIOLOGICAL DIAGNOSIS IS BASED ON INTERPRETATION OF VARIOUS SHADOW PRODUCED BY BOTH NORMAL & ABNORMAL TISSUES, DISSIMILAR DIVERSE
PRODUCE SIMILAR SHADOWS, HENCE THIS REPORT REPRESENTS VARIOUS POSSIBILITIES & SHOULD BE CLINICALLY CORRELATED ALSO NOT MEANT FOR MEDICO LEGAL

• 3D & Whole Body CT Scan • 4-D Sonography • Colour Doppler • Echo Cardiography & Cardiac
• Digital 300 MA X-Ray • Digital OPG • Mammography • ECG • EEG • HSG • Barium • Path

