TEST REQUISITION FORM (TRF)



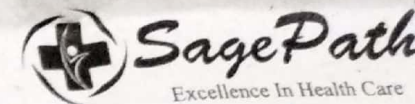

SPL CODE : SPLC07020

msp. Patholab.

Date : 06/07/2024

No.:	Patient Name in Capital	Age/Sex	Test Code & Test Name	Sample Type	Barcode No.	Sample Collection Date & Time	Ref. Customer
1.	Mrs. LALITA BANU	28/F	Dual marker	Serum	24638833		
2.			Height - 5.7 cm.				
3.			Weight - 50 kg.				
4.			DOB - 19/02/1995				
5.			LMP - 26/04/2024				
			MO, NO. 7000105855				

* Note Attached Clinical Report If Required

MATERNAL SERUM SCREEN REQUISITION FORM

✓
Dual Marker (9.0-13.6 wks)

Triple and Quad Marker (14.0-22.6 wks)

Patient Name : LALITA BANEJ Sample collection date : 06/02/2024

Vial ID : 24638833

Date of Birth (Day/Month/Year) : 12/02/1995

L.M.P. (Day/Month/Year) : 26/04/24

Gestational age by ultrasound (Weeks/days) : _____ Date of Ultrasound : 6/7/24

Nuchal thickness (in mm) : _____ CRL (in mm) : _____ BPD : _____

Nasal bone (Present/Absent)

Ultrasound report : First trimester ☐ Second trimester ☐

Sonographer Name : _____

Weight(Kg): 50/10

Diabetic status : Yes ☐ No ☒

Smoking : Yes ☐ No ☒

Gestation : Single ☐ Twins ☒

Race : Asian ☐ African ☐ Caucasian ☐ Others ☐

IVF : Yes ☐ No ☐ If Yes, Own Eggs ☐ Donor Eggs ☐

If Donor Eggs, Egg Donor birth date : ___/___/___

Previous pregnancies :

With Down Syndrome : Yes ☐ No ☒

With Neural tube Anomaly : Yes ☐ No ☒

Any other Chromosome anomaly : Yes ☐ No ☒

Data Filled by :



APU DIAGNOSTICS CENTER

DIGITAL X-RAY AND ADVANCED SONOGRAPHY CENTER
OP F23-24, FIRST FLOOR RAJIV PLAZA, OPPOSITE DISTRICT HOSPITAL
BILASPUR, (C.G.)

name	Mrs. LALITA BANI	Age/Sex	29 Years / Female
ID	06-07-2024-0013	Visit no	1
referred by	Dr. B. DUBEY	Visit date	06/07/2024
P date	26/04/2024, LMP EDD: 31/01/2025	C-EDD	06/02/2025

OB - Early pregnancy Scan Report

Indication(s)

Real time B-mode ultrasonography of gravid uterus done.

Route: Transabdominal

Spontaneous gestation

Internal

External os is closed.

Fetus

Survey

Gestational Sac seen. Sac margins appeared regular

Yolk sac seen

Fetal activity present

Cardiac activity present

Fetal heart rate - 157 bpm

Biometry (Hadlock)

CRL - 25.4 mm (9W 2D)*

Placenta developing anteriorly grade-0.

Impression

Spontaneous gestation corresponding to a gestational age of 9 Weeks 2 Days

Gestational age assigned as per biometry (CRL)

Menstrual age 10 Weeks 1 Day

- Yolk sac with yolk sac seen.

Fetal pole & cardiac activity seen.

Advice: followup scan after 4 weeks.

THANKS FOR REFERENCE.

I, Dr. Apoorv Singh Thakur, hereby declare that while conducting the Sonography of Mrs. Lalita Bani W/o Mr. Akash Gupta, I have not disclosed the sex of the foetus to anyone in any manner.

Measurement including estimated fetal weight are subject to statistical variations.

Dr. APOORV SINGH THAKUR
MBBS., DMRD.,