



త్రివేణి హాస్పిటల్

TRIVENI HOSPITAL



గ్రీన్లాండ్ హాస్పిటల్ గేటు ఎదురుగా, డాక్టర్స్ కాలనీ, నల్లగొండ

Dr. G. TRIVENI

M.B.B.S., M.S. (Obgy.)
Obstetrician & Gynaecologist
Infertility Specialist
Regd. No. 52814

సంప్రదించు వేళలు :
ప్రతిరోజు ఉ. గం. 10-00 నుండి రాత్రి గం. 7-00 వరకు
ఆదివారం ఉ. గం. 10-00 నుండి మ. గం. 2-00 వరకు

Cell: 7569550452, 6302900950

డా|| జి. త్రివేణి

M.B.B.S., M.S., (Obgy.)
ప్రమాది మరియు స్త్రీల వ్యాధి నిపుణులు
Regd. No. 52814

Pt.'s Name MRS Revathi w/o Ashok Vill Nalgonda Age 28 Sex F

GPLAD

Wt : 68 Kg.

Temp : 98

PR : 80/60

BP : 120/80 mmHg

Heart : 72 bpm

Lungs : NAD

DOB: 27-07-1997

clo pain abt

or vag. pain

PR

PR

PR

PR

PR

PR

PR

PR

PR

PR

PR

PR

PR

PR

PR

PR

PR

PR

PR

PR

PR

PR

PR

PR

PR

PR

PR

PR

PR

PR

PR

PR

PR

PR

PR

PR

PR

PR

Date: 03/06/24

Valid Upto: 17/06/24

LMP : 14/04/24

EDD : 21/01/25

S.EDD : 14/11/25

ML : 5 months

Consanguinity Yes/No

Menstrual Periods:

Reg/irregular 3 days

I- P.P

ADV
UPT- Positive
(At home)
(Today)
ANC profile
TFT, HbA1c.

B+G

17/06/24

2 HUGO 4.1-4.2
week 12/13

T. T. 1-2

T. H. 1-2

1 - 7 P. 1-15

2 - 7 F. 1-15

3 - 7 A. 1-15

F



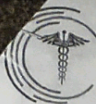

PRIME SCAN CENTRE

DIAGNOSTICS & POLY CLINIC

Beside Kadimi Hospital,
Doctor's Colony,
NALGONDA-508 001 (TS)
primediagnosics.nlg@gmail.com
www.primescancentre.com
Ph: 93465 06085, 9705344683

PT. NAME: MRS. M. REVATHI

REF BY: DR. TRIVENI MS

AGE/SEX: 28 YRS/F

DATE: 8-JUL-24

REAL TIME ULTRASONOGRAPHY OF GRAVID UTERUS

UTERUS: Enlarged in size.

E/o a well defined, regular gestational sac with fetal pole in it.

Fetal cardiac activity seen & regular (157 bpm).

Crown to rump length is 68 mm corresponding to 13 weeks 1 day of gestational age.

NT: 2.2 mm.

Nasal bone visualized

No e/o TR

Placenta seen anteriorly upper segment grade '0'

Cervical length: 3.2 cm.

EDD(CGA): 12-01-2025

Ductus venosus shows normal wave form,
no e/o decrease / absent / reversal of diastolic flow

	PI	RI	S/D
Ductus venosus	0.7	0.4	1.7

IMPRESSION:

SINGLE LIVE INTRAUTERINE GESTATION OF 13 WEEKS 1 DAY

Repeat scan at 20 weeks

***The above Impression is Differential Diagnosis.**

The diagnosis is to be confirmed with other necessary investigations *

FOR EXACT EVALUATION OF SUSPECTED IUGR SERIAL SCANS ARE HELPFUL
IN SPITE OF SINCERE SEARCH, ABNORMALITIES CAN BE MISSED DUE TO TECHNICAL FACTORS.
FOR DETECTING MULTIPLE GESTATIONS, EARLY SCANS FROM 10 WEEKS ARE NECESSARY.
DETERMINATION OF FETAL SEX IS ILLEGAL (SECTION ACT 1994).
IN BOTH WITH HYN. DOPPLER STUDIES ARE HELPFUL IN EVALUATING VIABILITY.
THIRD TRIMESTER SCANS IS NOT FOR FETAL ANOMALIES.
CARDIAC ANOMALIES CAN NOT BE RULED OUT SUGGESTED TFFA SCAN FOR CARDIAC EVALUATION.
I HAVE NOT DISCLOSED THE SEX OF THE FETUS TO ANYBODY IN ANY MANNER.
(This is professional opinion, please correlate with other necessary investigation, clinical examination.)


DR. CH. PRASHANTH REDDY
MBBS, DMRD
REGD NO: 43302
CONSULTANT RADIOLOGIST

**OUR FACILITIES: CT Scan, Ultrasound, Colour Doppler, Digital X-Ray,
Computerized Laboratory**