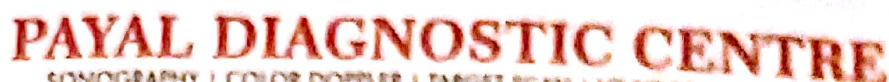






SONOGRAPHY | COLOR DOPPLER | TARGET SCAN | NE-100 SCAN | 100%

सहीम आनंदजी सेवा व संसाधन की Sahiwanandji.org

पना, शांति नं. १३, शांति पालिका, राजा काशीराम स्कूल के पास, बंगला रोड, अलीपुरा, बंगलुरु-५६०००२

ACROSS THE 2010s

DATE: 2022/05/24

FINDINGS:

- Single intrauterine fetus is seen in variable position.
- CRL measures 55.1 mm corresponding to 12 weeks 1 days $\pm$ 01 week
- Cardiac activity is seen activity. FHR - 147 bpm.
- Chorionic activity is seen normally. No old subchorionic hematoma is seen.
- Cervical length is adequate. Internal Os is closed.
- No free fluid noted in pouch of Douglas.

EDD (LMP) = 2001/0025

EDD (USD) = 3001.2025

- **Nasal bone is present.**
- **Nuchal translucency measures 0.9 mm (within normal limits).**
- **Ductus venosus shows normal spectral flow and pattern**
- **No tricuspid regurgitation noted.**
- **Normal echogenic choroid plexus is seen**
- **All four limbs are visualized. Stomach bubble is seen. No evidence of abdominal herniation is seen at umbilical cord insertion level.**
- **Right uterine artery PI = 0.75**
- **Left uterine artery PI = 0.43**
- **Mean uterine arteries PI = 0.59 (<1 percentile = normal limits for gestational age = screen negative for pre-eclampsia)**

Adv. : Biochemical marker correlation and Target scan at 10-22 weeks is recommended

Declaration of the doctor/person conducting Ultrasound/Image scanning

I, Dr. KAJAL AGRAWAL, declare that while conducting ultrasound/ image scanning on Mrs. LAXMI GURJAN I have neither detected nor disclosed the sex of the fetus in any manner.

DR. RAJAL AGRAWAL
M.D. RADIO DIAGNOSIS

Dr. Kujal Agrawal

Reg. No. BH-16472

Abstract

* This report represents only an opinion and not the final diagnosis. * In case of unexpected result kindly contact us
* All reports to be correlated clinically. * This report is not valid for medico-legal purposes

