



Patient Name : Mrs. Aishwarya Valse
UHID : ICDC-10356
Age/Gender : 26 Y/Female

Date : 11-07-2024 19:30:04
Report Release Date:
Ref.Doctor Name :DR KAISHREEN KHAN

OBSTETRICS SONOGRAPHY (NT SCAN)

L.M.P: 16/04/2024

G.A. BY L.M.P: 12 weeks 2 days

E.D.D.BY.L.M.P: 21/01/2025

G.A. BY U.S.G.: 12 weeks 6 days

E.D.D.BY.U.S.G: 17/01/2025

E/o single intrauterine regular gestational sac noted with smooth margins.

E/o fetal pole seen Cardiac activity positive (FHR = 151 bpm).

Liquor is adequate.

NT = 1.0mm.

CRL = 6.57 cm = 12 w 6 d

Nasal bone well visualized.

Ductus venosus flow pattern appear normal

There is no e/o significant tricuspid regurgitation in present scan

Internal Os closed. Cervix length -3.0 cm

Developing placenta is seen right lateral

No e/o a sub chorionic bleed noted in present study.

Both ovaries and adnexa normal

Sonography | 3D/4D/5D | Colour Doppler | 2D Echo | Digital X-Ray | Pathology | ECG

Address : Shop HG 08, 09, Good Will Square Mall, Dhanori, Pune.

Mobile No. : +91 7066448805 / +91 7066448806 | **Email :** imagecare24@gmail.com



IMAGECARE

DIAGNOSTIC CENTER

Dedicated To Diagnosis, Committed To Care

Uterine artery Doppler / PI – Within normal limits

Right UT art PI – 1.19

Left UT art PI – 1.55

Average PI – 1.37

Impression:

- SINGLE LIVE INTRAUTERINE PREGNANCY OF 12 WEEKS 6 DAYS with normal NT scan

Advice: Clinical correlation and follow up

Declaration by the patient: Mrs .Aishwarya Valse declares while undergoing USG I did not want to know the sex of my fetus.

SIGNATURE

DECLARATION OF DOCTOR

I, DR DINANATH B. CHAVAN declare that while conducting ultrasonography/image scanning on the above patient, I have neither detected nor disclosed the sex of her fetus to anybody in any manner.

(NOTE - All fetal anomalies may not be detected at every examination due to fetal positions, technical difficulties, and maternal body habitus)

Dr. Dinanath Chavan
(M.B.B.S M.D)
2011/03/0634

(This is a professional opinion, not the final diagnosis & should be interpreted in the light of clinical background. always suggest a second opinion if clinically indicated)

DR. DINANATH.B.CHAVAN
(M.B.B.S. MD)
2011/03/0634

ography | 3D/4D/5D | Colour Doppler | 2D Echo | Digital X-Ray | Pathology | ECG

Address : Shop HG 08, 09, Good Will Square Mall, Dhanori, Pune.

Mobile No. : +91 7066448805 / +91 7066448806 | **Email :** imagecare24@gmail.com

2/2



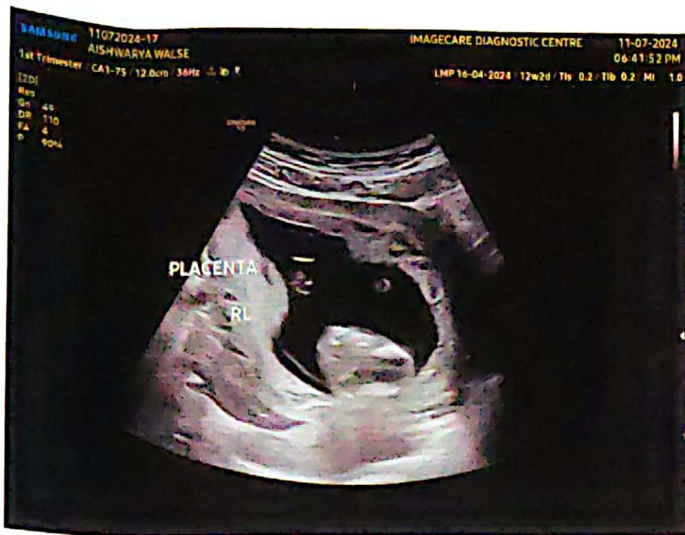

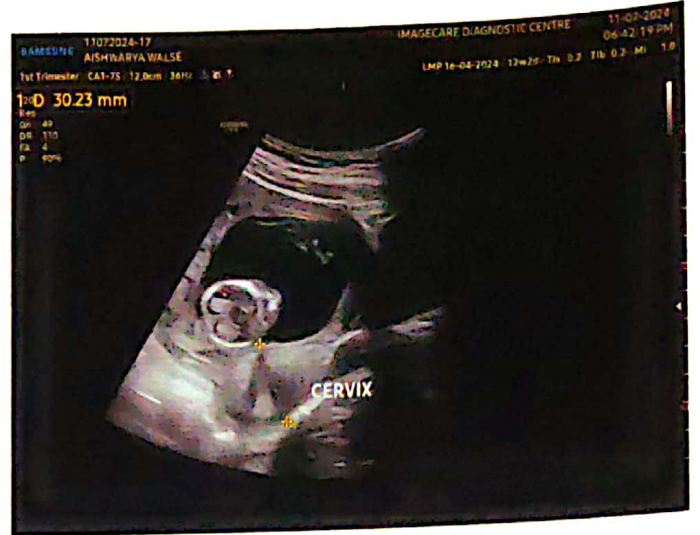

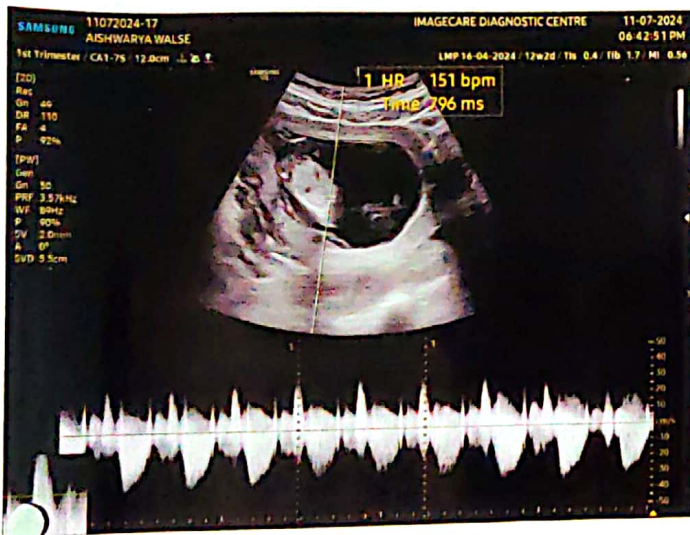

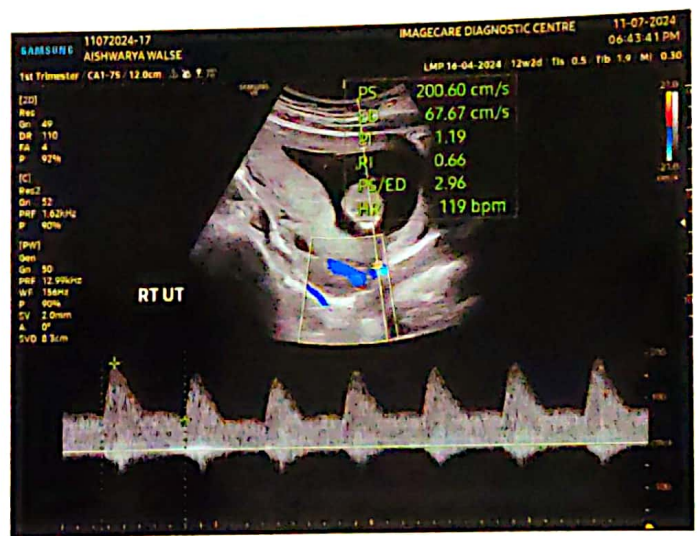

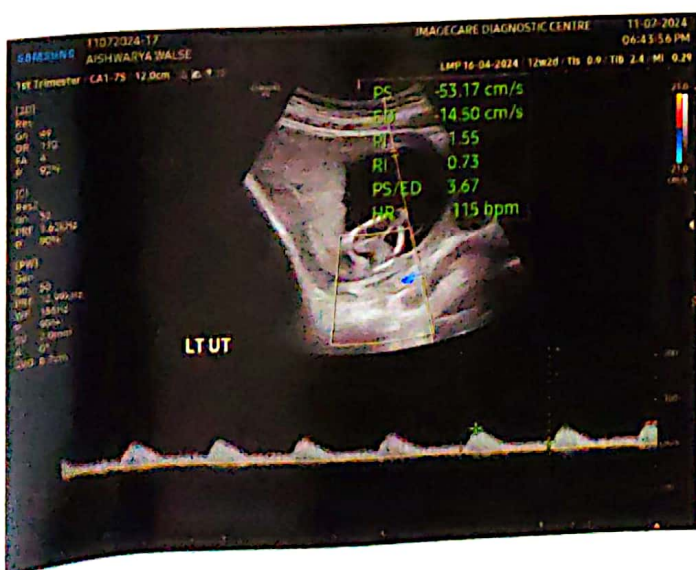

IMAGECARE DIAGNOSTIC CENTRE									
11072024-17 AISHWARYA WALSE 11-07-2024 06:43:56 PM									
11-07-1998(26y0m)									
Indication									
Diag. Physician Ref. Physician Operator									
LMP	16-04-2024	GAI(LMP)	12w2d	EDD(LMP)	21-01-2025	Grovia	Para		
Composite GA	Average	GAI(AUA)	12w6d	EDD(AUA)	17-01-2025	Aborts	Ectopic		
DOC									
Evolution Date									
EPW1	Hadlock	BPD/HC/AC/FL							
EPW2	Hadlock1	AC/FL							
Fetal Biometry									
Label	Value	GA	GP	m1	m2	m3	Method	Av.125	
CEB	Hadlock	6.57 cm	12w6d	(11w6d-14w0d)	83.4%	6.57	Last		

