

श्री शिवाजी शिक्षण प्रसारक मंडळ, वार्षी संचालित
जंगदाळे मामा हॉस्पिटल, बार्सी

8806286565
8806286767

डॉ. शिवाजी चं. साडेकर

एम.बी.बी.एस.एम.एस. (OBGY)

स्त्रीरोग व प्रसुतिशास्त्र तज्ज्ञ

संस्कृत विद्यालय अभियान लंबारोक्तोविक राज्यन
Reg. No. 2014/05/2071

चैल - स. १.०० ते २.००, साय. ६.०० ते ८.००



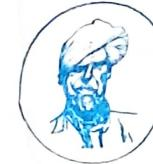

• कन्सल्टेंसी •

मातृत्व इनफर्टिटोली वित्तानिक

नरेंद्र कॉम्प्लेक्स, तलावी कार्यालयासमोर,
अलिपूर रोड, वार्षी.
मो. नं. 9403709944

Pt. Name :- Shamel Kadam Date 17/12/2024

Address :- Shamel Sharad Kadam Weight Age

Rx

clo - PR Bleeding.

9370487700

381F

56-018

A0461184

Adv

Endometrial curetting Sample for
HPR

Yours



NAME	Mrs SHAMAL KADAM	AGE	38 Years
REF. BY	Dr. SHIVAJI SADEKAR SIR	GENDER	FEMALE
DATE	17/07/2024	PATIENT ID	BIC/167/2024-2025/2840

USG ABDOMEN AND PELVIS

LIVER

Size- normal

Shape- normal

Surface-no obvious surface irregularity noted at present.

Parenchyma-homogenous and normal.

Focal lesion-nil

Segmental anatomy-maintained.

Porta hepatis- appear normal.

Vascularity- hepatic veins and portal vein appear normal. No obvious portal vein thrombosis seen at present.
IHBR & CBD- CBD appears normal. No IHBR dilatation seen at present.

Gall bladder appears well distended and normal.no obvious periGB collection seen at present.

Spleen appears normal in size and echo.

Pancreas appears normal in size and echo.

Retroperitoneum, aorta is visualized normal.

KIDNEYS

RK : 10.8 cm x 3.7 cm.

LK : 10.2 cm x 4.2 cm.

Size- normal

Position- normal

Mobility- shows normal movement with respiration

Contour- maintained

Renal capsule- normal.

Parenchymal echo – normal.

Central echo complex- renal sinus appears normal.

Medullary pyramids appear normal.

Adjacent structures- renal pelvis, renal artery and vein, perirenal space appears normal on both sides.

No evidence of renal vein thrombosis noted on either side.

No hydronephrosis seen on either side at present.

Both ureters are not dilated and not seen.

Bilateral ureteric jet appears normal.

Bilateral tiny renal concretion are seen at present scan.

Left kidney shows few non obstructive calculi measuring 6 mm at lower pole.

BLADDER EVALUATION

Bladder Wall

Thickness - normal 3.0 mm

Trabeculations- not seen

Focal masses - no obvious focal lesion seen at present.

Diverticula- no obvious diverticulum seen at present.

Bladder Base

ureteric orifices & intramural ureter- normal.

ureterocele- not present/not seen

bladder neck- normal, no obvious stricture or focal dilatation seen

base elevation- absent

Bladder Volume

prevoid- 185 cc

post void - 11 cc (Insignificant).



AI QUAD CAMERA

Barshi Imaging Centre No. 1, 2 & 3, Patil Plaza, City Sr. No. 379/1/1/B, Shivaji College Road, Barshi

Mobile No. : 8390 985 985 / 9922 432 197 • Email : barshiimagingcentre@2024.007 / 19 15:10

• कृपया परत येताना पूर्वीचे रिपोर्ट्स घेऊ येणे. • PLEASE BRING ALL REPORTS EVERY TIME



AnyScanner

UTERUS
Uterus is anteverted and **BULKY** measures 9.8 cm X 4.2 cm X 4.0 cm.
No obvious focal/diffuse myometrial pathology seen at present.

Endometrial cavity is central and thickened measures ET- 15.7 mm. It is heterogenous and shows few cystic areas within. No e/o vascularity at present scan.
No obvious focal lesion or intrauterine gestational sac seen within it.

CERVIX-
Cervix appears normal. No obvious focal lesion seen within cervical canal.

OVARIES-
Both ovaries appear normal. Both ovaries show multiple small follicles.
Left Ovary shows Follicular cyst measuring 26 mm.

ADNEXA
Both adnexa appear clear. No adnexa mass or pathology seen.
No obvious free fluid/collection seen in POD at present.

GI TRACT
O-G junction appears normal.
Stomach- appears distended and filled gas and food particles.
Duodenum- second part of duodenum appears fluid filled and gas distended.
Jejunum- appear normal.
Ileal loops- appear fluid filled and show normal peristalsis.
Terminal ileal loops appear normal. No obvious wall thickening noted at present.

COLON
ICJ, caecum, Ascending colon, transverse colon and Distal descending colon show gaseous distention.
No ascites/free fluid noted within peritoneal cavity.
Bilateral inguinal hernial sited appear normal.
No obvious herniation of bowel loops or omentum seen on either side even on coughing.
SMA, SMV relation appears normal.
Appendix appears normal measures 3.5 mm.

IMPRESSION:-

- **NON-OBSTRUCTIVE LEFT RENAL CALCULUS.**
- **BULKY UTERUS.**
- **ENDOMETRIAL HYPERPLASIA.**
- **LIVER, SPLEEN AND PANCREAS APPEAR NORMAL AT PRESENT SCAN.**

Please correlate Clinicopathologically.


Dr. Ratnamala R. Jadhav-Burgute
MBBS, DMRE (2005/07/3044)

(Thanks for referring patient)

  AI QUAD CAMERA
Shot by Saurabh 


Dr. Ratnamala R. Jadhav
MBBS, DMRE
Reg. No. - 2005/7/3044

2024/07/19 15:10