

ORIVISION NURSING HOME

Dr. Suvarna R. Joshi
MD, DNB
Obstetrician & Gynaecologist
Hospital Reg No. 879



22, Panchalata Society, Near Mahalaxmi Mandir, Manish Nagar, Nagpur
(0712) 2789431, 7378736668

Investigations

Name of Patient : Kusum Shrinidhi

Date : 16/7/24

Age : 56/f years

DOB :

Blood Group

Haemoglobin

CBC

Coagulation Profile

Urine : routine / microscopy / culture and sensitivity

K/d/p MB

Blood Sugar : Fasting and Post meal

GTT

OGCT (G-75)

HbA1C

D&C done on

16/7/24

Sr fasting Insulin

Hb electrophoresis, HPLC

HIV I&II

HBsAg

VDRL

Endo. Sent for HPE

KFT : blood urea and serum creatinine

LFT all six components and serum uric acid

Dual marker

Quadruple marker

Sr T3 T4 TSH

Sr Prolactin

Sr FSH / LH / Sr Testosterone / DHEA

TBIgG / Mx / ESR

TORCH

LBC with HPV DNA

Sr Vit B12

Sr Vit D

Dr. Bhaisare

DR. BHAI SARE'S WOMEN CARE CLINIC

Plot No:1, Gagandeep Society, Omkar Nagar Main Road, Nagpur - 490 027
Mobile No: 9821892364

Patient name	Mrs. KUSUM SRINIL	Age/Sex	56 Years / F
Patient ID	412	Visit No	1
Referred by	Dr. Mrs. Rashmi Waghmare Bhaisare	Visit Date	11/07/2024

Pelvis Report

Real time B-mode Ultrasonography of Pelvis done

Pelvis

Transabdominal and Transvaginal sonography of the pelvis done
Uterus appeared retroverted

Uterus measured 6.7 X 4.8 X 3.9 cms.

There is a fibroid of size 4.6x4.4cm seen in the fundal region

Endometrial thickness measured 1.7 mm

Right ovary to the extent seen appeared normal.

Left Ovary not imaged

Right adnexa to the extent seen appeared normal

Left adnexa to the extent seen appeared normal

No free fluid seen in the POD

Impression

There is a fibroid of size 4.6x4.4cm seen in the fundal region

Adv follow up scan

Normal appearing Right Ovary, Both Adnexae, Pouch of Douglas



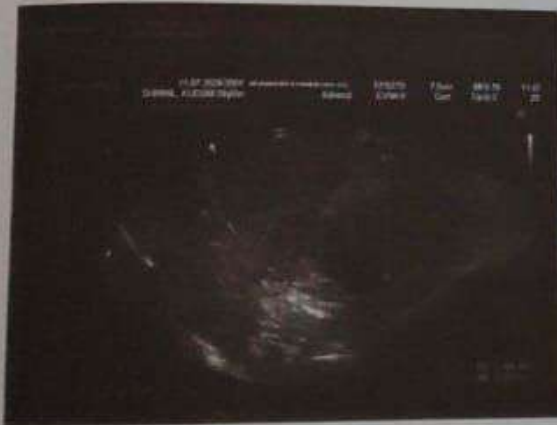

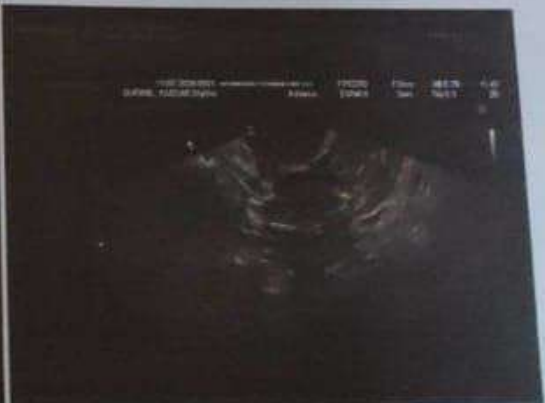

Dr. Rashmi Sunil Bhaisare
MBBS DGO
Regd. No. 2000/07/2593