

Dr. KIRAN SONI 2/40

Dr. RASHMI SHARMA 26/07/24

Order no. 6384 2547 8305

Date of Birth. 09/11/1989

wt. 65 kg

hgt. 5'2

mo. no. 969/687087

Dr. no. no. 9981144332

Test. Doublet markers

24 63 4 4 26

Shruti Sharma

MD (Obs. & Gynae), DMRD, MRCOG, FRCOG
Consultant Obstetrician & Gynaecologist
Reg. No. CGMC/1916
Email: mailtorush@yahoo.co.in

Dr. Richa Agrawal

MBBS, MS (Obs. & Gynae.) FMAS
Associate Consultant Obstetrician & Gynaecologist
Reg. No. CGMC/7249/2017
Mob.: 9755594003
Email: ric15.ra15@gmail.com



Apollo
HOSPITALS

Patient Name: _____

Kiran Son

Age: _____

M / F, Date: 23/7/24

Reg 13m

h/o - 26/4/24

Lap myomectomy July '23

Im

LSC

Obstetrics ^{NT}_{nn}

ANC 1

1st Eoblopham

Abulll
mauter test

Anomaly
scr

7/9/24

1. Tab Myonorm 125/d

2. ~~Speedat~~ over
Cecropin dly x 1m

3. Bronx Toner
dly x 1r

4. Ecospin 15⁰
1 db at bed time

5. Magnadil
orally

6. Condigandst
cut over

7. Lohet 100
po

Please bring this prescription in next visit

Apollo Hospitals Bilaspur

Seepat Road Bilaspur - 495006 (Chhattisgarh) ☎: 07752-433433, 433233, 248300-06 ☐ 97555-93801/50834/56536
Ambulance Call: 1066 (BSNL & Reliance) For Emergency Call at: ☎ 07752-248306 ☐ 9755198280, Apollo City Center: ☎ 07752-416300 ☐ 9630073300
✉: apollohospitalsbilaspur.com 🌐: www.apollohospitals.com/bilaspur
Off: No. 19 Bishop Gardens, Raja Annamalai Puram, Chennai - 600028 CIN: L85110TN1979PLC008035

BILASPUR SCAN & RESEARCH (P) LTD.

Madhya Nagari Chowk, Juni Line Road, BILASPUR, (C.G.)

Ph. : (07752) 414320, 423832 (C) Mobile : 98930-14252



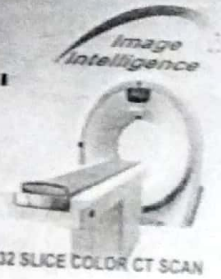

NAME : MRS KIRAN SONI W/O SANTOSH KUMAR, 36 Yrs., Female
REF. BY : Dr. RASHMI SHARMA MD, MRCOG

DATE : 23 Jul 2024

LMP: 26.04.2024

EDD: 31.01.2025

PGA: 12.4 WKS

OBSTETRIC SONOGRAPHY OBSERVATIONS

Scan on second generation 4D whole body colour Doppler Scanner Voluson E6 Radiance

- * Single viable gestation in *transverse head on Lt. side* position.
- * Placenta : Long. View: Anterior Fundal. Transverse View: Anterior. In relation to Internal OS: *Away*.
- * Gradation for Placental Maturity Grade: 0 (Grannum et al).
- * AFI Amniotic Fluid largest pocket 3.1 cm : (N 2- 8 cm)
- * Fetal cardiac activity seen. Wave form taken by Doppler. Heart Rate: 171 BPM.
- * Fetal Movements seen.
- * *Nuchal translucency is 2.30 mm N, Nasal bone is 3.43 mm seen.*
- * Biophysical Profile Scoring: 10 (N 8 -10, Equivocal - 6, Abnormal 0 - 4)
- * *Estimated fetal age according to fetal biometry:*
BPD 196 mm CGW 13.1 wks. (Hadlock). HC 74.70 mm CGW 13.1 wks (Hadlock)
AC 58.26 mm CGW 12.5 wks (Hadlock). FL 9.18 mm CGW 12.5 wks .BPD $\pm$ 2-3wks.
CI(BPD/OFD) 71%(70-86%) Normal , FL/BPD 47% N , FL/HC 0.12 Normal,
FL/AC 16%(20-24%) Normal , HC/AC 1.26 Normal.
Average age is 12.6 wks. USED by AUA: 29.01.2025.
- * Estimated fetal wt is 63 gms and Mean wt is 77 gms at 13 wks By Sheppard formula. $\pm$ 10% of birth wt. (Hansmann).
- * No Evidence of IUGR seen . *With fetal maturity 12 + wks.*
- * No evidence of gross fetal malformation seen.

INFERENCE: SINGLE LIVE INTRAUTERINE FETUS WITH AVERAGE MATURITY OF 12.6 WKS.

Thanks for reference

DECLARATION: I declare that neither detected nor disclosed the sex of the foetus of pregnant women to anybody as laid down in rule 10(1A).

DR. Navneet Singh

MBBS, DMRD, FICU

CGMC : 889/2007

(Disparity in final diagnosis can occur due to technical pitfalls ie false positive & false negative results. Hence please correlate all USG observations with clinical and other investigations. fetal malformations can be masked in large fetus, oligohydramnios and due to positioning. No legal liability is accepted. Not for medico legal purpose. Subject to Bilaspur jurisdiction only)

1.5 T MRI, 4 D COLOR DOPPLER SONOGRAPHY, 32 SLICE COLOUR CT SCAN, DIGITAL X-RAY, AMBULANCE FACILITY

8) Angelen DM-

9) Jy. lathes is dleds

10) Jy. lathes is dleds
Jy. lathes is dleds