

ANAND HEALTH CENTRE

KAGHZI MO
BIHAR

L. JAIL RO.
BIHAR

ENDOSCOPY

Patient Name : KISHORI PD
Referred By : DR DINANATH VERMA

Age/Gender : 80/Male
Unit No :

Date : 23/07/2024



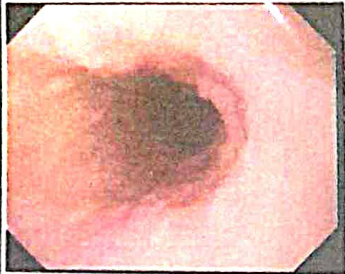

MEDICATIONS : Topical xylocaine Viscous (2%).

PROCEDURE : Esophago-Gastro-Duodenoscopy.

INSTRUMENT : Olympus Video-Endoscopy.

Esophagus : Normal.

CARDIA : GE Jn. is at 38 cm.

STOMACH :

FUNDUS : Normal.

BODY : Normal.

ANTRUM : Normal.

PYLORUS : Normal.

DUODENUM :

There is growth with irregular surface with superficial ulceration present in the 1st & 2nd part . Multiple biopsy taken.

IMPRESSION : DUODENAL ULCER with DUODENAL CA ?.
ADV - CECT OF WHOLE ABDOMEN.



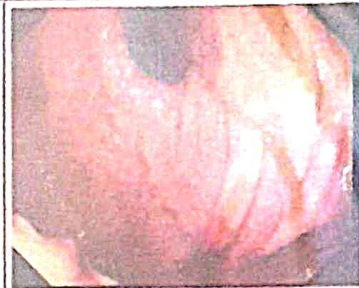

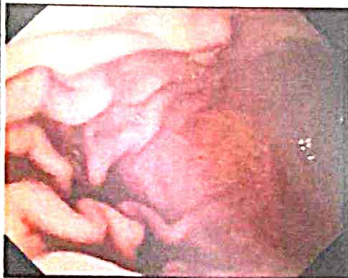

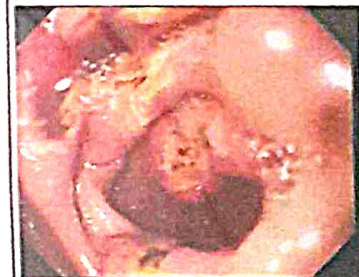

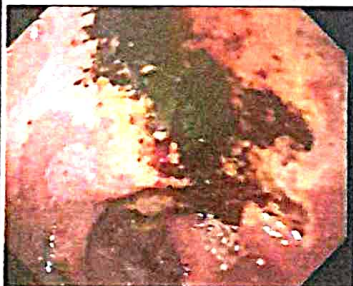

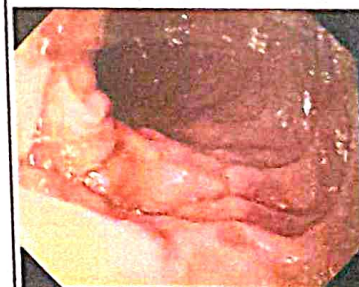

A. Anand
DR. ABHISHEK ANAND
MD, MEDICINE
GASTROENTEROLOGIST