

2/8/2024



TEST REQUISITION FORM (TRF)



Patient Details (PLEASE FILL IN CAPITAL LETTERS ONLY):

Name: Neha PawarAge: 24 Yrs: _____ Months: _____ Days: _____Sex: Male ☐ Female ☒ Date of Birth: ☐ ☐ ☐ ☐ ☐ ☐ ☐ ☐

Client Details:

SPP Code: SP10008Customer Name: Diagnos

Customer Contact No: _____

Ref Doctor Name: _____

Ref Doctor Contact No: _____

DUAL

A1054052

Frozen (-20°C) ☐ Refrigerator ($2-8^{\circ}\text{C}$) ☐ Ambient ($18-22^{\circ}\text{C}$) ☐Frozen (-20°C) ☐ Refrigerator ($2-8^{\circ}\text{C}$) ☐ Ambient ($18-22^{\circ}\text{C}$) ☐

Test Name / Test Code

Sample Type

SPL Barcode No

Double marker
 Weight - 32 kg
 Height - 5.4 ft
 DOB - 01/02/2000

Serum

A1054052

Clinical History:

No. of Samples Received:

Received by:

Note: Attach this requisition form to: Material Screening form for Dual, Triple & Quad markers; HIV consent form; Karyotyping History form; HCG form; HLA Typing form along with TRF.



NEHA PAWAR



F/U - 1 2 3 C

Hospital Reg. No. NH/1457/MAR-2016

Ward No. 2, NH No. 12,
Above Central Bank of India,
Mandideep, Dist. Raisen - 462046
Tel : 9111000262

Name Age Sex

P. : 100 / 60 MMHG

Patient Reg. No.

Date

ULSE : 100 / MIN.

Seen Dr. Name: DR
SHAIFALI PANDEY

MP : 95.5 / °F

Amenorrhea Month 2 days, UPT. +ve.

OH - Pains

O₂ : 99 %

40 vomiting

U/L - 2 months

Wt 31 Kg

PA - soft

LMP - 4/1/24.

इस सेक्टर

किडनीज केयर मेडिसिन

हृदी रोग एवं प्रसूति विशेषज्ञ

हृदय चिकित्सा विशेषज्ञ

हृदी रोग विशेषज्ञ

हृदय एवं शिथिल रोग विशेषज्ञ

हृदय रोग विशेषज्ञ

हृदय, कान एवं गला रोग विशेषज्ञ

त रोग विशेषज्ञ

हृदय चिकित्सा विशेषज्ञ

हृदय रोग विशेषज्ञ

हृदय रोग विशेषज्ञ

हृदय रोग विशेषज्ञ

हृदय रोग विशेषज्ञ

हृदय रोग विशेषज्ञ

हृदय रोग विशेषज्ञ

हृदय रोग विशेषज्ञ

हृदय रोग विशेषज्ञ

हृदय रोग विशेषज्ञ

हृदय रोग विशेषज्ञ

हृदय रोग विशेषज्ञ

हृदय रोग विशेषज्ञ

हृदय रोग विशेषज्ञ

हृदय रोग विशेषज्ञ

हृदय रोग विशेषज्ञ

हृदय रोग विशेषज्ञ

हृदय रोग विशेषज्ञ

हृदय रोग विशेषज्ञ

हृदय रोग विशेषज्ञ

हृदय रोग विशेषज्ञ

हृदय रोग विशेषज्ञ

हृदय रोग विशेषज्ञ

हृदय रोग विशेषज्ञ

Grks :

NOTE:- OPD PRESCRIPTION VALIDITY - NEXT 07 DAYS ONLY



भारत सरकार
Government of India



Issue Date: 11/08/2012



नेहा पवार
Neha Pawar
जन्म तिथि/DOB: 01/02/2000
महिला/ FEMALE

2852 5851 6679

VID : 9126 2734 8334 9009

मेरा आधार, मेरी पहचान

DR. PINKI KUMARI

MBBS, MD (Radiodiagnosis)

Ex. Associate Professor GMC & Haryana Hospital
Ex. Senior Resident VHMC & Sahlgrenska Hospital, New Delhi
Ex. Consultant Radiologist Akash Health Care, New Delhi
Ex. Visiting Consultant Kailash Hospital, New Delhi
Reg. No. 87-18867



Reg. No. : CU/3692/JUL-2021

PATIENT: MRS. NEHA	AGE: 24 Y/F
REF DOCTOR: DR. SHAFALI PANDEY	DATE: 01/08/2024

ULTRASOUND NT / NB SCAN

Last Menstrual Period 01/05/2024
Gestational Age by LMP 13 Weeks 1 Days
Scan show gravid uterus containing single gestational sac with single live fetus, showing normal fetal movements.
Fetal cardiac activity is seen with FHR 167 BPM.
Fetal choroid plexus, thalami, cranium ossification, stomach bubble, spine, 3 vessel cord, cord insertion, kidneys, UB and limbs appear normal.
Placenta is forming posteriorly.

There is evidence of perigestational hypoechoic collection measuring 5.5 x 4.1 x 1.0 cm (volume is 12.4 cc).

Parameters				
Nasal bone	2.4	mm		
Nuchal Thickness	0.8	mm		
	Measurement		Gestational Age	
		Units	Weeks	Days
Crown Rump Length	62.4	mm	12	4

On Doppler ultrasound the flow in the ductus venosus has a characteristic triphasic waveform with flow in the forward direction.
No evidence of tricuspid regurgitation.

Both the adnexa are clear.
Cervix measures 3.7 cm in length. Internal os is closed.
EDD by CGA: 09/02/2025

Right uterine artery PI 1.67, RI 0.72, S/D 3.56
Left uterine artery PI 2.65, RI 0.85, S/D 6.75
Mean PI- 2.16 (88 centile)

IMPRESSION: SINGLE LIVE INTRAUTERINE FETUS OF 12 WEEKS 4 DAYS WITH SUBCHORIONIC HEMATOMA.

Not all congenital anomalies are possible to rule out due to various fetal presentation, movements etc. Detailed genetic screening biochemical studies, fetal echocardiography and 4D sonography are indicated in case of high clinical suspicion.

I, **Dr. ARUNIMA SURESH** (name of person conducting the ultrasonography/image scanning) declare that while conducting ultrasonography/ image scanning on **Mrs. NEHA** I have neither detected nor disclosed the sex of her fetus to anybody in any manner.

DR. ARUNIMA SURESH**MD DNB RADIODIAGNOSIS**



भारतीय विशिष्ट पहचान प्राधिकरण

Unique Identification Authority of India



पता:

C/O: समप्त पवार, जे एम - 14, वार्ड न 19, हाउसिंग बोर्ड
बस्ती, सतलापुर, नादोर, रायसेन,
मध्य प्रदेश - 462046

Address:

C/O: Sampat Pawar, j m - 14, ward no 19,
housing board colony, satlapur, Nador,
Raisen,
Madhya Pradesh - 462046

Download Date: 06/07/2022



2852 5851 6679

VID : 9126 2734 8334 9009



1947



help@uidai.gov.in



www.uidai.gov.in

DR. PINKI KUMARI

MBBS, MD (Radiodiagnosis)

Ex. Assistant Professor GMC & Haryana Hospital

Ex. Senior Resident VMMC & Sethi Hospital, New Delhi

Ex. Consultant Radiologist Aakash Health Care, New Delhi

Ex. Visiting Consultant Kailash Hospital, New Delhi

Reg. No. MP-18867



Reg. No. : CL/3692/JUL-2021

PATIENT: MRS. NEHA	AGE: 24 Y/F
REF DOCTOR: DR. SHAFALI PANDEY	DATE: 01/08/2024

ULTRASOUND NT / NB SCAN

Last Menstrual Period 01/05/2024

Gestational Age by LMP 13 Weeks 1 Days

Scan show gravid uterus containing single gestational sac with single live fetus, showing normal fetal movements.

Fetal cardiac activity is seen with FHR 167 BPM.

Fetal choroid plexus, thalami, cranium ossification, stomach bubble, spine, 3 vessel cord, cord insertion, kidneys, UB and limbs appear normal.

Placenta is forming posteriorly.

There is evidence of perigestational hypoechoic collection measuring 5.5 x 4.1 x 1.0 cm (volume is 12.4 cc).

Parameters				
Nasal bone	2.4	mm		
Nuchal Thickness	0.8	mm		
	Measurement		Gestational Age	
		Units	Weeks	Days
Crown Rump Length	62.4	mm	12	4

On Doppler ultrasound the flow in the ductus venosus has a characteristic triphasic waveform with flow in the forward direction.

No evidence of tricuspid regurgitation.

Both the adnexa are clear.

Cervix measures 3.7 cm in length. Internal os is closed.

EDD by CGA: 09/02/2025

Right uterine artery PI 1.67, RI 0.72, S/D 3.56

Left uterine artery PI 2.65, RI 0.85, S/D 6.75

Mean PI- 2.16 (88 centile)

IMPRESSION: SINGLE LIVE INTRAUTERINE FETUS OF 12 WEEKS 4 DAYS WITH SUBCHORIONIC HEMATOMA.

Not all congenital anomalies are possible to rule out due to various fetal presentation, movements etc. Detailed genetic screening biochemical studies, fetal echocardiography and 4D sonography are indicated in case of high clinical suspicion.

I, Dr. ARUNIMA SURESH (name of person conducting the ultrasonography/image scanning) declare that while conducting ultrasonography/ image scanning on Mrs. NEHA, I have neither detected nor disclosed the sex of her fetus to anybody in any manner.**DR. ARUNIMA SURESH****MD DNB RADIODIAGNOSIS**

G. Floor, Plot No. 131, B-Sector, Vidhya Nagar, Hoshangabad Road, Bhopal (M.P.) 462026

255-3520691, 3520692 ☎ 9343632053, 9343637133 ✉ bkmaxdiagnostics@gmail.com 🌐 www.bkmaxdiagnostics.co.in





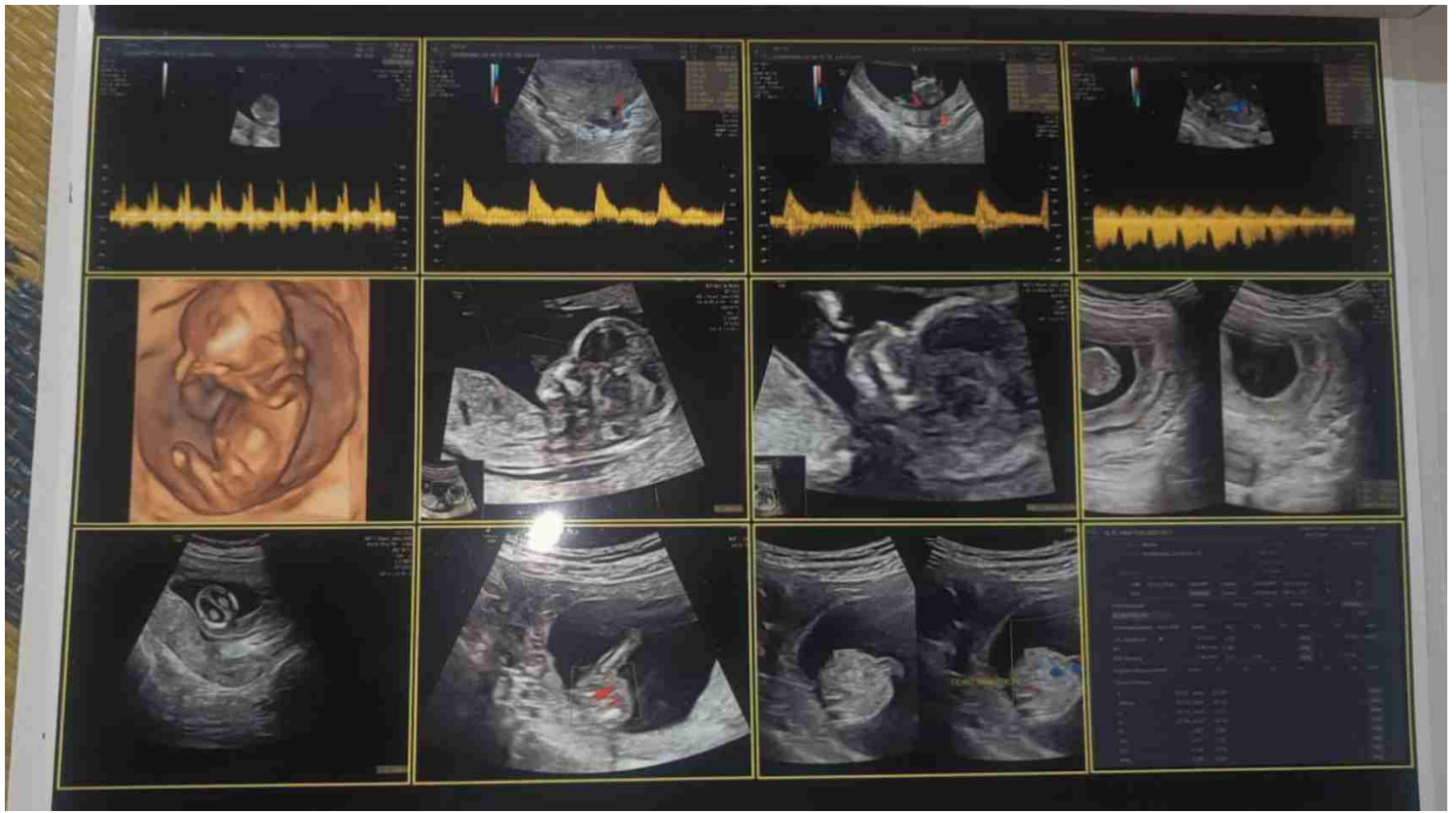

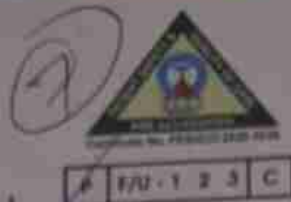

Hospital Reg. No. NH/1457/MAR-2016

Ward No. 2, NH No. 12,
Above Central Bank of India,
Mandideep, Dist. Raipur - 462046
Tel : 9111000282

Name NEHA SHARMA

Age 34 Sex Female

Patient Reg. No. 2024-07-29-17-36-39

Date 2024-07-29

P. 100/70 MMHG

Seen Dr. Name DR. SHAFALI PANDEY

E. 94 / MIN.

Amenorrhea 2 months & 8 days

Wt. - 60kg

BP - 100/70

No. cough

Wt. - 3 months

100/70

LMP - 1/5/24

30kg

Admit :-

- Cont. same L.

- Monthly check-up

1/6/24

1/6/24

1/6/24

1/6/24

1/6/24

1/6/24

1/6/24

1/6/24

1/6/24

1/6/24

1/6/24

1/6/24

1/6/24

1/6/24

1/6/24

1/6/24

1/6/24

1/6/24

1/6/24

1/6/24

1/6/24

1/6/24

1/6/24

Remarks :

Note : OPD PRESCRIPTION VALIDITY - NEXT 07 DAYS ONLY.