

DR. RASHMI SHARMA

MBBS (Lucknow) MD (O&G) DMRD
MRCOG (LONDON), FRCOG (LONDON)
Senior Consultant & Obstetrician & Gynaecologist,
Laparoscopic Surgeon & Cosmetic Gynaecologist, Reg. No. 1916



DR. RICHA AGRAWAL

MBBS, MS (O&G) GOLD MEDALIST
FMAS, Associate Consultant
Obstetrics & Gynaecology
Reg. No. : 7249/2017

Chetno. Newcogen.

07/8/20

- ① coenu plus
② coecond plus | readily
③ 20 Dolo 650 1+6 SOS
④ Uren N3 51 core weekly-
⑤ Ecephen 15 1+6 readily
⑥ Mympo powder ut as
⑦ 1 FTOS 1mm
- 21/9/24.
USG
abdomen
Anatomy
seen

Dr. Rashmi Sharma

Apollo Main Hospital : Mon. to Sat. Time : 10:00 AM to 5:00 PM
Bliss Clinic : A-23, Phase-II, Rajkishore Nagar
Mon. to Sat. - 7.00 to 8.00 AM, Tue., Thu., Fri., Sat. - 5:00 to 6:00 PM

Dr. Richa Agrawal

Apollo City Centre C.M.D. Chowk
Tue., Thu., Sat. - 7.00 P.M. to 8.00 PM
Mon., Wed. & Friday : 5.30 PM to 6.30 PM



BLISS MULTI SPECIALITY CENTRE

A-23, Phase-2, Rajkishore Nagar, Bilaspur (C.G.)

Indication (S)

Patient name	Mrs. CHETNA DEWANGAN	Age/Sex	34 Years / Female
Patient ID	B895	Visit no	1
Referred by	Dr. RASHMI SHARMA	Visit date	07/08/2024
LMP date	04/05/2024, LMP EDD: 08/02/2025[13W 4D]		

OB - First Trimester Scan Report

Indication(s)

10 - NT SCAN

Real time B-mode ultrasonography of gravid uterus done.

Route: Transabdominal

Single intrauterine gestation

Maternal

Internal os is closed

Right Uterine	1.5	—●— (47%)
Left Uterine	1.9	—●— (72%)
Mean PI	1.7	—●— (60%)

Fetus

Survey

Placenta - Posterior

Liquor - Normal

Umbilical cord - Two arteries and one vein

Fetal activity present

Cardiac activity present

Biometry(Hadlock, Unit: mm)

CRL	75, 13W 4D	—●— (50%)
-----	------------	-----------

Aneuploidy Markers (mm)

Nasal Bone	Nasal bone seen
NT	1 ● — (<1%) Normal
Ductus Venosus	Normal flow
Tricuspid Regurgitation	Absent

DECLARATION

I Dr. _____ declare that while conducting USG Scan, I have neither detected nor disclosed the sex of her fetus to anybody in any manner.

Signature

All Congenital anomalies cannot be ruled out by USG, Some foetal congenital malformations can be masked due to position of fetus and oligohydromnious. Not for medico legal purpose. Subject to Bilaspur Jurisdiction only



BLISS MULTI SPECIALITY CENTRE

A-23, Phase-2, Rajkishore Nagar, Bilaspur (C.G.)

Indication (S)

Mrs. CHETNA DEWANGAN / B895 / 07/08/2024 / Visit No 1

Fetal Anatomy

Skull / Brain appears normal

Intracranial structures appears normal

Choroid plexuses seen.

Spine seen.

Pre maxillary triangle and orbits seen.

Abdominal wall and stomach bubble seen.

Bladder seen.

Upper limbs and lower limbs seen.

Impression

Single live Intrauterine gestation corresponding to a gestational age of
13 Weeks 4 Days

Gestational age assigned as per LMP

Placenta - Posterior

Liquor - Normal

Normal mean uterine artery PI.

Suggested:

1. Combined first trimester screening
2. Detailed target scan at 20-22 weeks.


DR. RASHMI SHARMA
MBBS, MD (O&G), DMRD, MRCOG, FRCOG

DR. RASHMI SHARMA
MD, DMRD, MRCOG, FRCOG
Sr. Consultant O&G
Reg. No. - 1916

DECLARATION

I Dr. _____ declare that while conducting USG Scan, I have neither detected nor disclosed the sex of her fetus to anybody in any manner.

Signature

All Congenital anomalies cannot be ruled out by USG, Some foetal congenital malformations can be masked due to position of fetus and oligohydromnious. Not for medico legal purpose. Subject to Bilaspur Jurisdiction only

BLISS MULTI SPECIALITY CENTRE

Patient name	Mrs. CHETNA DEWANGAN	Age/Sex	34 Years / Female
Patient ID	B895	Visit no	1
Referred by	Dr. RASHMI SHARMA	Visit date	07/08/2024





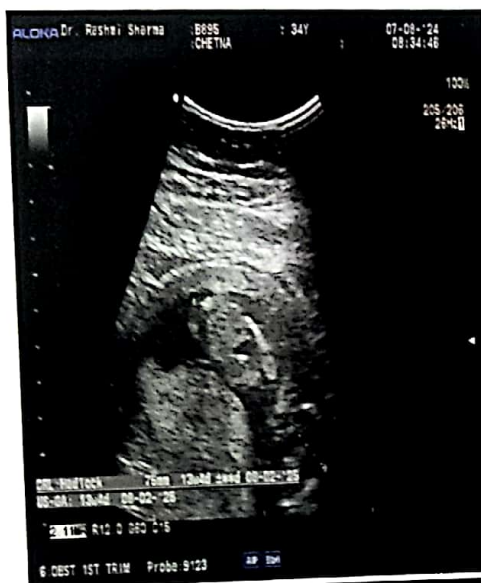

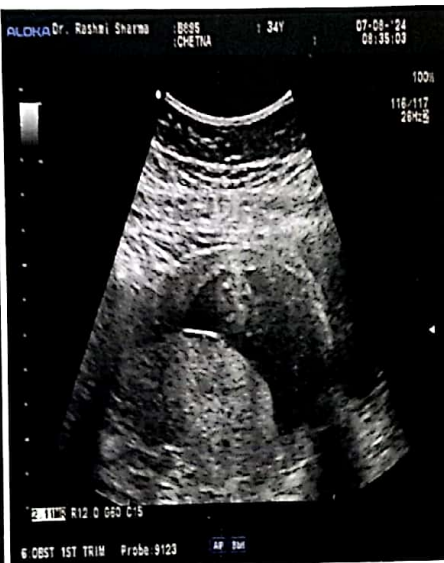

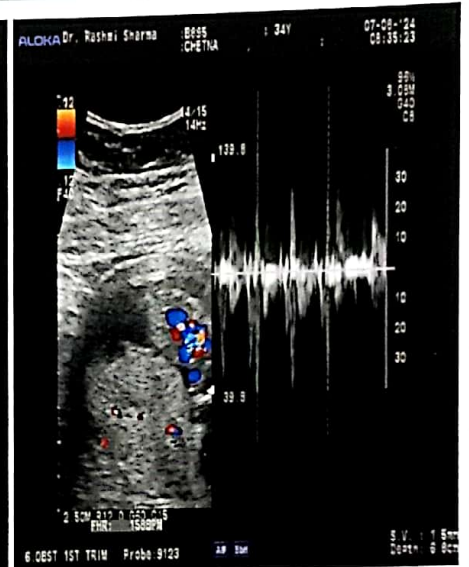

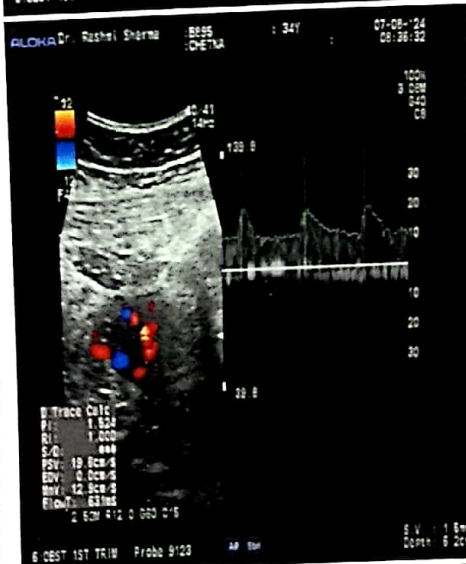

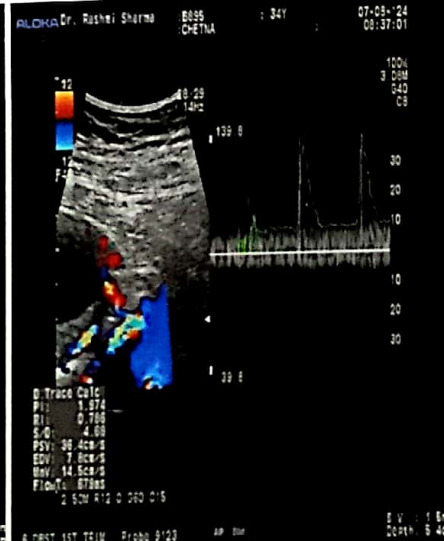

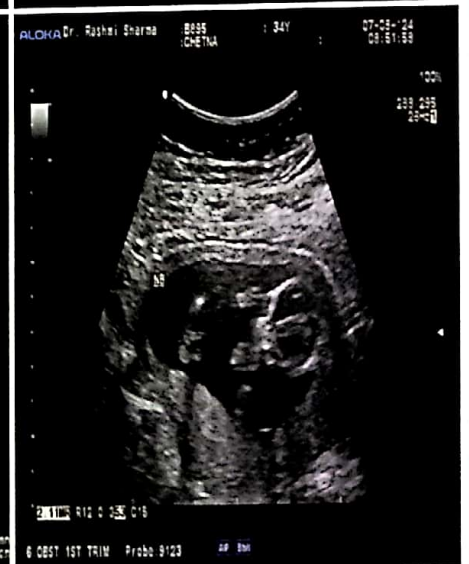

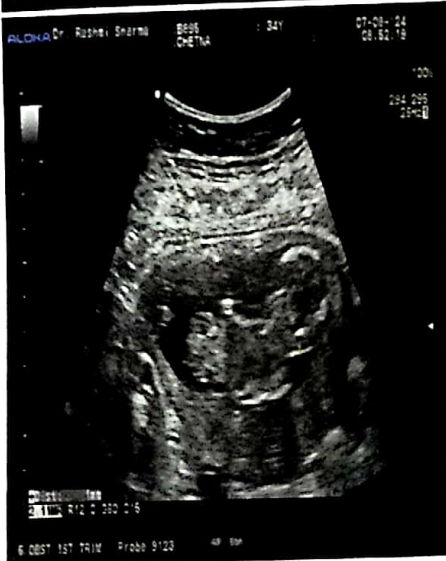

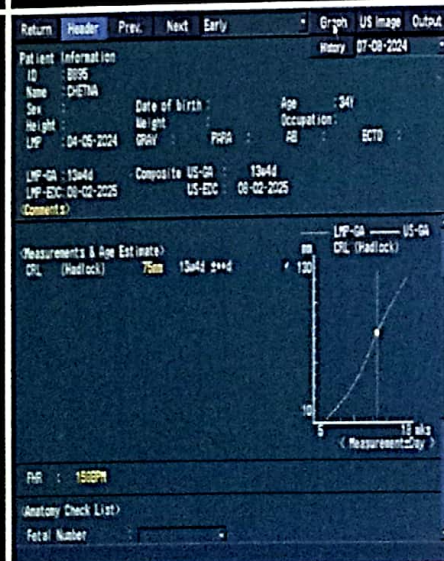

भारत सरकार
Government of India



Issue Date : 29/10/2014



चेतना

CHETNA

जन्म तिथि / DOB : 22/08/1989

महिला / Female



9095 4159 3880



9095 4159 3880

मेरा आधार, मेरी पहचान



Scanned with OKEN Scanner