

25/8/24

① Mrs. Rinkee Mahobia

Age - 32 y/f

Double Marker

DOB - 16/5/1993

LMP - 4/5/2024

Height - 5'5"

Weight - 60 kg

24241908



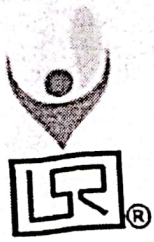

**Life
Care**

SCAN & RESEARCH CENTRE

DIAGNOSTIC CENTER

■ Om Parisar, Arya Nagar, Durg (C.G.) 491 001
Ph : 0788-2355701, 2355702, Mo : 8349999518
E-mail : lsr@lifecarescan.com | website : www.lifecarescan.com
■ Shivrath Complex, Beside Chouhan Estate, Bhilai (C.G.) 490 023
Ph : 0788-4910002, 4910003, Mo : 9109176001
E-mail : isdbhilai@gmail.com | website : www.lifecarescan.com
Free Blood Sample Collection From Home, 24x7 Service

TEST REPORT

Reg. No : 250824/227
NAME: MRS. RINKEE MAHOBIA

AGE: 31 YEARS

Date: 25.08.2024
SEX: F

REF. BY.: DR. MANASI GULATI - DGO

TYPED BY - RV

ULTRASONOGRAPHY OF GRAVID UTERUS (NT SCAN)

- ❖ Single live intrauterine fetus with changing lie & unstable presentation is seen at the time of examination.
- ❖ CRL measures 4.72 cm corresponds to 11 weeks 04 day.
- ❖ Foetal cardiac activity is noted. Foetal heart rate 151 b/min.
- ❖ Nuchal translucency- 0.8 mm.
- ❖ Nasal bone (1.0 mm), Tricuspid flow: within normal limits.
- ❖ Ductus venosus flow is normal.
- ❖ Placenta: Anterior high type, Grade-0 maturity.
- ❖ OS closed.
- ❖ Both ovaries appear normal in size and echotexture.
- ❖ Cervical length 3.0 cm.
- ❖ Urinary bladder shows normal uniform wall thickness with smooth inner margin.

❖ Right UTA		
• Pulsatility index	-	0.1
❖ Left UTA		
• Pulsatility index	-	0.2
• Mean PI percentile	-	0.15
Result	-	Normal

P.T.O.



**Life
Care**

**SCAN & RESEARCH CENTRE
DIAGNOSTIC CENTER**

■ Om Parisar, Arya Nagar, Durg (C.G.) 491 001
Ph : 0788-2355701, 2355702. Mo : 8349999518
E-mail : lsr@lifecarescan.com | website : www.lifecarescan.com
■ Shivrath Complex, Beside Chouhan Estate, Bhalal (C.G.) 490 023
Ph : 0788-4910002, 4910003, Mo.: 9109176001
E-mail : isdbhalal@gmail.com | website : www.lifecarescan.com
Free Blood Sample Collection From Home, 24x7 Service

TEST REPORT

NAME: MRS. RINKEE MAHOBIA

AGE: 31 YEARS

SEX: F

IMPRESSION:

- ❖ Single intrauterine gestational sac with single live fetus with heart activity seen at the time of examination with gestational age of 11 weeks 04 days.
- ❖ Expected date of delivery by ultrasound: 12.03.2025+/- 10 days.
- ❖ Uterine artery screen negative for PIH.
- ❖ Measured nuchal translucency (0.8 mm) is 15th percentile for present CRL.

Suggest:- Follow up anomaly scan at 19-21 weeks. Correlation with biochemical markers.

DECLARATION:- I Dr. Suraj kabra: Declare that while conducting USG, I have neither detected nor disclosed the sex of her fetus to anybody in any manner.

All measurement including estimated fetal weight are subject to statistical variations.

*Thanks for the reference,
With regards,*


Dr. Girish Verma
M.D., D.M.R.D.
Consultant Radiologist

Dr. Suraj Kabra
MBBS, D.N.B.
Consultant Radiologist

Dr. Abhishek Das
MBBS., MD.
Consultant Radiologist

Dr. Sonal Goyal
MBBS, MD
Consultant Radiologist

These reports are for assisting doctors, physicians in their treatment and not for medico legal purpose and should be related clinically.