



VARDHAMAN
RL DIAGNOSTIC
CENTRE

We Believe in Service & Satisfaction

Dr. Roshan V. Lodha

MBBS, DMRD

Reg. No. 2009/03/1125

3D / 4D | SONOGRAPHY | COLOUR DOPPLER | 2D ECHO | X-RAY | PATHOLOGY

DATE : 01/09/2024

NAME : MANASI BRAMHANE/ PHULWARE

REF : DR. ZOHARA SIAMWALA

OBSTETRIC SONOGRAPHY (NT SCAN)

LMP: 08/06/2024 AMENORRHOEA : 12 WKS 1 DAY EDD BY LMP : 15/03/2025

A single live intrauterine fetus is seen.

Fetal appearances are satisfactory. No gross anomaly is seen.

Nuchal translucency thickness is 1.0 mm.

Nasal bone is well formed & normal.

Shape of the head is normal. Falx is central.

No abdominal wall defect. Limbs visualized.

Fetal cardiac activity is normal, FHR 147 bt/min

CRL : 6.20 cm 12 weeks 4 days

Placenta is ANTERIOR AND LOW REACHING UPTO THE OS.

Cord is normal.

Liquor is adequate.

Internal os is closed. Cervix is normal in length (3.82 cm).

No funneling of membranes is seen.

Adnexae normal.

IMPRESSION:

A NORMAL INTRAUTERINE GESTATION OF 12WKS 4DAYS.

EDD BY USG : 12/03/2025

ADV. FOLLOW UP AT 18-20 WEEKS.

NOTE:

All fetal anomalies may not be detected at every examination due to fetal positions, fetal movements, amniotic fluid, technical difficulties and maternal body habitus

DECLARATION OF DOCTOR:

I, Dr. Roshan Lodha declare that while conducting ultrasonography/image scanning on the above patient, I have neither detected nor disclosed the sex of her foetus to any body in any manner.

DR. ROSHAN LODHA
RADIOLOGIST

Many thanks for reference. Feedback is welcome.

207, Second Floor, Above Hotel Jyoti, Picaso Plaza, NIBM Road, Kondhwa, Pune - 411048.
Tel : +91 20 2683 5050. Mobile : 9158 00 5050. E-mail : dr.roshan1211@gmail.com



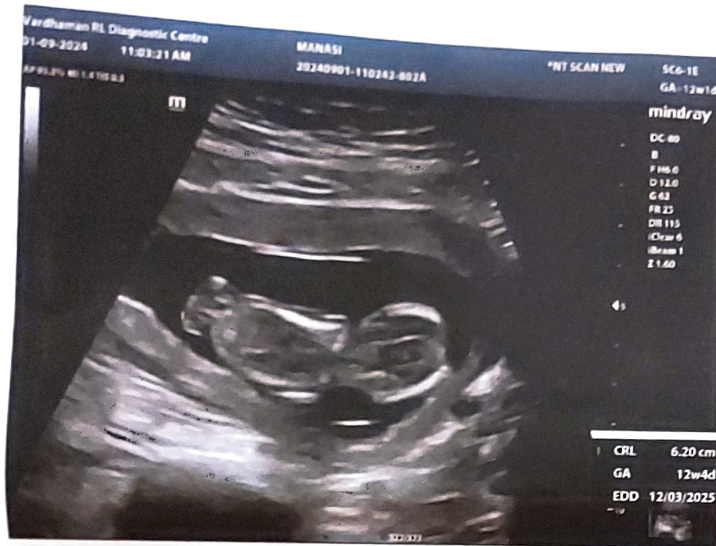

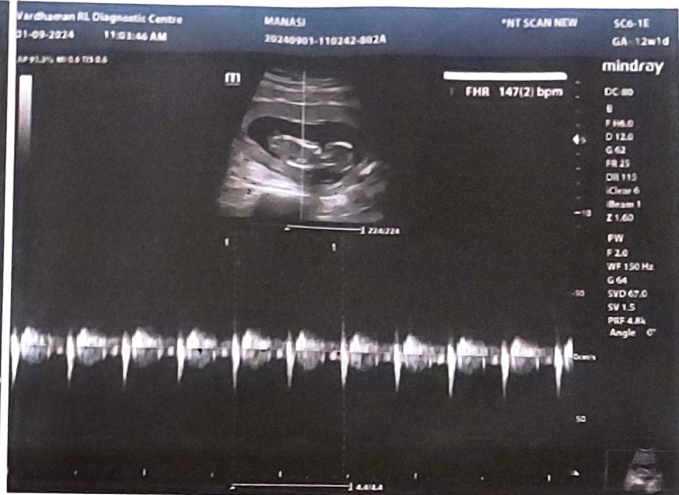

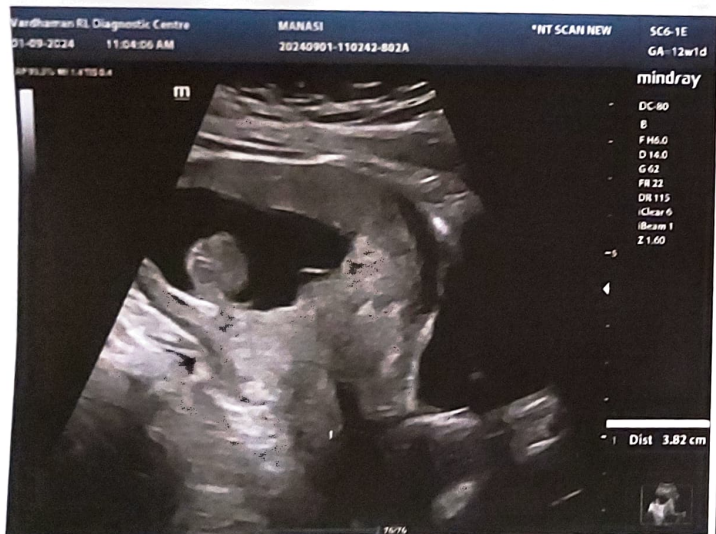

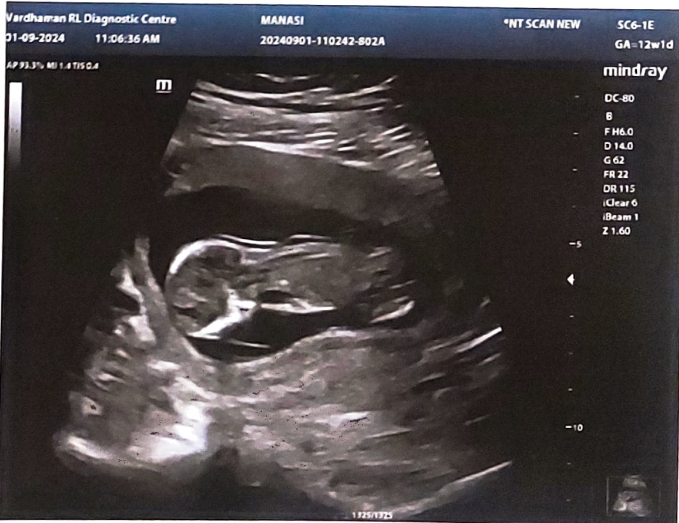

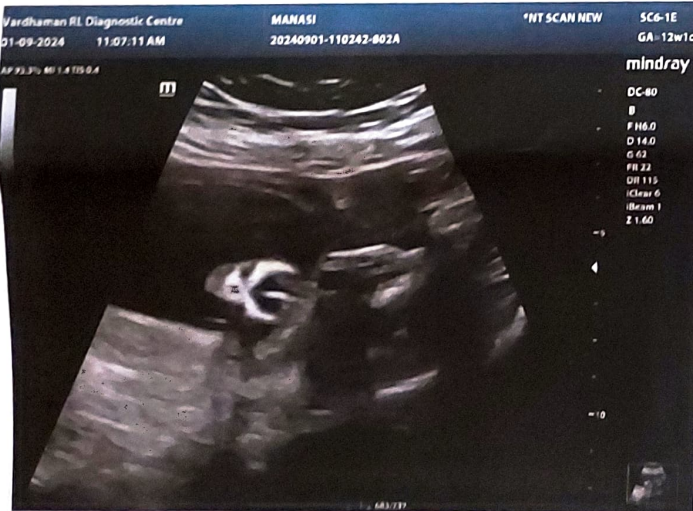

Name: MANABI DOB: Operator:
ID: 20240901-110242-802A Age: Ref. Physician:
LMP: 08/06/2024 GA: 12w1d EDD(LMP): 15/03/2025 AUA 12w4d EDD(AUA): 12/03/2025

Formula	Value	1	2	3	Method	GA	Range
2D Measurements							
CRL	HadiLock 8.20cm	8.20			Avg	12w4d	11w4d-13w4d
Doppler Measurements							
FHR	147bpm	147					
Comments:							