

Double Marley

Name - Meena Rawate

Age - 40 y/f

DOB - 15/9/1982

UMP - 8/06/2024

Height - 5 feet 2 inch

Weight - 58.0 kg



**Life
Care**

SCAN & RESEARCH CENTRE

DIAGNOSTIC CENTRE

Om Parisar, Arya Nagar, Durg (C.G.) 491 001
Ph : 0788-2355701, 2355702, Mo. : 8349999518
E-mail : lsr@lifecarescan.com | website : www.lifecarescan.com
Shivnath Complex, Beside Chouhan Estate, Bhilai (C.G.) 490 023
Ph : 0788-4910002, 4910003, Mo. : 9109176001
E-mail : isdbhilai@gmail.com | website : www.lifecarescan.com
3T MRI, 128 Cardiac CT Scan, 4D USG, DR Xray, BMD, CBCT, Endoscopy, X-ray Mammography
Free Blood Sample Collection From Home, 24x7 Service

Reg. No : 070924/133
NAME : MRS. MEERA RAWATE

TEST REPORT

AGE: 41 YEARS

Date: 07.09.2024
SEX: F

REF. BY. : DR. MANASI GULATI - DGO

TYPED BY - RV

Ultrasonography of gravid uterus (Early anomaly/NT scan)

- ❖ Single intrauterine gestational sac seen.
- ❖ Good decidual reaction.
- ❖ Single live fetus is seen.
- ❖ CRL measures 7.02 cm, corresponds to 13 weeks 02 day.
- ❖ Foetal cardiac activity is noted. Heart rate 154 b/min.
- ❖ Placenta : Posterior wall, **low lying** , grade-I.
- ❖ OS closed.
- ❖ **Nuchal translucency- 1.6 mm.**
- ❖ **Nasal bone 3.4 mm.**
- ❖ **Ductus venosus flow normal.**
- ❖ Both ovaries appear normal in size and echotexture.
- ❖ Cervix appears normal 3.7 cm.
- ❖ No adenexal mass lesion noted.
- ❖ Urinary bladder shows normal uniform wall thickness with smooth inner margin.
- ❖ Right UTA
Pulsatility index - 0.6
- ❖ Left UTA
Pulsatility index - 0.7
- ❖ Mean PI percentile - 0.65
- Result - Normal**

P.T.O.



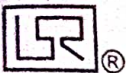

Life Care

SCAN & RESEARCH CENTRE

DIAGNOSTIC CENTRE

Om Parisar, Arya Nagar, Durg (C.G.) 491 001
Ph : 0788-2355701, 2355702, Mo. : 8349999518
E-mail : lsr@lifecarescan.com | website : www.lifecarescan.com

Shivnath Complex, Beside Chouhan Estate, Bhilai (C.G.) 490 023
Ph : 0788-4910002, 4910003, Mo. : 9109176001
E-mail : lsdbhilai@gmail.com | website : www.lifecarescan.com

3T MRI, 128 Cardiac CT Scan, 4D USG, DR Xray, BMD, CBCT, Endoscopy, X-ray Mammogram
Free Blood Sample Collection From Home, 24x7 Service

TEST REPORT

NAME : MRS. MEERA RAWATE

AGE: 41 YEARS

SEX: F

IMPRESSION :

- ❖ Single intrauterine gestational sac with single live fetus with heart activity seen at the time of examination with gestational age of 13 weeks 02 day.
- ❖ Expected date of delivery by ultrasound: 13.03.2025 +/- 10 days.
- ❖ Measured nuchal translucency (1.6 mm) is 35th percentile for present CRL.

Suggest:- Follow up anomaly scan at 19-21 weeks. Double marker correlation.

NOTE :- I Declare that while conducting USG, I have neither detected nor disclosed the sex of her fetus to anybody in any manner.

Dr. Girish Verma
M.D., D.M.R.D.
Consultant Radiologist

Dr. Suraj Kabra
MBBS, D.N.B.
Consultant Radiologist

Dr. Abhishek Das
MBBS, MD.
Consultant Radiologist

Dr. Sonal Goyal
MBBS, MD
Consultant Radiologist

These reports are for assisting doctors, physicians in their treatment and not for medico legal purpose and should be related clinically.

Pathological Investigation/Radiological impression are merely opinion and the final diagnosis as they are based on available auto generated/imaging finding. These opinions should be correlated with clinical findings a review of further evaluation may be sought whenever considered appropriate.
Condition of Reporting: 1. It is presumed that the Specimen belongs to the patient named in the test request form. 2. A test request might not be performed for following reasons: a. Insufficient Specimen quality b. Unacceptable Specimen quantity c. Specimen type d. Test cancelled either on request of patient or doctor, or because of incorrect code, test name or specimen received. It is expected that a fresh specimen will be sent for the purpose of repeating on the same parameters. Specimen type d. Test cancelled either on request of patient or doctor, or because of incorrect code, test name or specimen received. It is expected that a fresh specimen will be sent for the purpose of repeating on the same parameters. Specimen type d. Test cancelled either on request of patient or doctor, or because of incorrect code, test name or specimen received. It is expected that a fresh specimen will be sent for the purpose of repeating on the same parameters.