



Obst. Gynae & Infertility Center

Dr. (Mrs.) B. Dubey

M.B.B.S., M.D. (GYNAE) FCGP
Obstetrician & Gynaecologist
Reg. No. CGMC-4661



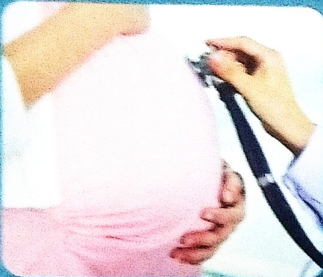

Advanced Bone & Joint Care Center

Dr. Nishant Dubey

M.B.B.S., M.S. (Ortho)
Ex. Senior Resident, PTJNMC, Raipur
Ex. Assistant Professor, CIIMS, Bilaspur
Ex. Sir Gangaram Hospital, New Delhi
Reg. No. CGMC 8007/2018



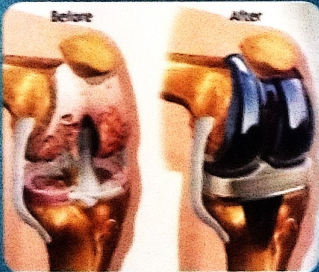

Advanced Skin, Hair & Laser Center

Dr. Aditi Bansal Dubey

M.B.B.S., D.D.V.L. (Gold Medalist)
(Dermatology Venereology & Leprology)
Consultant Dermatologist & Cosmetologist
Reg. No. CGMC 10940/2021



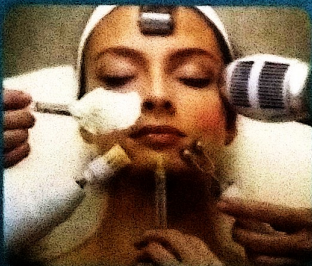

**SUNDAY
CLOSED**

DUBEY MULTISPECIALITY HOSPITAL

MATERNITY | ORTHOPEDICS | SKIN

Clinic & Residence : Telipara, New Bus Stand Road, BILASPUR 495 001 (C.G.) TEL : 07752-223211

Date: 24/1/2024

Diagnosis

7. Follicle Ache

7. Myoma 40

0.0. 24.5 / 40.1 / 6.8

Sys. Ache 20.0

9. 9. 5 / 1 = 1 =

Sy. PAC 1

- 1 -

7. Dexamet 50 (30)

Since 1987

Glucose 100 9-24

अगर किसी को COVID-19 हो तो उसके लिये संस्था एवं चिकित्सक जिम्मेदार नहीं होंगे।

TIMING : 11.00 A.M. TO 02.00 P.M. | 05.30 P.M. TO 07.30 P.M.

NAME: SMT. SWAPNA MODI JAJODIA AGE/SEX: 31 YRS/F
REF. BY: DR. (MRS) B. DUBEY DATE: 27/08/2024
LMP: 03/07/2024 EDD: 09/04/2025 LMP GUIDED GA: 7.6 WEEKS
INDICATION: NO.1 (CONFIRM CONCEPTION AND VIABILITY)

REAL-TIME B-MODE PELVIC SCANNING REVEALS:

ANTEVERTED GRAVID UTERUS IN MIDLINE MEASURING 12.2CMX5.6CMX8.2CM.
MYOMETRIAL ECHOES ARE HOMOGENOUS.

A SINGLE GESTATIONAL SAC IS SEEN IN INTRAUTERINE LOCATION.
IT HAS FAIRLY WELL-DEFINED OUTLINE AND REGULAR MARGINS.
MEAN SAC DIAMETER IS 3.11 CM, CORRESPONDING TO 8.2 WEEKS GESTATION.
IMPLANTATION IS IN FUNDAL PORTION OF CAVITY.
TURGIDITY OF THE SAC IS WELL MAINTAINED.

EMBRYONIC POLE AND SECONDARY YOLK SAC ARE SEEN WITHIN THE SAC.
EMBRYONIC CARDIAC ACTIVITY IS PRESENT; FHR: 175 /MIN. REGULAR.
CRL IS 1.43 CM CORRESPONDING TO 7.5 WEEKS GESTATION.

CHORIO-DECIDUAL REACTION APPEARED ADEQUATE.
THERE IS NO E/O SUB-CHORIONIC COLLECTION AT THE TIME OF EXAMINATION.

CERVIX UTERI IS 3.7 CM LONG. INTERNAL OS OF CERVIX IS CLOSED.
URINARY BLADDER AND PELVIC ADNEXAE ARE WITHIN NORMAL LIMITS.
BOTH OVARIES ARE NORMAL IN SIZE AND APPEARANCE.
NO FREE FLUID SEEN IN PELVIC CAVITY.

MATERNAL ABDOMINAL SCANNING REVEALS NORMAL SIZED LIVER, GALL-BLADDER, KIDNEYS,
PANCREAS AND SPLEEN. NO FREE FLUID OR ABDOMINAL LYMPHADENOPATHY VISUALISED.
NO EVIDENCE OF OBSTRUCTIVE UROPATHY SEEN ON EITHER SIDE.

USG GUIDED EDD: 09/04/2025.

IMP: 1) NORMALLY SITED LIVE INTRA-UTERINE GESTATION.
CGA: 7-8 WEEKS.
2) PELVIC SCAN IS WITHIN NORMAL LIMITS.

**(REVIEW SUGGESTED BETWEEN 11.6-13.6 WEEKS FOR EARLY ANOMALY
AND NT/NB SCAN.....27/09/2024 TO 11/10/2024).**

**I, DR. SHAILAJA GHOSH, DECLARE THAT WHILE CONDUCTING ULTRASOUND SCANNING ON
MRS. SWAPNA MODI JAJODIA, I HAVE NEITHER DETECTED NOR DISCLOSED THE SEX OF HER
FOETUS TO ANYBODY IN ANY MANNER.**

DR. SHAILAJA GHOSH
(SONOLOGIST)

- **THANKS FOR REFERENCE.**
- **PRE-NATAL SEX-DETERMINATION TEST IS NOT DONE HERE.**

Dr. Shailaja Ghosh
MBBS FCGP, MIFUMB, CBT
Consultant Sonologist
Reg No CGMC 883/2007
PCPNDT REG No BILA 1019