

33

Dr. Lakshmi Choudhary
Gold Medalist (F.P.)
MS, FICOG, FICS
Time 11.00 AM - 1.00 PM
SUNDAY CLOSED

  **LAKSHMI NURSING HOME**
MAIN ROAD, HINOO, RANCHI - 834 002
Reception Phone No.: 9264449541/0651-3500101, 3500102

Dr. Manisha Choudhary
M.B.B.S. DGO
Time 11.00 AM - 2.00 PM
For Information:
9299392087, 7739103362, 9939142704
From 09.00 AM to 07.00 PM Only
SUNDAY CLOSED

Dr. S. T. Ahmad
MD (Medicine)

Dr. Nishit S. Tigga
MS (FICS)
General & Laparoscopic Surgeon
Time 07.00 PM - 8.00 PM
Monday To Saturday

Dr. Randhir Kumar
M.B.B.S. Ortho. MS (Surgery) FIAGES
Ex. Resident (RIMS) Neuro Surgery
Time 02.30 PM - 4.00 PM
Mon, Tue, Wed, Thur, Fri, Sun

Dr. O. P. Singh
Gen. Medicine

Dr. Simmi Mahesh
M.B.B.S. PGDMCH
Time 10.00 AM - 01.00 PM
Tuesday, Thursday, Saturday
Mob. - 7779878686

Dr. Nibha Karan
M.B.B.S. PGDMCH
Time 06.00 PM - 07.00 PM
Mob. - 7739494866

**Neonatal and
Child Specialist**
OPD TIMING: (Monday to Saturday)
Time 08.00 AM - 9.00 AM
05.30 PM - 6.30 PM
Sunday : 10.00 AM to 11.00 AM

ULTRASOUND
Time 09.30 AM - 02.00 PM
02.30 PM - 7.00 PM
Sunday Closed

Mrs - Nisana Nigam 26yr 24.8.24
W/O Mr - Md. Kaleem Ashok Nagar
BP - 140/80
WT - 58kg
DHP - 24.6.24.
OH - 43 P, L, A2 - P₂ - normal
J₂ - on 2 1/2 y ND - LNH
epo Fever J₂ - normal - clear by med - 19.11.23
Gastritis Temp - 98.2°F
Paen abdo.

see info PA
208

At
1. TVS today
2. Chaf 52 (3000) 62
3. Ecopm 70 62
4. Tmp 100 - 17
5. Symp 100 -
④
24/8/24

NT scan on
24.9.24.
+ Dual marker

See
H57
75H
H1W
H5H
V0H

Valid for 15 days only

24 Hours Emergency Services

Registered with MSME Regn. No. UDYAM-JH-20-0045549 GOVERNMENT OF JHARKHAND Provisional Registration NO. 2036403235

Ultrasound

LAKSHMI NURSING HOME
MAIN ROAD, HINOO, RANCHI - 834 002
Phone : 92644 49541, 0651-3500101 / 0651-3500102

Reg. Under PC, PNDT Act
Reg. No. : 147/2008



Patient's Name :
AFSANA NIGAR

Referring Dr.

U/S No.:

647

Date :

Part ~~SEX~~ **REPORT**

24/09/24

Thanks For The Reference

Uterus was gravid.

There was a single gestational sac .

A single foetal pole within the sac seen.

Foetal cardiac activity seen.(161/M)

NT measured 1.4 mm(normal)

Nasal bone seen

CRL measured 6.2 cms corresponding to 12 W 5 D

IMPRESSION:

Single live foetus of 12 wks 5 days of gestation

EDD : 3/4/2025

I Solemnly declare that I have not disclosed the sex of the foetus in any manner of the body.

Dr. SHIFALI PRASAD
M.B.B.S., M.S

Sonologist
Reg No. 1739

Ultra Sonologist

ULTRASOUND REPORT ARE MADE ON THE BASIS OF IMAGES CREATED BY DIFFERENT MACHINES.
THERE ARE DIFFERENT INTERPRETATIONS BY DIFFERENT EXPERTS. IT ALSO SUFFERS TECHNICAL LIMITATIONS.
THEREFORE SHOULD NOT BE USED FOR MEDICO LEGAL PURPOSES



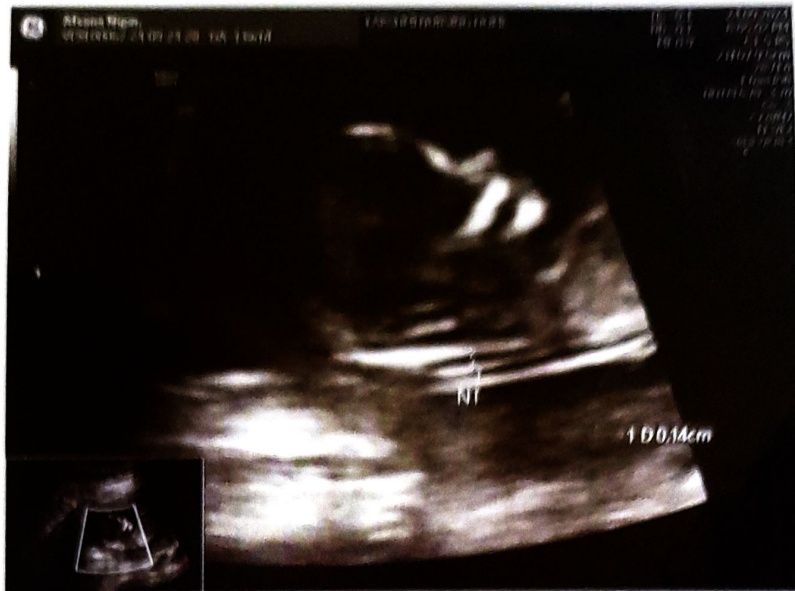

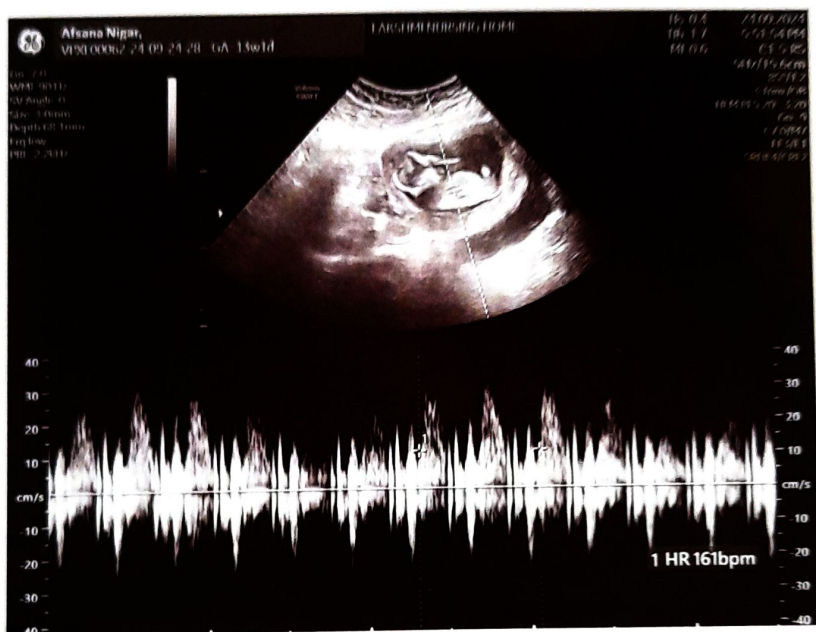

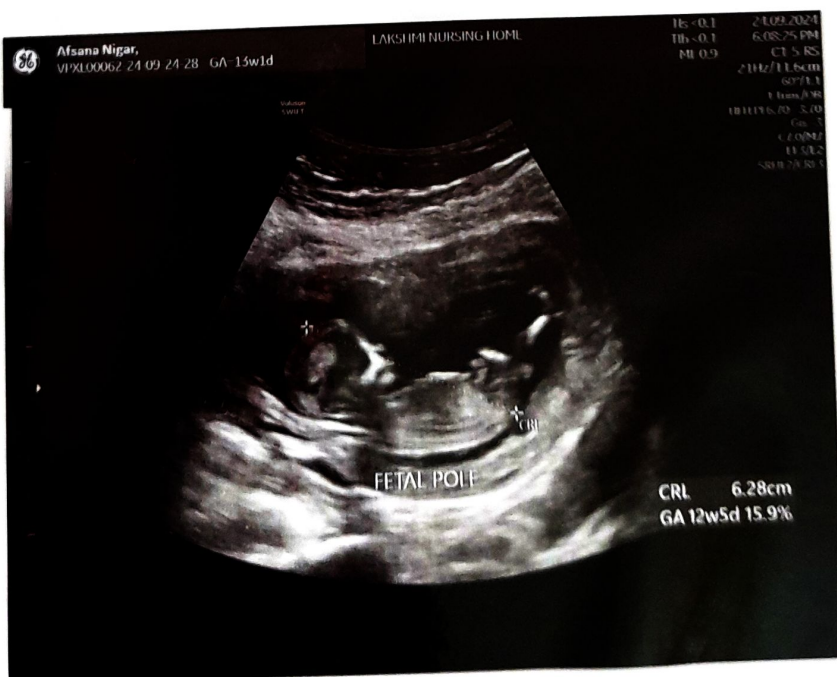

① AFSANA NIGAR
P/26

DR. MANISHA CHAUDHARY

Hgt - 5'12

Wt - 59 kg

L.M.P. - 24/6/24

Date - 02/06/1995