



NABL
MC3035

TEST REQUISITION FORM (TRF)



Excellence In Health Care

SPL CODE : SPL 66030 ANKASH PATHO

Lab BSP

Date : 23/09/12

S.No. Patient Name in Capital Age Sex Test Code & Test Name Sample Type Barcode No. Sample Collection Date & Time Ref. Customer Ref. Doctor

1.	MRS- RANI GUPTA	F/26	Double, Marker	Serum	24217713	26/09/12		
2.								
3.	MRS- BHAVIYARN	F/55	T3 T4, TSH, V12 B12	Serum	24247691	26/09/12		
4.	BAT KEWAT		Blood Culture	Blood in Culture Bott	24247730			
5.								

* Note Attached Clinical Report If Required

DUBEY MULTISPECIALITY HOSPITAL

MATERNITY | ORTHOPEDICS | SKIN

Clinic & Residence : Telipara, New Bus Stand Road, BILASPUR 495 001 (C.G.) TEL. : 07752-223211

John Gupta

Date: 26/07/2021



Obst, Gynae & Infertility Center

Dr.(Mrs.)B.Dubey

M.B.B.S., M.D. (GYNAE) FCGP
Obstetrician & Gynaecologist
Reg. No. CGMC/4661



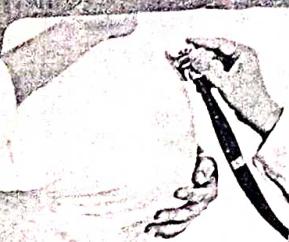

Advanced Bone & Joint Care Center

Dr. Nishant Dubey

M.B.B.S., M.S. (Ortho)
Ex. Senior Resident, PTI JNMC, Raipur
Ex. Assistant Professor, CHIMS, Bilaspur
Ex. Sir Ganganagar Hospital, New Delhi
Reg. No. CGMC 8007/2018



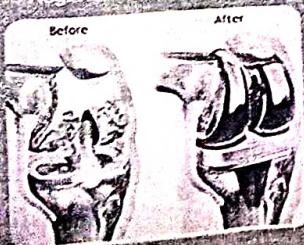

Advanced Skin, Hair & Laser Center

Dr. Aditi Bansal Dubey

M.B.B.S. (Dermatology & Venereology)
(Dermatologist & Venereologist)
Consultant Dermatologist & Venereologist
Reg. No. CGMC 8007/2018



7. Dec → 30

7. Aug → 30

7. Decyle & after
in 1 mo

7. Decyle

2 Dec → 30

7. Decile → 30

1 day

Sept Review

1 day

7. Thymectomy → 30

7. Decile → 30

7. Decile → 30

आप किसी को COVID-19 से तो उसके लिये बेट्टा नहीं चिरिक्ताकर रिसोर्स नहीं हैं।

TIMING : 11.00 A.M. TO 02.00 P.M. | 05.00 P.M. TO 07.00 P.M.



भारत सरकार



आधार

भारत सरकार
Government of India

भारतीय विशेष पहचान प्राधिकरण
Unique Identification Authority of India

नामांकन क्रम / Enrollment No. : 0515/46117/01496

To
Ranu Gupt
रानु गुप्त
D.O.B. Anil Bhujwa,
Behind mahajan lali,
C.L.P. Ward,
VTC. Murwara, PO. Kalni,
Sub District. Murwara, District. Kalni,
State. Madhya Pradesh, PIN Code. 483501,
Mobile 9516034457

86651751



KF866517517FI



आपका आधार क्रमांक / Your Aadhaar No. :

5424 6448 0919

मेरा आधार, मेरी पहचान



भारत सरकार
Government of India



Issue Date: 29/10/2012



रानु गुप्त
Ranu Gupt
जन्म तिथि / DOB 20/02/1997
महिला / Female

5424 6448 0919

मेरा आधार, मेरी पहचान

Height - 5.2
Weight - 61 kg.

"Shri Gopal"

SHU DIAGNOSTIC CENTER

Opposite to CMS Main Gate, Bilaspur (C.G.) 495 001 Mo.: 9755230012 (Clinic)

DR. MAMTA SAHU
MBBS, DMRD
Consulting Radiologist
Reg. No. CGMC 379/2005

Pt. Name : Mrs. RANU GUPTA
Ref. By : Dr. Mrs. B. DUBEY (MD)

Age/Sex : 26 Yrs/F
Date : 08/09/2024

OBSTETRIC SONOGRAPHY REPORT (1st TRIMESTER)

Indication No: -1 & 2

LMP : 19/07/2024

GA : 07 WKS 2 DAYS

EDD : 25/04/2025

The uterus is antverted, bulky in size (physiological) & shows normal shape & Echotexture. There is single well defined gestational sac seen in the uterus.

Single embryo with secondary yolk sac seen.
Cardiac activity seen. FHR : 152 b/min

The CRL = 12.7 mm = 7 wks 3 days. (>99 % ILE)

The usg guided E.D.D. is 24/04/2025 (+/- 1 wks).

Cervix appears normal, Cervical length is 4.5 cm. Internal os is closed.

Right ovary is normal in size, shape & echotexture. It measures 3.5 x 1.3 cm.

Left ovary is normal in size, shape & echotexture. It measures 3.9 x 2.1 cm.

- No mass lesion seen in either adenexa.
- No free fluid noted in the pelvic cavity.

IMPRESSION:- EARLY SINGLE LIVE, INTRAUTERINE PREGNANCY SEEN WITH SONIC MATURITY OF 7 WKS 3 DAYS AT THE TIME OF EXAMINATION.

Suggested follow up at 12-14 wks for NT evaluation of fetus.

Thanks for reference.

All measurements including estimated fetal weight are subjected to statical variation.

Not all anomalies can be detected on sonography.

Declaration :- I Dr. Mamta Sahu declare that while conducting usg of Mrs. Ranu Gupta, W/o Mr. Akshay

Gupta, I have neither detected nor disclosed the sex of her foetus to anybody in any manner.

Please intimate us if any typing mistakes and send the report for correction within 5 days.

Dr. Mrs. Mamta Sahu
DMRD

**PRE-NATAL SEX
DETERMINATION
IS NOT DONE HERE**

ULTRASOUND DIAGNOSIS IS BASIS ON APPEARANCE OF GRAY SCALE SHADES, AND IT IS ALSO AFFECTED BY TECHNICAL PITFALLS. HENCE IT SUGGESTED TO CORRELATE ULTRASOUND OBSERVATION WITH CLINICAL AND OTHER INVESTIGATIVE FINDING TO REACH THE FINAL DIAGNOSIS. NO LEGAL LIABILITY IS ACCEPTED NOT FOR MEDICO LEGAL PURPOSE