

**VARDHAMAN
RL DIAGNOSTIC
CENTRE**
We Believe in Service & Satisfaction

Dr. Roshan V. Lodha
MBBS, DMRD
Reg. No. 2009/03/1125

3D / 4D | SONOGRAPHY | COLOUR DOPPLER | 2D ECHO | X-RAY | PATHOLOGY

DATE : 04/10/2024
NAME : MRS. SHIVANI SHAH
REF : DR. PAYAL NARANG

OBSTETRIC SONOGRAPHY (NT SCAN)

LMP: 06/07/2024 AMENORRHOEA : 12 WKS 6 DAY EDD BY LMP : 12/04/2025

A single live intrauterine fetus is seen.

Fetal appearances are satisfactory. No gross anomaly is seen.

Nuchal translucency thickness is 1.1 mm.

Nasal bone is well formed & normal.

Shape of the head is normal. Falx is central.

No abdominal wall defect. Limbs visualized.

Fetal cardiac activity is normal, FHR 155 bt/m in

CRL : 6.82 cm 13 weeks 1 days

Placenta is ANTERIOR.

Cord is normal.

Liquor is adequate.

Internal os is closed. Cervix is normal in length (3.31 cm).

No funneling of membranes is seen.

Adnexae normal.

IMPRESSION:

A NORMAL INTRAUTERINE GESTATION OF 13WKS 1DAYS.

EDD BY USG : 10/04/2025

ADV. FOLLOW UP AT 18-20 WEEKS.

NOTE:

All fetal anomalies may not be detected at every examination due to fetal positions, fetal movements, amniotic fluid, technical difficulties and maternal body habitus

DECLARATION OF DOCTOR:

I, Dr. Roshan Lodha declare that while conducting ultrasonography/image scanning on the above patient, I have neither detected nor disclosed the sex of her foetus to any body in any manner.

DR. ROSHAN LODHA
RADIOLOGIST

Many thanks for reference. Feedback is welcome.



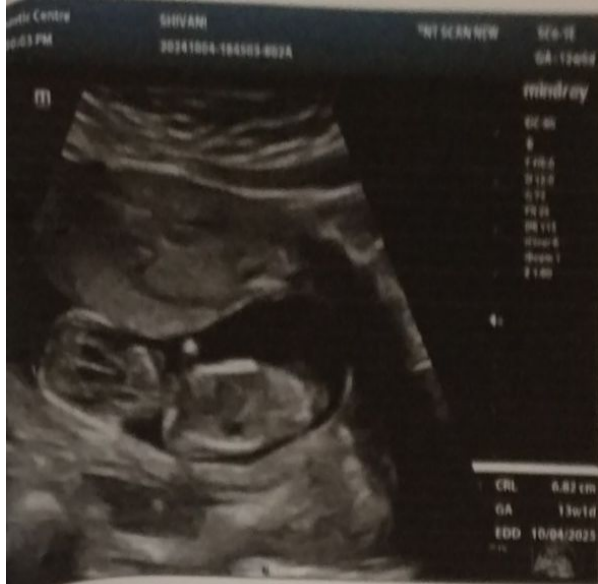

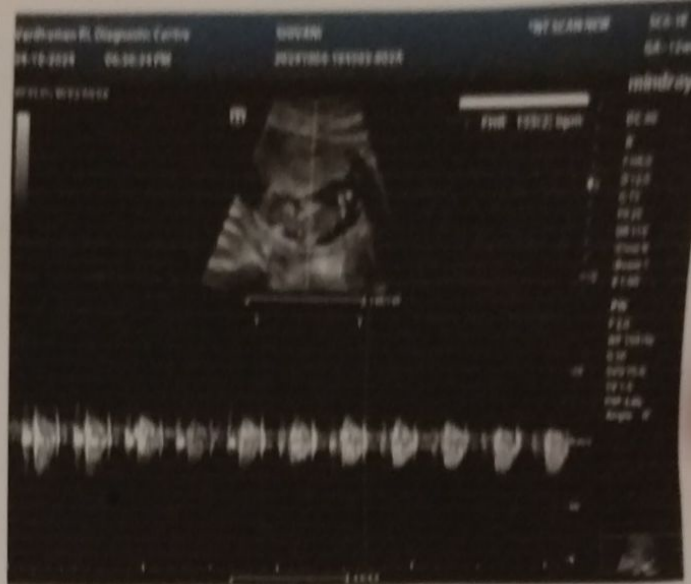

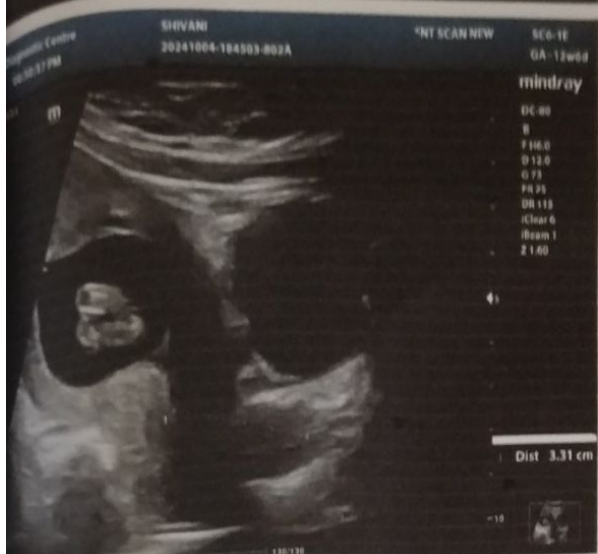

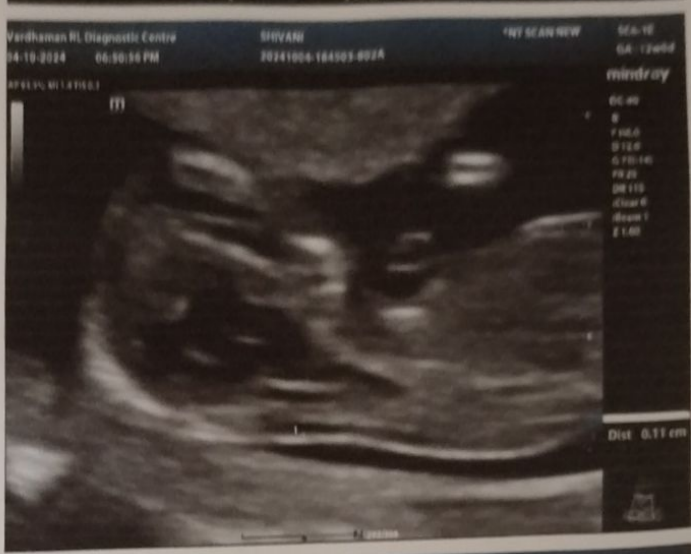

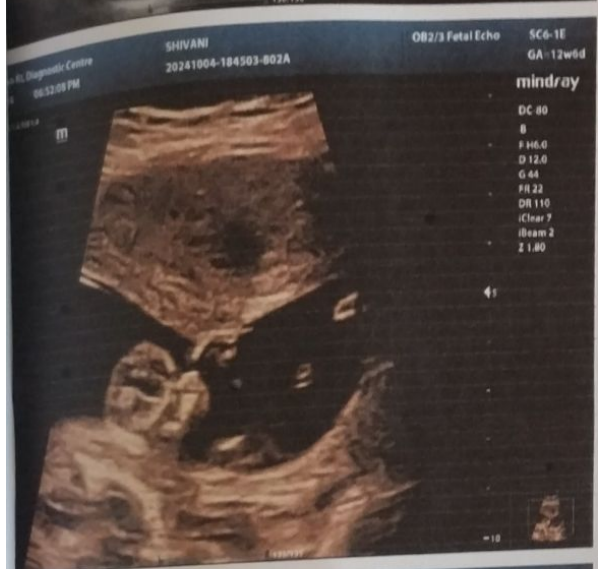

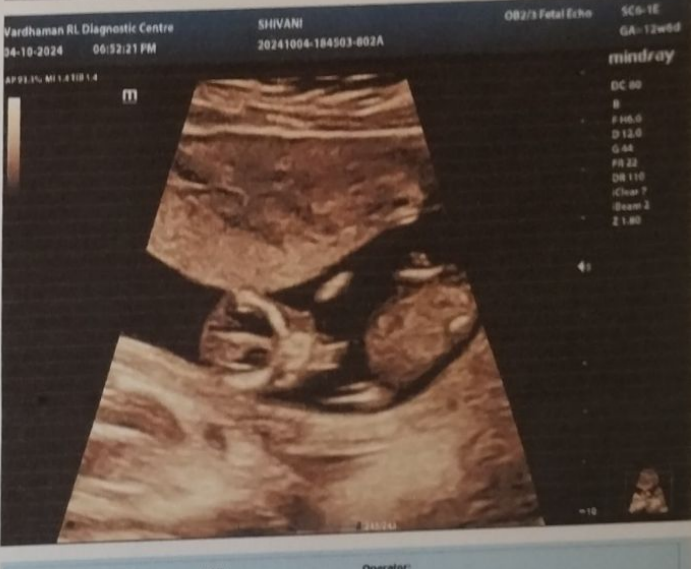

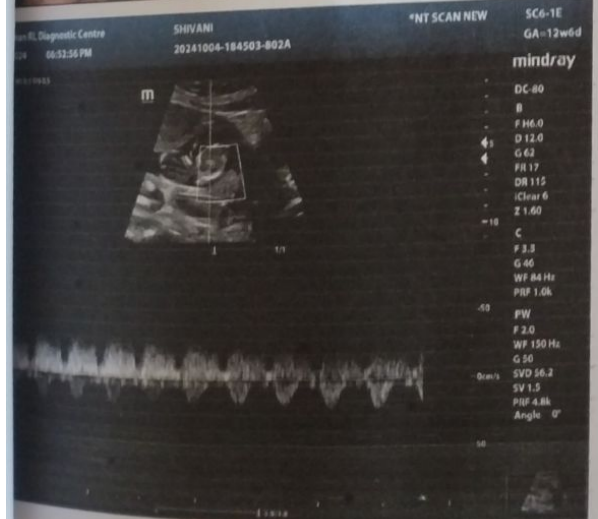

Name: SHIVANI DOB: Ref: Physician: AUA 12w1d EDD(AUA): 10/04/2025

ID: 20241004-184503-802A Age: LMP: 06/07/2024 GA: 12w6d EDD(LMP): 12/04/2025

Formula	Value	1	2	3	Method	GA	Range
2D Measurements							
CRL	Hadlock 6.82cm	6.82			Avg	12w1d	12w0d-14w2d
Doppler Measurements							
PIR	155bpm	155					

Comments: