

Patient ID : P-5121

Visit Date : 01-10-2024

Patient Name : BASUDEV RAM

Referred by : DR ASHOK KUMAR YADAV MD

Age/Gender : 44Yrs, Male

Consulted by : DR. VISHWA PRAKASH JHA

UPPER GI ENDOSCOPY Report

Premedication :

Esophagus : Normal

OG Junction : 40CMS, Lax LES Hill's Grade I

Stomach :

Fundus : Multiple Superficial Ulcers

Body : Normal

Antrum : 2 SESSILE ADENOMATOUS POLYPS
ERYTHEMATOUS MUCOSA

Pylorus : Normal

Duodenum :

D1 : Normal

D2 : Normal

BIOPSY : TAKEN

Impression : Fundal Gastritis (?GORD)
ANTRAL GASTRIC POLYPS - BIOPSY TAKEN

GE JUNCTION



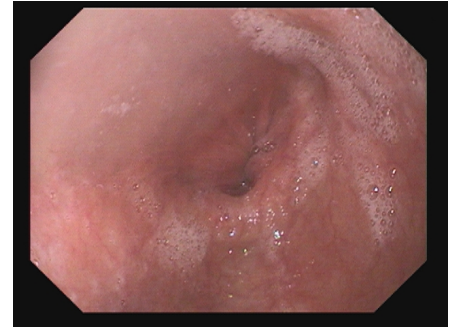

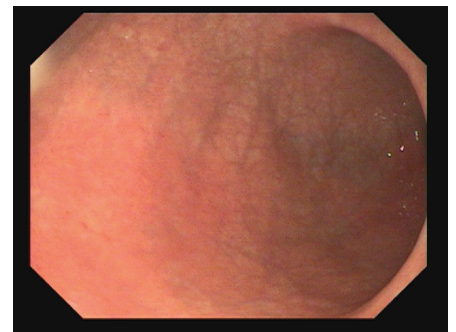

ANTRAL POLYPS



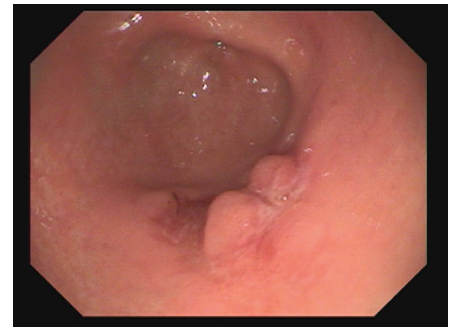

FUNDUS with Erosions



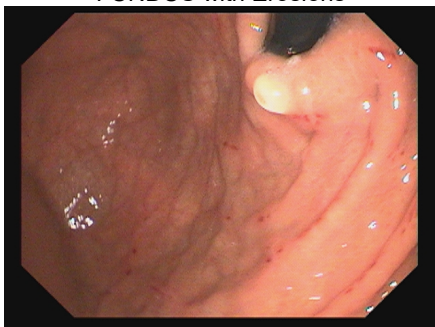

D-1 : DUODENUM



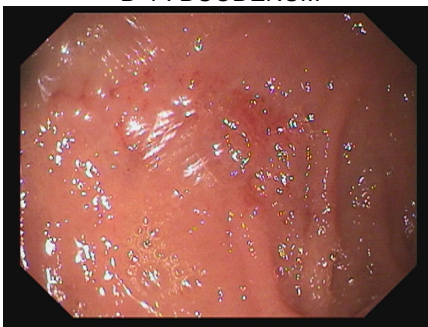

D-2 : DUODENUM

