

संपर्क : संतोष शिलवंत मो.9527181010



हाय-टेक यश डायग्नोस्टिक सेंटर

डॉ. मिलिंद सावळे

एम.बी.बी.एस., डी.एच.आर.डी., स्कॉलर एम.डी.
रजि. नं. ५२१८१
कनवर्गिंग सोनोलॉजिस्ट व रेडिओलॉजिस्ट
राष्ट्रीय मेडिकल कॉलेज - नागपुर व संपादकीय (औरंगाबाद)

Patient name	Mrs. NAMRATA VAIBHAV WAGH	Age/Sex	24 Years / Female
Patient ID	E69853-24-10-11-13	Visit no	2
Referred by	Dr. S.K. GAWADE MBBS DGO	Visit date	18/10/2024
LMP date	18/07/2024, LMP EDD: 24/04/2025[13W 1D] | C-EDD: 20/04/2025[13W 5D]		

OB - First Trimester Scan Report

Indication(s)

PRIMI, NT SCAN, FOLLOW UP USG

Real time B-mode ultrasonography of gravid uterus done by GE VOLUSON E10 BT19 Machine

Route: Transabdominal and Transvaginal

Single intrauterine gestation

Previous visit (mm/grams)

Date	Visit GA	CRL	BPD	HC	AC	FL Rt	FL Lt	EFW
11/10/2024	12W 5D	59.89						

Maternal

Cervix measured 4.00 cm in length.

Right Uterine	1.01	● — (5%)
Left Uterine	1.25	— ● — (26%)
Mean PI	1.13	— ● — (16%)

Fetus

Survey

Placenta : Fundo-Posterior, touching the internal os
Chorio-amniotic separation is noted on the posterior aspect

Liquor : Normal

Umbilical cord : Two arterise and one vein.

Fetal activity : Fetal activity present

Cardiac activity : Cardiac activity present
Fetal heart rate - 152 bpm

Biometry(Mediscan, Unit: mm)

CRL	73.57, 13W 6D	— ● — (63%)
-----	---------------	-------------

Aneuploidy Markers (mm)

Nasal Bone	Nasal bone appear normal for gestational age.
NT	1.5 — ● — (18%)
Ductus Venosus	Ductus venosus flow is normal.
Tricuspid Regurgitation	No e/o Tricuspid regurgitation.

Dr. Milind Sawale
M.B.B.S., D.M.R.D., Scholar M.D.
Reg. No. - 72181

शिवाजी नगर, मेहकर. जिल्हा - बुलढाणा. फोन : (०७२६८) २२५६५६ / ९०९९२६६५५

PTO



हाय-टेक यश डायग्नोस्टिक सेंटर

डॉ. मिलिंद सावळे

एम.बी.बी.एस., डी.एम.आर.डी., स्कॉलर एम.डी.
रेजि. नं. ७२१८१
कम्युनिटी सोलोनॉजिस्ट व रेडिओलॉजिस्ट
एलईडिट रेडिकल कॉलेज - मातंगु व संगलीनगर (औरंगाबाद)

Mrs. NAMRATA VAIBHAV WAGH / E69853-24-10-11-13 / 18/10/2024 / Visit No 2

Fetal Anatomy

Head

Skull : Seen normal and smooth.
Cranial bones : Appear normal.
Midline falx : Seen normal.
Choroid plexus : Seen normal. Fill ventricles
No identifiable intracranial lesion.

Neck .

Normal apperance .
No cystic lesion noted around neck.
Nuchal translucency thickness normal.

Spine .

Developing spine seen well.
Vrtebrae normal.
Intact overlying skin.

Face .

Orbit seen.
Eyes with lens seen .
Facial triangle seen.
Intact lips.

Thorax.

Both lungs appeared normal.
Symmetrical lung fields.
No effusion or masses.

Heart.

Rate and rhythm is normal
Cardiac situs normal.
4- chamber view is seen and appears normal.

Abdomen.

Stomach present in the left upper quadrant.
Urinary bladder seen.
Abdominal situs is normal.
Bowel loops appear normal.
Normal cord insertion .

KUB.

Both kidneys and bladder appeared normal.

Extremities.

Upper limbs seen.
Lower limbs seen.

Dr. Milind Sawale
M.B.B.S., D.M.R.D., Scholar M.D.
Reg. No. : 72181

PTO

शिवाजी नगर, मेहकर. जिल्हा - बुलढाणा. फोन : (०७२६८) २२५६५६ / २०९९२६६५५



हाय-टेक यश डायग्नोस्टिक सेंटर

डॉ. मिलिंद सावळे

एम.बी.बी.एस., डी.एच.आर.डी., स्कॉलर एम.डी.
रजि. नं. ७२१८१
कन्सल्टिंग सोनोग्राफिस्ट व रेडिओलॉजिस्ट
गर्हमैट मेडिकल कॉलेज - नागपुर व संपाजीनगर (औरंगाबाद)

Patient name	Mrs. NAMRATA VAIBHAV WAGH	Age/Sex	24 Years / Female
Patient ID	E69853-24-10-11-13	Visit no	2
Referred by	Dr. S.K. GAWADE MBBS DGO	Visit date	18/10/2024

Fetal Doppler Scan Report

Indication(s)

PRIMI, NT SCAN, FOLLOW UP USG

Real time B-mode ultrasonography of gravid uterus done by GE VOLUSON E10 BT19 Machine

Maternal

Arteries	PSV (cm/sec)	EDV (cm/sec)	RI	S/D ratio	PI	Remarks
Right Uterine	74.0	29.4	0.6	2.52	1.01	Normal
Left Uterine	44.6	15.1	0.66	2.96	1.25	Normal
Mean PI : 1.13						

Impression

Normal P.I. of both uterine arteries .

Disclaimer

Photos with declaration form enclosed.

Dr. Milind Sawale
M.B.B.S., D.M.R.D., Scholar M.D.
Reg. No. : 72181

शिवाजी नगर, मेहकर. जिल्हा - बुलढाणा. फोन : (०७२६८) २२५६५६ / ९०९९२६६५५

PTO

YASH DIAGNOSTIC CENTRE, MEHKAR

Patient name	Mrs. NAMRATA VAIBHAV WAGH	Age/Sex	24 Years / Female
Patient ID	E69853-24-10-11-13	Visit no	2
Referred by	Dr. S.K. GAWADE MBBS DGO	Visit date	18/10/2024

Visit(s) used : 11/10/2024,18/10/2024





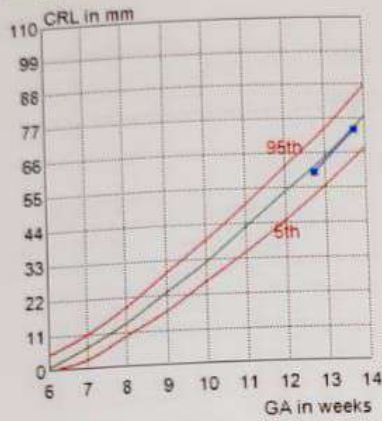

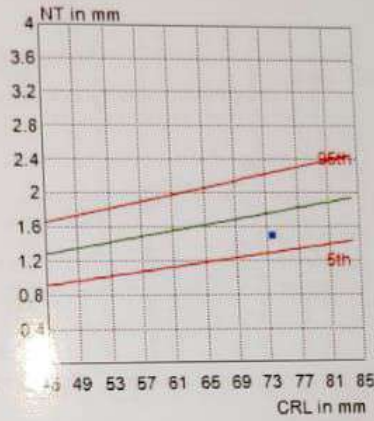

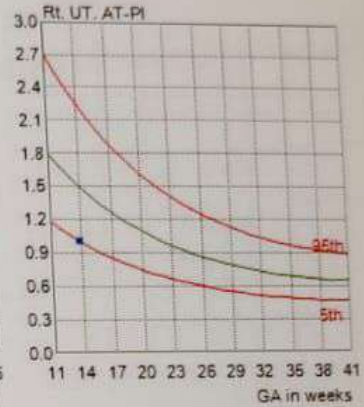

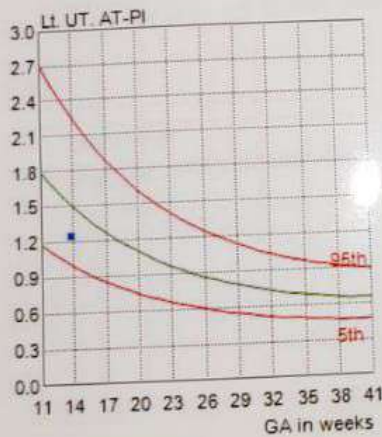

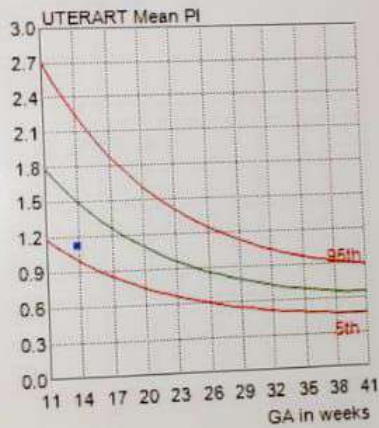

हाय-टेक यश डायग्नोस्टिक सेंटर

डॉ. मिलिंद सावळे

एम.बी.बी.एस., डी.एच.आर.डी., स्काईलर एम.डी.
रजि. नं. ४२१८१
कन्सल्टिंग सोनोग्राफिस्ट व रेडियोलॉजिस्ट
महर्षि वैदिक केंद्र - नागपूर व संगलीकर (औरंगाबाद)

Mrs. NAMRATA VAIBHAV WAGH / E69853-24-10-11-13 / 18/10/2024 / Visit No 2

Four limbs each with three segments.
Hands and feet with normal orientation.
Both adnexa appear normal.

Impression

Intrauterine gestation corresponding to a gestational age of 13 Weeks 5 Days
Gestational age assigned as per biometry (CRL) on 11/10/2024
Menstrual age 13 Weeks 1 Day
Corrected EDD 20-04-2025

Placenta - Fundo-Posterior, touching the internal os

Chorio-amniotic separation is noted on the posterior aspect

Liquor - Normal

Normal P.I. of both uterine arteries.

First trimester screening for Downs

Maternal age risk 1 in 1374

Fetus	Risk estimate - NT	Risk estimate - NT + NB
A	1 in 8082	

Disclaimer

Advice : NIPT, FOLLOW UP USG AT 16 WEEKS for structural details and clinical correlation.

(I, DR. MILIND SAWLE DECLAIR THAT I HAVE NEITHER DETECTED NOR DISCLOSED SEX OF THE FETUS TO ANYBODY IN ANY MANNER.)

Photos with declaration form enclosed.

Dr. Milind Sawale
M.B.B.S., D.M.R.D., Scholar M.D.
Reg. No.: 72181

शिवाजी नगर, मेहकर. जिल्हा - बुलढाणा. फोन : (०७२६८) २२५६५६ / ९०९९२६६५५