

21/10/24

① Mrs. Dhaneshwari Deshmukh

Age - 30 Yr

Quadruple Marker

DOB - 24/9/1993

UMP - 30/5/2024

Height - 5.2

Weight - 48 Kg.



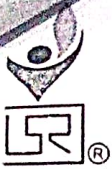

**Life
Care**

SCAN & RESEARCH CENTRE
DIAGNOSTIC CENTRE

■ Om Parisar, Arya Nagar, Durg (C.G.) 491 001
Ph : 0788-2355701, 2355702, Mo. : 8349999518
E-mail : lsr@lifecarescan.com | website : www.lifecarescan.com
■ Shlvanth Complex, Beside Chouhan Estate, Bhillal(C.G.) 490 023
Ph : 0788-4910002, 4910003, Mo. : 9109176001
E-mail : lsdbhillal@gmail.com | website : www.lifecarescan.com
■ 3T MRI, 128 Cardiac CT Scan, 4D USG, DR Xray, BMD, CBCT, Endoscopy, X-ray Mammography
Free Blood Sample Collection From Home; 24x7 Service



TEST REPORT

Reg. No : 211024/142

NAME : MRS. DHANESHWARI DESHMUKH

AGE : 30 YEARS

Date: 21.10.2024

SEX : F

REF. BY. : DR. MANSI GULATI

TYPED BY - AT

USG OBSTETRICS WITH TARGETED IMAGING FOR FOETAL ANOMALIES (TIFFA)

Single live intrauterine fetus with cephalic presentation is seen at the time of examination.

Liquor is adequate in amount.

The cardiac pulsations and fetal movements are well seen.

The fetal heart rate is = 154 b/minute.

The approximate gestational age is as follows:

Biparietal diameter	= 4.45 cm corresponds to 19.3 weeks.
Head circumference	= 16.94 cm corresponds to 19.4 weeks.
Abdominal circumference	= 13.55 cm corresponds to 19.0 weeks.
Femur length	= 3.26 cm corresponds to 20.1 weeks.
TIB	= 3.01 cm corresponds to 21.0 weeks.
FIB	= 2.66 cm corresponds to 19.2 weeks.
HL	= 3.21 cm corresponds to 20.5 weeks.
RAD	= 2.66 cm corresponds to 19.6 weeks.
Ulnar	= 2.94 cm corresponds to 21.0 weeks.
Cereb	= 2.15 cm corresponds to 20.2 weeks.

Placenta- Posterior wall grade-I, mid and lower uterine segment 2.0 cm away from internal os.

No obvious gross fetal anomaly is noticed in this examination.

The cervical canal is unremarkable.

The cervix is normal (3.5 cm).

P.T.O.

of



Life Care

SCAN & RESEARCH CENTRE
DIAGNOSTIC CENTRE

Om Parlsar, Arya Nagar, Durg (C.G.) 491 001
Ph : 0780-2355701, 2355702, Mo. : 8349990618
E-mail : lsr@lifecarescan.com | website : www.lifecarescan.com
Shivnath Complex, Bealda Chouhan Estate, Bhillal (C.G.) 490 023
Ph : 0780-4910002, 4910003, Mo. : 9109176001
E-mail : lsr@lifecarescan.com | website : www.lifecarescan.com
3T MRI, 128 Cardiac CT Scan, 4D USG, DR Xray, BMD, CDCT, Endoscopy, X-ray Mammography
Free Blood Sample Collection From Home, 24x7 Service

TEST/REPORT

NAME : MRS. DHANESHWARI DESHMUKH

AGE : 30 YEARS

SEX : F

TARGETED IMAGING FOR FETAL ANOMALIES (TIFFA)

Cerebellum	N
Cisterna Magna	N
Lateral Ventricle	N
Spine	N
Orb 1	N
Orb 2	N
Heart 4- Chamber	N
LVOT	N
RVOT	N
Stomach	N
Nasal bone	N
LIPS	N
Kidney	N
Bladder	N
Limbs	N
Cord	2 arteries

Estimated Foetal Weight Is 299 Gms -/+ 44Gms.

GA (LMP) - 20wks + 04days

EDD (LMP) - 06.03.2025

GA (AUA) - 20wks + 00days

EDD (AUA) - 10.03.2025

Bilateral Uterine Arteries Are Showing Normal Wave Form And Doppler Indices.
(Right uterine artery PI- 1.0, Left uterine artery PI- 1.1). Mean uterine PI- 1.0

P.T.O.



Life Care

SCAN & RESEARCH CENTRE
DIAGNOSTIC CENTRE

Om Parkar, Arya Nagar, Durg (C.G.) 491 001
Ph : 0788-2355701, 2355702, Mo.: 8348999518
E-mail : lsr@lifecarescan.com | website : www.lifecarescan.com

Shivnath Complex, Baido Chouhan Estate, Bhillal (C.G.) 490 023
Ph : 0788-4910002, 4910003, Mo.: 9109176001
E-mail : lsdbhillal@gmail.com | website : www.lifecarescan.com

3T MRI, 128 Cardiac CT Scan, 4D USD, DR Xray, BMD, CBCT, Endoscopy, X-ray Mammograph
Free Blood Sample Collection From Home, 24x7 Service



TEST REPORT

NAME : MRS. DHANESHWARI DESHMUKH

AGE : 30 YEARS

SEX : F

IMPRESSION:-

- Single Live Intrauterine Pregnancy cephalic Presentation Is Seen At The Time Of Examination Of 20 weeks + 00 days.

(All measurement including foetal weight is subject to statistical variation. Fetal echo is not done.)

Note: - I Declare that while conducting USG, i have neither detected nor disclosed the sex of her fetus to any body in any manner.

Not all anomalies can be detected on sonography. Detection of anomalies is dependent on fetal position, gestational age. Maternal abdominal obesity and other technical parameters. Fetal limb anomalies not always detectable due to position. Follow up scanning and second opinion are always advisable. For detection of cardiac anomaly foetal echography is necessary. Ear anomalies cannot be detected.

Thanks for the reference,
With regards,

Dr. Girish Verma
M.D., D.M.R.D.
Consultant Radiologist


Dr. Suraj Kabra
MBBS/D.N.B.
Consultant Radiologist

Dr. Abhishek Das
MBBS, MD.
Consultant Radiologist

Dr. Sonal
MBBS, MD
Consultant Radiologist

These reports are for assisting doctors, physicians in their treatment and not for medico legal purpose and should be related clinically.

Pathological Investigation/Radiological impression are merely opinion and the final diagnosis as they are based on available auto generated/imaging finding. These opinions should be correlated with clinical findings a review of further evaluation may be sought whenever considered appropriate.
Condition of Reporting: 1. It is presumed that the Specimen belongs to the patient named in the test request form. 2. A test request must be accompanied by a specimen type d. Test cancelled either on request of patient or doctor, or because of incorrect code.