

Dr. Verma's

Multispeciality Hospital (V.M.H.)

डॉ. नेहा मादुरवार (वर्मा)

M.B.B.S., M.S., D.N.B., (Gynaec & Obstetrics)
F.M.I.S., Laparoscopic Surgeon &
Fertility Specialist
Fellowship in Infertility Treatment

agpur OPD Timing : Morning - 11.00 am to 2 pm Evening - 7.00 pm to 9.30 pm
Khaperkherda OPD Timing : Morning By Appointment Evening - 3.00 pm to 6.00 pm
(Stay strictly by Appointment Only)



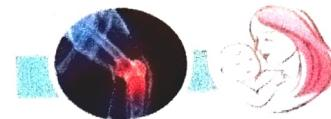

डॉ. अग्रिम वर्मा, कर्मा

M.B.B.S., D. Ortho (Mumbai)
Trauma, Joint Replacement
& Arthroscopy Surgeon

Patient Name :

Age. : Date:- 20/10/2024

Date :

Name of patient: - Mrs. SUPRIYA MESHRAM

Age: - 35Yrs.

Ref by : - Dr. NEHA MADURWAR (MBBS, MS, DNB, FMIS)

OBSTETRIC SONOGRAPHY

- Single, LIVE, Foetus seen in uterine cavity.
- Gestation age of foetus **13 weeks 2 day** which is corresponding with Menstrual age. (**LMP 21/07/2024** calculated gestation age 13 weeks 0 days).
- Foetal heart activity seen. Heart rate is 168beats/minutes.
- Foetal movements present.
- Chorionic frondosum (future placenta) is POSTERIOR TOUCHING INTERNAL OS
- Internal OS closed.
- No perigestation bleed seen.
- Fetal spine and both upper and lower limbs visualised
- Gastric bubble seen
- **Nuchal translucency is 1.8mm**
- **Nasal bone visualised**
- **MEASUREMENTS:** -

CRL (Crown Rump Length) ----- 7.09 Cm = 13 weeks 2 day.

BPD [Biparietal Diameter] ----- 2.3 cm = 13 weeks 6 days.

HC [Head circumference] ----- 8.1 cm = 13 weeks 3 DAYS.

FL [Femoral length] ----- 0.9 cm = 13 weeks 2 days.

AC [Abdominal circumference] — 6.6 cm = 13 weeks 2 days

➤ **EDD by LMP** ----- 27/04/2025

➤ **EDD BY USG - 25/04/2025**

➤ **ESTIMATED FETAL WEIGHT - 69 GMS**

➤ **Cervical length is 4.1 cms**

➤ **OPINION:**

13 WEEKS TRIMESTER PREGNANCY