

24/10/24

① ~~Ms.~~ Devika Dewanjah
Age - 20 yrs

Double Marker

DOB - 29/2004

MP - 30/4/2024

Height - 5'3"

Weight - 34 kg..



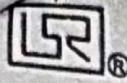

Life Care
SCAN & RESEARCH CENTRE

DIAGNOSTIC CENTRE

Reg. No : D241024/83
NAME : MRS. DEVIKA DEWANGAN
REF. BY. : DR. MANSI GULATI

Om Parasur, Arya Nagar, Durg (C.G.) 491 001
Ph : 0788-2355701, 2355702, No. : 8349999518
E-mail : lr@lifecarescan.com | website : www.lifecarescan.com
Shivnath Complex, Beside Chouhan Estate, Bhillai (C.G.) 490 023
Ph : 0788-4910002, 4910003, No. : 9109178001
E-mail : lsc@lifecarescan.com | website : www.lifecarescan.com
37 Mph, 128 Cardiac CT Scan, 4D USG, DR X-ray, BMD, CBCT, Endoscopy, X-ray Mammography
Free Blood Sample Collection From Home, 24x7 Service



TEST REPORT

AGE: 19 YEARS

Date: 24.10.2024
SEX: F

TYPED BY - AT

Ultrasonography of gravid uterus (Early anomaly/NT scan)

- ❖ Single intrauterine gestational sac seen.
- ❖ Good decidual reaction.
- ❖ Single live fetus is seen.
- ❖ CRL measures 6.21 cm, corresponds to 12 weeks 4 day.
- ❖ Foetal cardiac activity is noted. Heart rate 153 b/min.
- ❖ Placenta : Posterior wall, grade-I.
- ❖ OS closed.
- ❖ Nuchal translucency- 0.6mm.
- ❖ Nasal bone seen (2.2 mm).
- ❖ Ductus venosus flow normal.
- ❖ Both ovaries appear normal in size and echotexture.
- ❖ Cervix appears normal (4.2 cm).
- ❖ No adenexal mass lesion noted.
- ❖ Urinary bladder shows normal uniform wall thickness with smooth inner margin.
- ❖ Right UTA
Pulsatility index - 1.3
- ❖ Left UTA
Pulsatility index - 0.8
- ❖ Mean PI percentile - 1.05
Result - Normal

P.T.O.

Pathological Investigation/Radiological impression are merely opinion and the final diagnosis as they are based on available auto generated/imaging finding. These opinions should be correlated with clinical findings a review of further evaluation may be sought whenever considered appropriate.
Condition of Reporting: It is presumed that the specimen belongs to the patient named in the test request form. 24 hr request may not be performed for following reason: a) Insufficient Specimen quantity & Unacceptable Specimen quality & Informed consent not obtained b) Specimen is not received within 24 hrs of collection c) Specimen received after 24 hrs of collection d) Specimen received after 48 hrs of collection e) Specimen received after 72 hrs of collection f) Specimen received after 96 hrs of collection

Dr. SHRADHHA SAHU
MD, PATHOLOGY

Not Permitted



Life
Care

SCAN & RESEARCH CENTRE
DIAGNOSTIC CENTRE

Exam Date: 24/10/2024 12:47:05



Om Parivar, Arya Nagar, Durg (C.G.) 491 001
Ph : 0788-2355701, 2355702, Mo. : 8349999518
E-mail : lsr@lifecarescan.com | website : www.lifecarescan.com

Shivnath Complex, Beside Chouhan Estate, Bhilai (C.G.) 490 023
Ph : 0788-4910002, 4910003, Mo. : 9109176001
E-mail : lsdbihlai@gmail.com | website : www.lifecarescan.com

37 MRI, 128 CTDIas GT Scan, 4D USG, DR X-ray, BMD, CBCT, Endoscopy, X-ray Mammography
Free Blood Sample Collection From Home, 24x7 Service

NAME : MRS. DEVRA DEWANGAN

TEST REPORT
AGE: 19 YEARS

SEX: F

IMPRESSION:

- ❖ Single intrauterine gestational sac with single live fetus with heart activity seen at the time of examination with gestational age of 12 weeks 4 day.
- ❖ Expected date of delivery by ultrasound: 04.05.2025 +/- 10 days.
- ❖ Measured nuchal translucency (0.6 mm) is 3rd percentile for present CRL.

Suggest:- Follow up anomaly scan at 19-21 weeks. Correlation with biochemical markers.

NOTE:- I declare that while conducting USC, I have neither detected nor disclosed the sex of her fetus to anybody in any manner.

Dr. Girish Verma
M.D., D.M.R.D.
Consultant Radiologist

Dr. Suraj Kabra
MBBS, D.N.B.
Consultant Radiologist

Dr. Abhishek Das
MBBS, MD.
Consultant Radiologist

Dr. Sonal Goyal
MBBS, MD
Consultant Radiologist

These reports are for assisting doctors, physicians in their treatment and not for medico legal purpose and should be related clinically.



Pathological Investigation/Radiological Impression are merely opinion and the final diagnosis as they are based on available auto generated/imaging finding. These opinions should be correlated with clinical findings a review of further evaluation may be sought whenever considered appropriate.

Condition of Report: 1. It is recommended that the confidence between the patient named in the test request form. 2. A test request might not be performed for following reasons: a. Insufficient Specimen quality b. Unacceptable Specimen quality c. Incorrect