TEST REQUISITION FORM (TRF)



SPL CODE :		SPL CG1020 MSP PathLab		Date : 08/11/24				
S.No.	Patient Name in Capital	Age/Sex	Test Code & Test Name	Sample Type	Barcode No.	Sample Collection Date & Time	Ref. Customer	Referral Doctor
1	Mrs CHETANA	35R	Quad Marker screen		A0666731			B. Dalbey M.D
2			Height - 5.3					
3			Weight - 58					
4			LMP - 21/06/24					
5			DOB - 18/07/1989					
			Memo - 799112566					

* Note Attached Clinical Report If Required



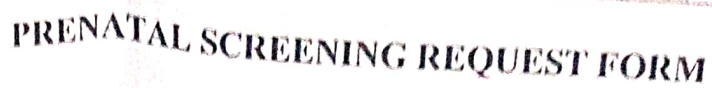

Triple and Quad Marker (14.0-22.6 wks)

Sample collection date :

Date of Birth (Day/Month/Year) : 18/07/2009
Weight (Kg) : 58

L.M.P. (Day/Month/Year) : 21/06/24

Gestational age by ultrasound (Weeks/days) : _____ Date of Ultrasound : __/__/____

Nuchal Translucency(NT) (in mm): _____ CRL (in mm) : _____ BPD : _____

Nasal bone (Present/Absent)

Ultrasound report : First trimester ☐ Second trimester ☒

Sonographer Name : _____

Sonographer Name : _____

Diabetic status : Yes ☐ No ☒

Smoking : Yes ☐ No ☒

No. of Fetuses : Single ☐ Twins ☒

Race : Asian ☐ African ☐ Caucasian ☐ Others ☒

IVF : Yes ☐ No ☐ If Yes, Own Eggs ☐ Donor Eggs ☐

If Donor Eggs, Egg Donor birth date : / /

Previous pregnancies :

With Down Syndrome : Yes ☐ No ☒

With Neural tube Anomaly : Yes ☐ No ☒

Any other Chromosome anomaly : Yes ☐ No ☒

Signature :

Lalmani Diagnostics Sonography Center

Ambience Business Park, G-9, Opp. C.M.D. College, Link Road, Bilaspur (C.G.) Mob. : 7000610751

M.D. Radiodiagnosis
Reg. No. CGMC-1560/2008
Mob. : 9584027929
E-mail : lalmanidiagnostics@gmail.com

NAME : MRS. CHETNA
REF. BY: DR. (MRS.) BAKHSHISH DUBEY

Age/Sex: 35 Y/ F
DATE: 04-Oct-24

ULTRASOUND OBSTETRIC (NF / NB)

A single live foetus seen in uterine cavity with Variable presentation.

BPD 3.01 cm, 15 weeks 4 days.
HC 11.54 cm, 15 weeks 5 days.
AC 8.87 cm, 15 weeks 1 day.
FL 1.56 cm, 14 weeks 5 days.
Placenta Posterior (Lower edge 2.0 cm from Os).
AFI Adequate.
LMP 21.06.2024
F. Wt 111 g (+/- 17 g), LMP Percentile 34 % (approx 3-97 %)
F. HR 140 b/m regular USG Percentile 19 % (approx 3-97 %)

G.Age by LMP 15 weeks 0 day
EDD by LMP 28.03.2025

G.Age by USG 15 weeks 2 days
EDD by USG 26.03.2025

Correct EDD by USG: 26.03.2025

Cervical length – 3.8 cm

FETAL ANATOMY:

HEAD

Cranium, midline flax, choroids/ventricles appeared normal.

NECK

Nuchal fold thickness – 1.5 mm.

FACE

Profile, orbits & lips appeared normal.

Nasal bone seen.

THORAX

Cardiac activity, 4-chamber heart & lungs appeared normal.

ଲାଇମାନି ସୋନୋଗ୍ରାଫି ସେଣ୍ଟର
Lalmani Diagnostics Sonography Center

Ambience Business Park, G-9, Opp. C.M.D. College, Link Road, Bilaspur (C.G.) Mob. : 7000610751

DR. SMITA TIWARI
M.D. Radiodiag.
Reg. No. CGMC-1560
Mob. : 9584027
E-mail : lalmanidiagnostics@gmail.

ABDOMEN

Cord insertion, stomach, kidneys & bladder appeared normal.

SPINE

Vertebrae (longitudinal & axial), overlying skin appeared normal.

EXTREMITIES

4 limbs each with 3 segment appeared normal.

CORD

Umbilical cord is 2 A + 1V

Ductal flow is normal.

No Tricuspid Regurgitation.

PI value of right uterine artery - 0.9

PI value of left uterine artery - 1.5

Mean PI value - 1.3

Maternal: - Mural fibroid of size 6.1 x 4.5 cm seen at lower anterior wall (within ~ 1.0 cm from Os) & another small fibroid of size 1.6 cm seen at lower posterior wall.

Impression:

- a) Single live intra uterine pregnancy MGA of 15 weeks 2 days.
- b) Placenta - Posterior (Lower edge 2.0 cm from Os).
- c) Cervical length - 3.8 cm
- d) Correct EDD by USG: 26.03.2025
- e) Doppler study appears normal.
- f) Maternal: - Mural fibroid of size 6.1 x 4.5 cm seen at lower anterior wall (within ~ 1 cm from Os) & another small fibroid of size 1.6 cm seen at lower posterior wall.

Advice: - Quadruple marker test & Anomaly scan (19-22 weeks).

Disclaimer

All congenital anomalies may not be detected on USG.

I Dr. Smita Tiwari, declare that I have neither detected nor disclosed the sex of her fetus to anybody in any manner.

Thanks for reference.


DR. SMITA TIWARI
MD RADIODIAGNOSIS