



Save Tree
Save Water

PRISHA DIAGNOSTIC CENTRE

NAME	RASHMI
AGE / SEX	22 YR F
DATE	06-11-2024
REFERRED BY	DR. VEENA CHANDRA

EARLY OBSTETRIC SCAN

L.M.P.- 09-08-2024	L.M.P. GA - 12 WEEKS 5 DAYS	L.M.P. EDD - 16-05-2025
	USG GA - 10 WEEKS 4 DAYS	USG EDD - 31-05-2025

A single live fetus with CRL corresponding to 10 weeks and 4 days. Cardiac activity seen. F.H.R - 175 bpm.

No evidence of sac separation . Chorionic reaction good. No evidence of sub chorionic hemorrhage in the present scan.

Cervix measures 3.9 cm . Internal os is closed. Funneling not seen.

ADNEXA : Both the ovaries are well visualized and are normal in size ,shape and echo pattern.

No free fluid in POD.

IMPRESSION:

SINGLE INTRAUTERINE LIVE GESTATIONAL CORRESPONDING TO 10 WEEK AND 4 DAY.

-Suggested scan at 12 weeks for NT/NB

I, Dr. Sameer soni, hereby declare that while conducting ultrasonography / imaging I have neither detected nor disclosed the sex of her foetus to anybody in any manner.

Form F has been obtained and preserved [under proviso to section 4 (3) rule 9 (4) and rule 10 (1A) of pre-conception and Pre-Natal Diagnostic Act, 1994 as amended till date].

r. Priti Soni

MBBS, DMRD

Thanks for Reference

Dr. Sameer Soni

MBBS, DMRD

ग्रोम सिटी के बाजू में, स्टेशन रोड, चाम्पो (छ.ग.) मो. 8103702780

**NATAL SEX
MINATION
T DONE**

गर्भवती स्त्री की सोनोग्राफी करवाने हेतु स्वयं और पति का पहचान पत्र (आधार कार्ड/वोटर आईडी/राशन कार्ड) साथ लाना अनिवार्य है।
ULTRASOUND DIAGNOSIS IS BASED ON APPEARANCE OF GRAY SCALE SHADES, AND IT IS ALSO AFFECTED BY TECHNICAL PITFALLS. HENCE IT IS SUGGESTED TO CORRELATE ULTRASOUND OBSERVATION WITH CLINICAL AND OTHER INVESTIGATIONS TO REACH THE FINAL DIAGNOSIS. NO LEGAL LIABILITY IS ACCEPTED. NOT FOR MEDICO-LEGAL PURPOSE.

PRISHA DIAGNOSTIC CENTRE

Page 1 of 1

0000000000 PRISHA DIAGNOSTIC CENTRE 001-74-44444444, Trivandrum, Kerala, India. TEL: 011-11-11-11 PM 0011-11-11-11 PM



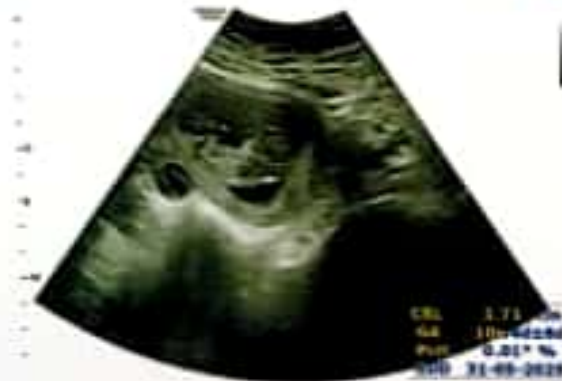

0000000000 PRISHA DIAGNOSTIC CENTRE 001-74-44444444, Trivandrum, Kerala, India. TEL: 011-11-11-11 PM 0011-11-11-11 PM



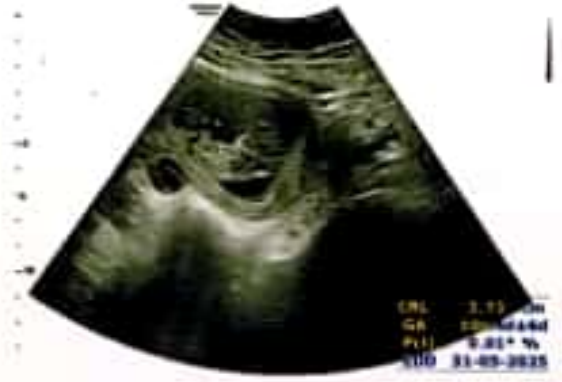

Name	XXXXXX	SP	001-11-11-11-11 PM	Scan Date	0011-11-11-11 PM
Gender	Female				
Address	PRISHA DIAGNOSTIC CENTRE				

(OB)

LMP 00-00-2022	ESTD LMP 10-00-2022	STILL LMP 10-00-2022
SAB LMP 10-00-2022	GA 11w 4d 2d 6d	ABDO LMP 10-00-2022
Fetal Weight 3.45	0	0
CR	0.11	0.11

0000000000 PRISHA DIAGNOSTIC CENTRE 001-74-44444444, Trivandrum, Kerala, India. TEL: 011-11-11-11 PM 0011-11-11-11 PM



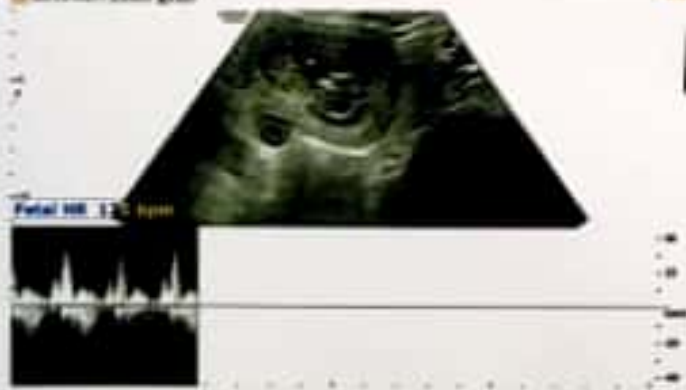

0000000000 PRISHA DIAGNOSTIC CENTRE 001-74-44444444, Trivandrum, Kerala, India. TEL: 011-11-11-11 PM 0011-11-11-11 PM



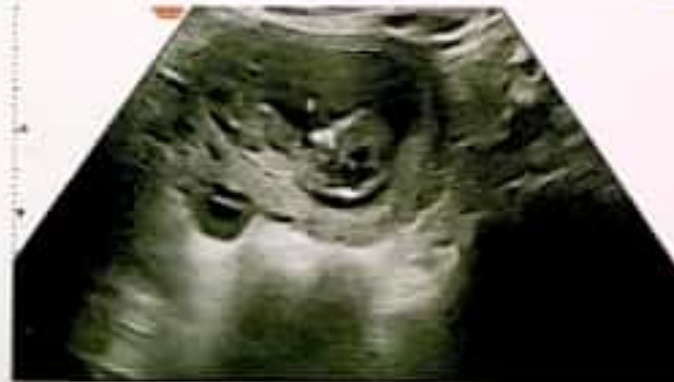

0000000000 PRISHA DIAGNOSTIC CENTRE 001-74-44444444, Trivandrum, Kerala, India. TEL: 011-11-11-11 PM 0011-11-11-11 PM



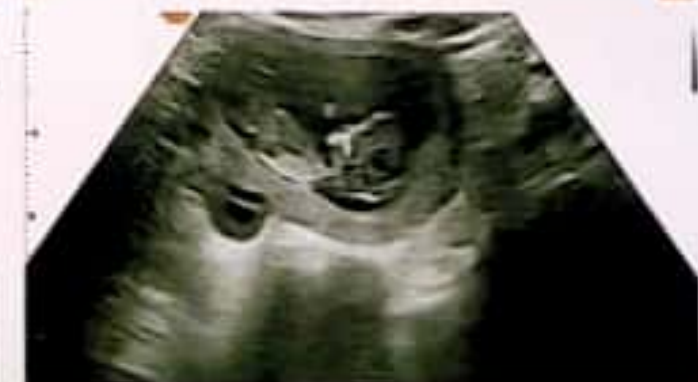

Patient Name: Mrs. Rashmi

Age/Gender: 22/F Height: _____ Weight: _____

Phone No.: _____

Email ID: _____

Address: Dadi Sati

Referring Doctor: Dr. H. K. Jaiswal

Client Code: _____

Collection Date: 11/11/2024

Collection Time: 11:00 AM

Collected by: Jaiswal

CBC: ☐ CRP: ☐ Creatinine: ☐ HbA1c: ☐ FBS/PPBS/RBS: ☐ Prolactin: ☐ Testosterone: ☐
IHC Marker: ☐ LFT: ☐ RFT: ☐ TFT: ☐ ESR: ☐ VIT D: ☐ VIT B12: ☐
Urine routine: ☐ SGOT/SGPT: ☐ TSH: ☐ Electrolyte: ☐ Lipid: ☐ Calcium: ☐ Uric Acid: ☐

Blood Tests:

Dual marker
A16'3 S246
NT -
NB -

Histopathological Tests:

Weight - 43 kg
Height - 4 feet 8 inch
Pet & fast
dob - 22/2/2003

Any other tests: _____

NT →

Specimen Type

Blood: Plain ☐ EDTA ☐ Fluoride ☐ Citrate ☐ Heparin ☐ Sputum: ☐ Urine: ☐

Histopathology: ☐ S ☐ M ☐ L ☐ XL ☐ IHC ☐ Cytopathology: _____

Formalin fixation time: _____ Specimen removal time: _____

Essential Clinical Information

Provisional Diagnosis: _____

H/O - Medical illness: _____

Medication details: _____

Seropositive: Yes ☐ No ☐ LMP: _____ 24 hrs Urine volume: _____

Any other information / Radiological findings: _____

Sign of Requisitioner / patient:
Date: _____

Sign of Receiver:
Date & Time: _____

PRISHA DIAGNOSTIC CENTRE

Save Tree
Save Water

NAME	RASHMI
AGE / SEX	22 YR F
DATE	06-11-2024
REFERRED BY	DR. VEENA CHANDRA

EARLY OBSTETRIC SCAN

L.M.P.- 09-08-2024	L.M.P. GA - 12 WEEKS 5 DAYS	L.M.P. EDD - 16-05-2025
	USG GA - 10 WEEKS 4 DAYS	USG EDD - 31-05-2025

A single live fetus with CRL corresponding to 10 weeks and 4 days. Cardiac activity seen. F.H.R - 175 bpm.

No evidence of sac separation. Chorionic reaction good. No evidence of sub chorionic hemorrhage in the present scan.

Cervix measures 3.9 cm. Internal os is closed. Funneling not seen.

ADNEXA : Both the ovaries are well visualized and are normal in size, shape and echo pattern.

No free fluid in POD.

IMPRESSION:

SINGLE INTRAUTERINE LIVE GESTATIONAL CORRESPONDING TO 10 WEEK AND 4 DAY.

-Suggested scan at 12 weeks for NT/NB

I, Dr. Sameer soni, hereby declare that while conducting ultrasonography / Imaging I have neither detected nor disclosed the sex of her foetus to anybody in any manner.

Form F has been obtained and preserved (under proviso to section 4 (3) rule 9 (4) and rule 10 (1A) of pre-conception and Pre-Natal Diagnostic Act, 1994 as amended till date).

Dr. Priti Soni
MBBS, DMRD

Thanks for Reference

Dr. Sameer So
MBBS, DM

ग्राम बिटी के बाजू में, स्टेशन रोड, चाम्पा (छ.ग.) मो. 8103702780

गर्भवती स्त्री की सोनायाफी करवाने हेतु स्वयं और पति का पहचान पत्र (आधार कार्ड/वोटर आईडी/राशन कार्ड) साथ लाया 3
DIAGNOSIS IS BASED ON APPEARANCE OF GRAY SCALE SHADES, AND IT IS ALSO AFFECTED BY T
TO ULTRASOUND OBSERVATION WITH CLINICAL AND OTHER INVI
ACCEPTED NOT FOR MEDICO-LEGAL PURPOSE



Save Tree
Save Water

PRISHA DIAGNOSTIC CENTRE

NAME	RASHMI
AGE / SEX	22 YR F
DATE	06-11-2024
REFERRED BY	DR. VEENA CHANDRA

EARLY OBSTETRIC SCAN

L.M.P. - 09-08-2024	L.M.P. GA - 12 WEEKS 5 DAYS	L.M.P. EDD - 16-05-2025
	USG GA - 10 WEEKS 4 DAYS	USG EDD - 31-05-2025

A single live fetus with CRL corresponding to 10 weeks and 4 days. Cardiac activity seen. F.H.R - 175 bpm.

No evidence of sac separation. Chorionic reaction good. No evidence of sub chorionic hemorrhage in the present scan.

Cervix measures 3.9 cm. Internal os is closed. Funneling not seen.

ADNEXA : Both the ovaries are well visualized and are normal in size, shape and echo pattern.

No free fluid in POD.

IMPRESSION:

SINGLE INTRAUTERINE LIVE GESTATIONAL CORRESPONDING TO 10 WEEK AND 4 DAY.

-Suggested scan at 12 weeks for NT/NB

I, Dr. Sameer soni, hereby declare that while conducting ultrasonography / imaging I have neither detected nor disclosed the sex of her foetus to anybody in any manner.

Form F has been obtained and preserved [under proviso to section 4 (3) rule 9 (4) and rule 10 (1A) of pre-conception and Pre-Natal Diagnostic Act, 1994 as amended till date].

Dr. Priti Soni

MBBS, DMRD

Thanks for Reference

Dr. Sameer Soni

MBBS, DMRD

ओम सिटी के बाजू में, स्टेशन रोड, चाम्पा (छ.ग.) मो. 8103702780

NATAL SEX
MINATION
OT DONE

गर्भवती स्त्री की सोनोग्राफी करवाने हेतु स्वयं और पति का पहचान पत्र (आधार कार्ड/वोटर आईडी/राशन कार्ड) साथ लाना अनिवार्य है।
ULTRASOUND DIAGNOSIS IS BASED ON APPEARANCE OF GRAY SCALE SHADES, AND IT IS ALSO AFFECTED BY PITFALLS HENCE IT IS SUGGESTED TO CO-RELATE ULTRASOUND OBSERVATION WITH CLINICAL AND OTHER FINDINGS TO REACH THE FINAL DIAGNOSIS. NO LEGAL LIABILITY IS ACCEPTED. NOT FOR MEDICO-LEGAL PURPOSE.