

19/11/24

① Mus - Kajal Kashyap

Age - 24 y 1 f

Double Marker

DOB - 1/3/1995

LMP - 5/8/2024

Height - 5'3"

Weight - 54.0 Kg.



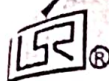

Life Care

SCAN & RESEARCH CENTRE
DIAGNOSTIC CENTRE

Om Parkar, Arya Nagar, Durg (C.G.) 491 001
Ph : 0788-2355701, 2355702, Mo. : 8349999518
E-mail : lsr@lifecarescan.com | website : www.lifecarescan.com

Shivnath Complex, Beside Chouhan Estate, Bhillal (C.G.) 490 023
Ph : 0788-4910002, 4910003, Mo. : 9109176001
E-mail : lsdhllal@gmail.com | website : www.lifecarescan.com

3T MRI, 128 Cardiac CT Scan, 4D USG, DR Xray, BMD, CBCT, Endoscopy, X-ray Mammography
Free Blood Sample Collection From Home, 24x7 Service



Reg. No : D191124/54
NAME : MRS. KAJAL KASHYAP

REF. BY. : DR. MANSI GULATI

TEST REPORT

AGE: 27 YEARS

Date: 19.11.2024

SEX: F

TYPED BY - SUNIL VERMA

Ultrasonography of gravid uterus (Early anomaly/NT scan)

--Suboptimal scan due to maternal excessive anterior abdominal wall fat.
--LMP is mistaken

- ❖ Single intrauterine gestational sac seen.
- ❖ Good decidual reaction.
- ❖ Single live fetus is seen.
- ❖ CRL measures 7.06 cm, corresponds to 13 weeks 2 days.
- ❖ Foetal cardiac activity is noted. Heart rate 149 b/min.
- ❖ Placenta: Anterior wall, grade-0.
- ❖ OS closed.
- ❖ Nuchal translucency- 1.4 mm.
- ❖ Nasal bone (2.7 mm) seen.
- ❖ Ductus venosus flow normal.
- ❖ Both ovaries appear normal in size and echotexture.
- ❖ Cervix (3.4 cm) appears normal.
- ❖ No adenexal mass lesion noted.
- ❖ Urinary bladder shows normal uniform wall thickness with smooth inner margin.
- ❖ Right UTA
Pulsatility index - 0.6
- ❖ Left UTA
Pulsatility index - 0.7
- ❖ Mean PI percentile Result - 0.65
Normal

P.T.O.



**Life
Care**

**SCAN & RESEARCH CENTRE
DIAGNOSTIC CENTRE**

Om Parkar, Arya Nagar, Durg (C.G.) 491 001
Ph : 0788-2355701, 2355702, Mo : 8349999518
E-mail : lsr@lifecarescan.com | website : www.lifecarescan.com
Shivnath Complex, Beside Chouhan Estate, Bhillal (C.G.) 490 023
Ph : 0788-4910002, 4910003, Mo : 9109176001
E-mail : lsdbhila@gmail.com | website : www.lifecarescan.com
3T MRI, 128 Cardiac CT Scan, 4D USG, DR Xray, BMD, CBCT, Endoscopy, X-ray Mammography
Free Blood Sample Collection From Home, 24x7 Service



TEST REPORT

NAME : MRS. RAJAL KASHYAP

AGE: 27 YEARS

SEX: F

IMPRESSION:

- ❖ Single intrauterine gestational sac with single live fetus with heart activity seen at the time of examination with gestational age of 13 weeks 2 days.
- ❖ Expected date of delivery by ultrasound: 25.05.2025 +/- 10 days.
- ❖ Measured nuchal translucency (1.4 mm) is 22th percentile for present CRL.
- ❖ According to last scan EDD present scan shows normal internal growth.

Suggest:- Follow up anomaly scan at 19-21 weeks. Correlation with biochemical markers.

Note :- I declare that while conducting USG, I have neither detected nor disclosed the sex of her fetus to anybody in any manner.

Dr. Girish Verma
M.D., D.M.R.D.
Consultant Radiologist

Dr. Suraj Kabra
MBBS, D.N.B.
Consultant Radiologist

Dr. Abhishek Das
MBBS, MD.
Consultant Radiologist

Dr. Sonal Goyal
MBBS, MD
Consultant Radiologist

These reports are for assisting doctors, physicians in their treatment and not for medico legal purpose and should be related clinically.