

25/11/24

① Mrs. Nishtha Soni

Age - 23 Y/F

Double Marker

DOB - 25/6/2001

LMP - 28/8/2024

Height - 5'3"

Weight - 74.5 Kg



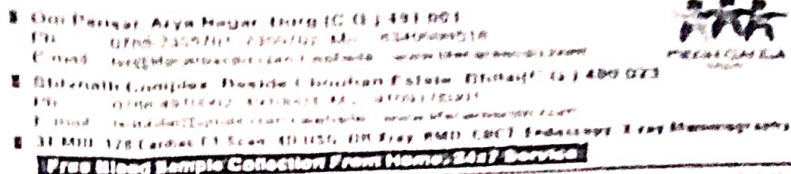

TEST REPORT

AGE: 23 YEARS

TYPED BY - IX

- ❖ Single Intrauterine gestational sac seen.
- ❖ Good decidual reaction.
- ❖ Single live fetus is seen.
- ❖ CRL measures 5.45 cm, corresponds to 12 weeks 0 day.
- ❖ Foetal cardiac activity is noted. Heart rate 148 b/min.
- ❖ Placenta : Posterior wall, High type, grade-0.
- ❖ OS closed.
- ❖ Nuchal translucency- 1.3 mm.
- ❖ Nasal bone seen. (2.3 mm)
- ❖ Ductus venosus flow normal.
- ❖ Both ovaries appear normal in size and echotexture.
- ❖ Cervix (3.3 cm) appears normal.
- ❖ No adenexal mass lesion noted.
- ❖ Urinary bladder shows normal uniform wall thickness with smooth inner margin.

❖ Right UTA		
Pulsatility index -	1.4	
❖ Left UTA		
Pulsatility index -	1.4	
❖ Mean PI percentile	-	1.4
Result	-	Normal

P.T.O.

...theoretical considerations. Theoretical considerations are strongly related to and thus feed back into the way they are tested and should be seen as generative of emerging findings. These operations should be institutionalized.



Life Care

SCAN & RESEARCH CENTRE
DIAGNOSTIC CENTRE

■ Om Parkar, Arya Nagar, Durg (C.G.) 491 001
Ph: 0788 2355701, 2355702 Mo: 8340099518
E-mail: life@lifecarescan.com website: www.lifecarescan.com
■ Shivnath Complex, Hesida Choubhan Estate, Bhilai (C.G.) 490 023
Ph: 0788 4910602, 4910603 Mo: 9409176001
E-mail: shivnath@lifecarescan.com website: www.lifecarescan.com
■ 3T MRI, 128 Cardiac CT Scan, 4D USG, DR X-ray, BMD, CBCT, Endoscopy, X-ray Mammography
Free Blood Sample Collection From Home, 24x7 Service



TEST REPORT

NAME : MRS. NISITHA SONI

AGE: 23 YEARS

SEX: F

IMPRESSION:

- ❖ Single Intrauterine gestational sac with single live fetus with heart activity seen at the time of examination with gestational age of 12 weeks 0 day.
- ❖ Expected date of delivery by ultrasound: 09.06.2025 +/- 10 days.
- ❖ Measured nuchal translucency (1.3 mm) is 34th percentile for present CRL.

Suggest:- Follow up anomaly scan at 19-21 weeks. Correlation with biochemical markers.

NOTE :- I Declare that while conducting USG, I have neither detected nor disclosed the sex of her fetus to anybody in any manner.


Dr. Girish Verma
M.D., D.M.R.D.
Consultant Radiologist

Dr. Suraj Kabra
MBBS, D.N.B.
Consultant Radiologist

Dr. Abhishek Das
MBBS, MD.
Consultant Radiologist

Dr. Sonal Goyal
MBBS, MD
Consultant Radiologist

These reports are for assisting doctors, physicians in their treatment and not for medico legal purpose and should be related clinically.

Impression/Recommendation are merely opinion and the final diagnosis as they are based on available and generated/imaging finding. These opinions should be taken as advisory. Further evaluation may be sought whenever considered appropriate.
The report is generated based on the information provided by the patient and the test request form. If any additional information is required, it will be provided to the patient. The report is generated based on the information provided by the patient and the test request form. If any additional information is required, it will be provided to the patient. The report is generated based on the information provided by the patient and the test request form. If any additional information is required, it will be provided to the patient.