# TEST REQUISITION FORM (TRF)

NABL MC-3633

SagePath® Excellence in Health Care

**Patient Details** (PLEAE FILL IN CAPITAL LETTERS ONLY) :

Name : Seema Shinde

Age : 39 Yrs : ___ Months ___ Days

Sex : Male ☐ Female ☐ Date of Birth : ☐☐ ☐☐ ☐☐☐☐

Ph : _____ 26/04/1986

**Client Details :**

SPP Code _____

Customer Name _____

Customer Contact No _____

Ref Doctor Name _____

Ref Doctor Contact No _____

**Specimen Details:**

| Sample Collection date : / Sample Collection Time : AM / PM | Specimen Temperature : | Sent | Frozen (<-20°C) ☐ | Refrigerator (2-8°C) ☐ | Ambient(18-22°C) ☐ |
|---|---|---|---|---|---|
| | | Received | Frozen (<-20°C) ☐ | Refrigerator(2-8°C) ☐ | Ambient (18-22°C) ☐ |

| Test Name / Test Code | Sample Type | SPL Barcode No |
|---|---|---|
| (1) double marker | | |
| Weight 53 | | |
| Date of Birth 26/04/1986 | | |

Clinical History: Sonography रिपोर्ट Whats App या सेव्ह केला आहे.

No. of Samples Received:

Received by:

Note: Attach duly filled respective forms viz. Maternal Screening form(for Dual, Triple & Quad markers), HIV consent form, Karyotyping History form, IHC form,HLA Typing form along with TRF.

# Matrutwa Maternity Home & Hospital

Plot No. 56 Ulkanagari Omkareshwar Chowk Aurangabad

*Patient ID:0000000807*

## OB Report

| | | |
|---|---|---|
| Name:seema shinde | Age:38 | Height:0 |
| Weight:0 | Patient ID:0000000807 | One Fetus |
| LMP:23-Aug-24 | GA:13W5D | EDD:30-May-25 |

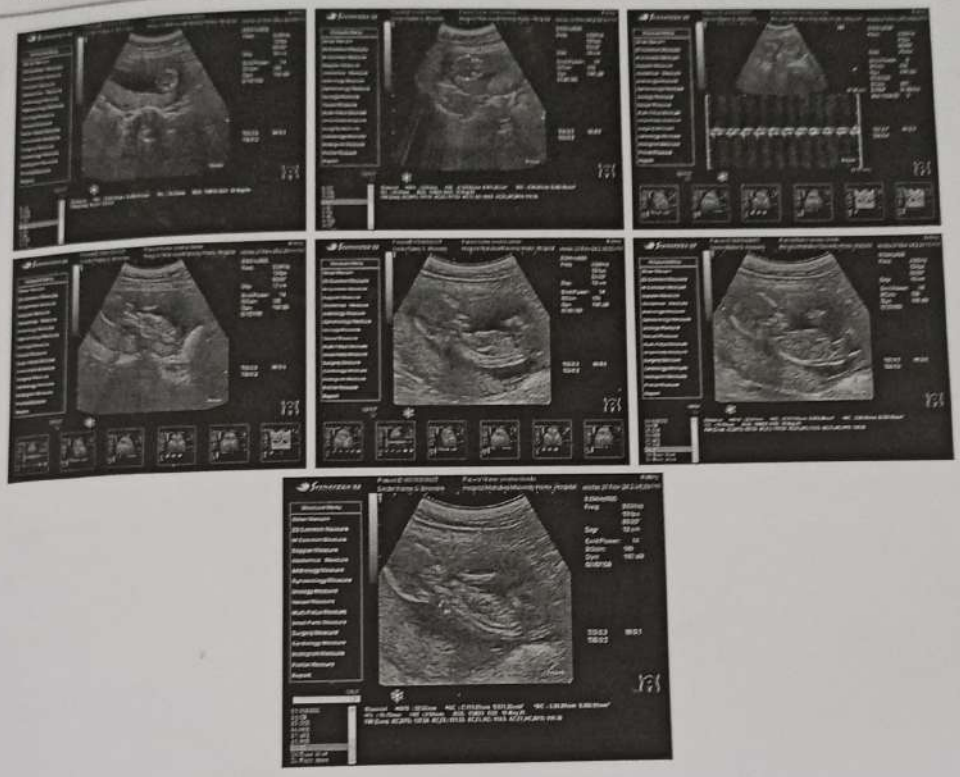

## Measurements

| Items | Values(mm) | GA | EDD |
|---|---|---|---|
| BPD (Hadlock) | 32.07 | 16W00D±08D | 14-May-25 |
| HC (Hadlock) | 111.89 | 15W02D±08D | 19-May-25 |
| AC (AC(HADLOCK)) | 94.29 | 15W04D±11D | 17-May-25 |
| FL (Hadlock) | 15.73 | 14W05D±09D | 23-May-25 |

## Calculations

| Items | EFW(Gms) |
|---|---|
| AC, BPD | 137.04 |
| AC, FL | 111.53 |
| AC, FL, HC | 114.51 |
| AC, FL, HC, BPD | 116.37 |

| Items | Ratios(%) |
|---|---|
| FL/AC | 0.17 |
| FL/BPD | 0.49 |
| HC/AC | 1.19 |


US Picked & Impressions

Obstetric Ultrasonography Report

- Single live intrauterine gestation seen in changing lie & Presentation.
- Foetal cardiac activity & somatic movements well appreciated.
- Placenta post with grade 0 Maturity .
- Liquor adequate.
- Stomach bubble seen & Foetal UB well distended.
- Cervical length 3.6 cm.Internal OS Closed. NT = 2.3 mm . no TR

IMPRESSION :- Single Live Intrauterine fetus of A.G.A. 14 weeks 2 days in changing lie & presentation.

Note : -
While doing ultrasonography on the above patient I have neither detected the sex of her fetus nor disclossed the same to any body in any manner.
All congenital anomalies are not possible to detect by sonography.
Advice anamoly scan by Radiologist between 18-20 weeks.

*ReferralDoctor:Self*

*Reported by Dr.:Swati Sandeep Bhaware*
*MBBS.MS(OBGY) Reg. No. 2008082918*
27-Nov-24