



FOCUS
DIAGNOSTICS

Center For Excellence In Fetal Imaging

Dr. Santosh Shahare

MBBS, MD Radiology
Reg. No. 2007/09/3414

Advanced Course in Fetal Radiology
& Genetics (ACFRG) Fellow

Name: Neelam Jadhav

Referred By: Dr Madhuri Roy

Age: 41 years

Date: 04.12.2024

Obstetric Ultrasound

Method
Pregnancy

Transabdominal ultrasound examination on GE Voluson E8 equipment. Good view.
Singleton pregnancy. Single live fetus seen.

Dating

LMP	10.09.2024
Gestational Age	12 w 1 days
EDD	17.06.2025
Correctly assigned EDD	

General
Evaluation

Amniotic fluid: Normal amount. Cardiac activity: Present.

Placenta: Fundo body **anterior**. Grade: Zero.

Umbilical cord: Three vessels seen.

Cervical length: >4 cm

Parameter	in mm
CRL	56.6 Hadlock
NT	1.1
FHR (in bpm) : 159	

Anatomy

The following structures were visualized in the fetus.

Neck. Heart. Abdominal wall. Spine. Urinary bladder. Stomach. Four limbs.
Nasal bone is seen.

Mid line falx . Lateral ventricles seen with normal choroid plexus. No cyst seen.

Four chamber heart view seen; no evidence of tricuspid regurgitation.

Ductus venosus waveform appears normal.

Uterine artery mean PI normal.

Anterior subserosal fibroid seen measuring 50 x 33 mm.

Impression: Single live intrauterine foetus of 12 wks 2 day.
No obvious anomaly detected.

Follow up : Anomaly scan at 18 - 20 weeks.

Declaration note: I have neither detected nor disclosed the sex of her fetus to anybody in any manner.



Dr. Santosh Shahare, MD

14-12-13
 15cm / 18.75in
 177
 14-12-13
 15cm / 18.75in
 177
 14-12-13
 15cm / 18.75in
 177

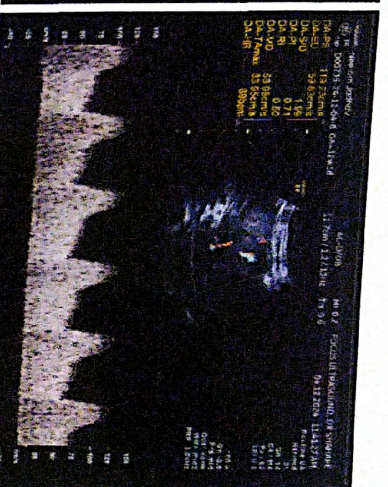

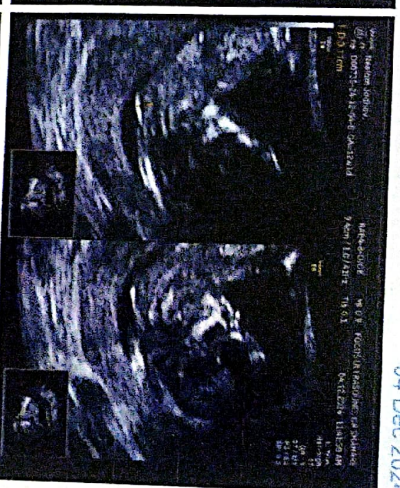

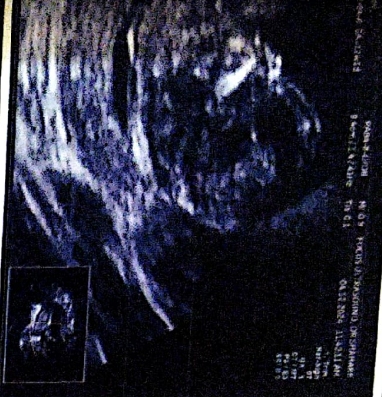

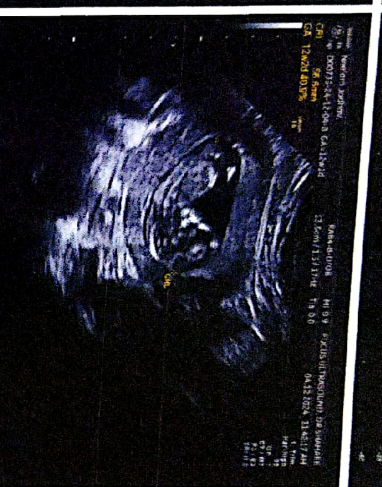

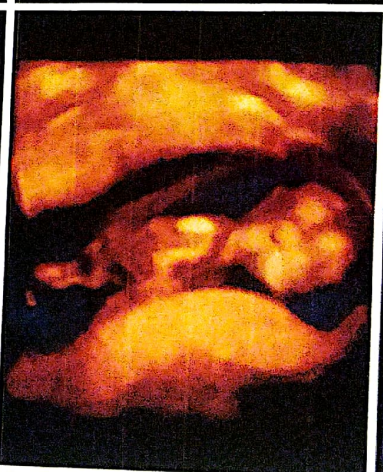

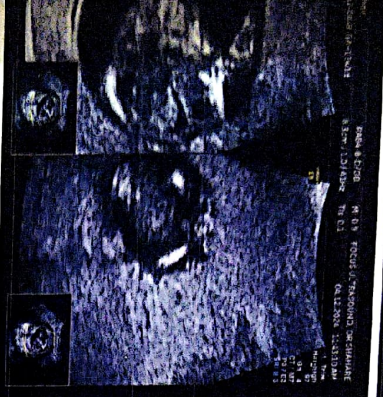

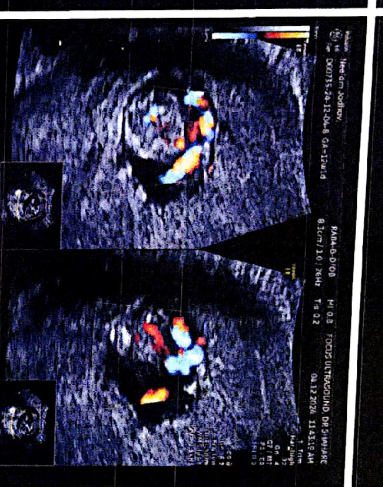

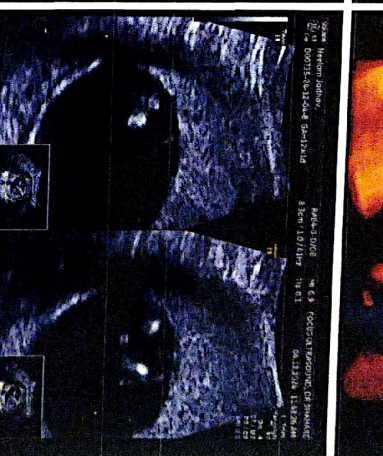

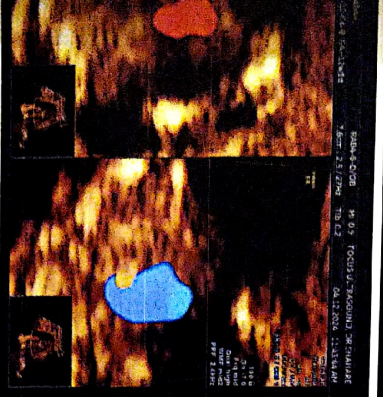

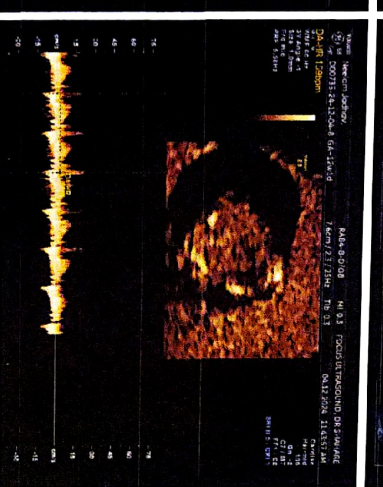

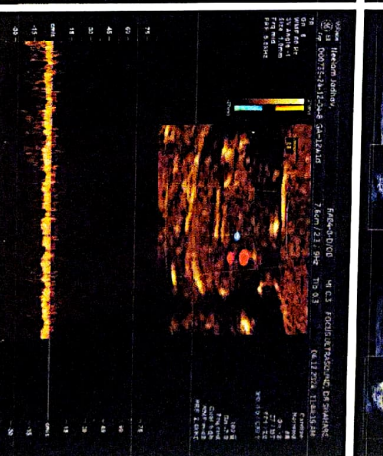

[illegible]