Patient ID: 2024110085
Name: Mr. ASHISH WAGHMARE
Age: 38 Y
Gender: M
Date: 27-Nov-2024

Ref By: DR MAHESH KUDALE
Study: COLONOSCOPY
Examined By: Dr. Manoj Kolhe
MBBS, DNB (Med), DrNB (GASTRO)



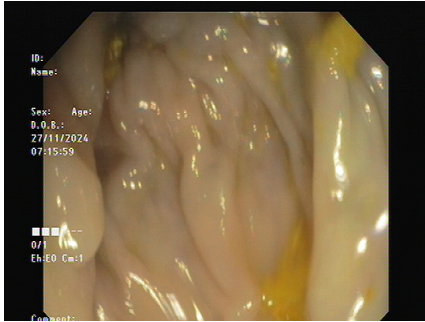

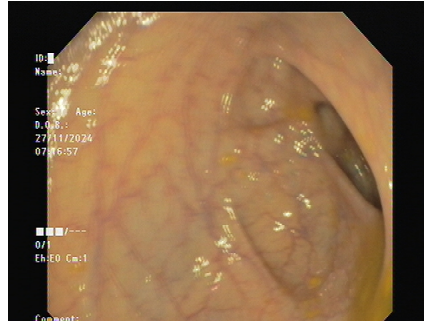

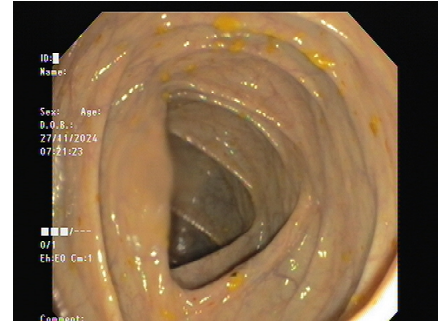

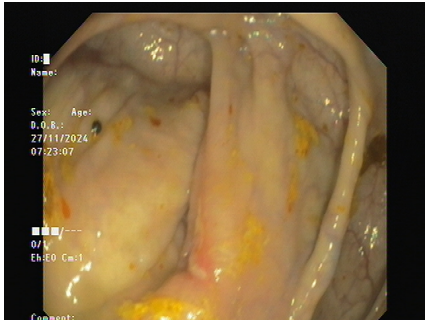

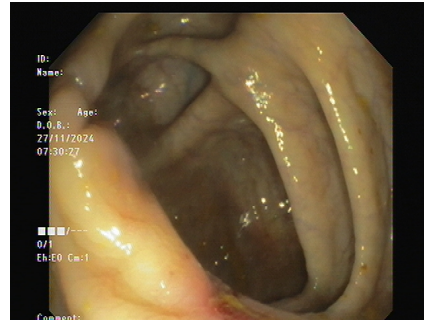

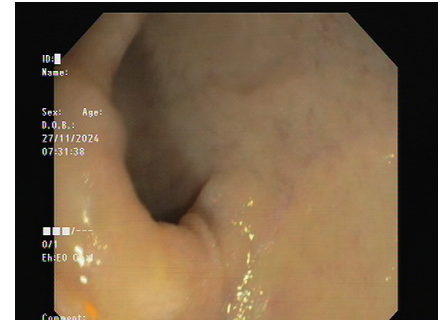

COLONOSCOPY

BOSTON BOWEL PREPARATION SCALE :POOR

SEEN UPTO TERMINAL ILEUM

RECTUM: NORMAL

SIGMOID COLON : NORMAL

DESCENDING COLON : NORMAL

TRANSVERSE COLON : NORMAL

ASCENDING COLON : NORMAL

CAECUM AND IC VALVE : DEEP ULCER SEEN OVER IC VALVE, BIOPSY TAKEN

ILEUM : NORMAL

IMPRESSION:COLONIC ULCER ? INFECTIVE

Dr. Manoj Kolhe
MBBS, DNB (Med), DrNB (GASTRO)