

8220666-24-12-07-6

MANISHA INDRAJIT GANGWAL

Exam Date 07.12.2024 4:16:09 PM





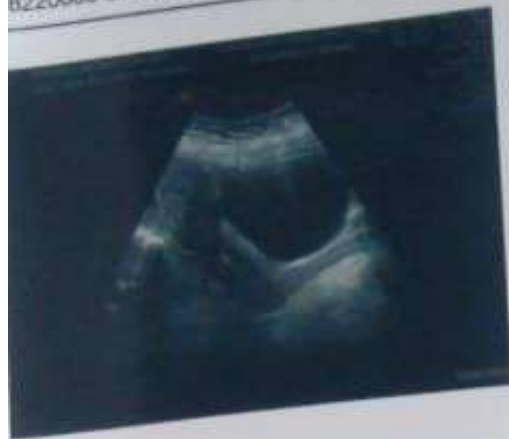

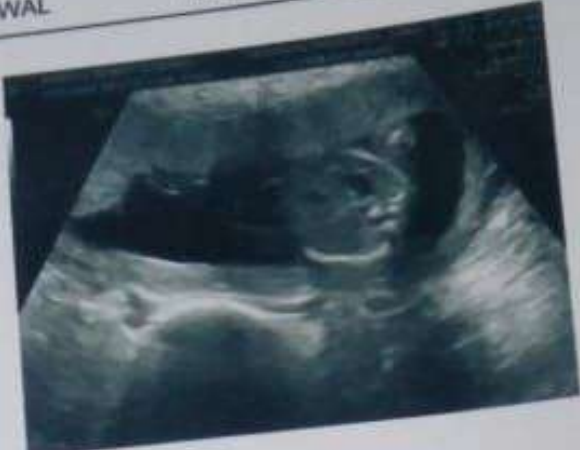

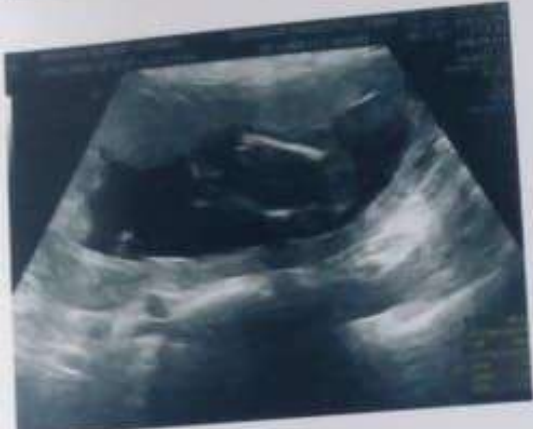

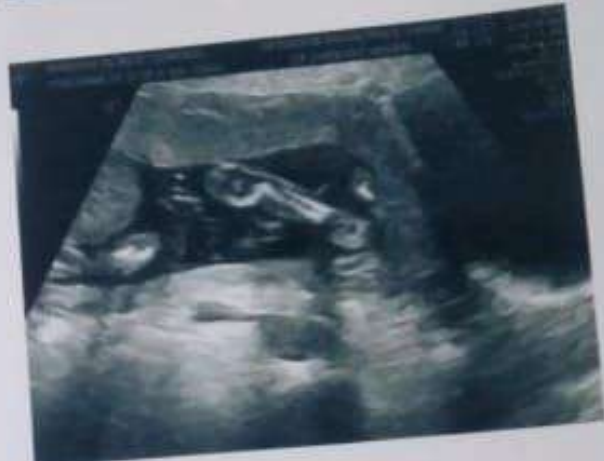

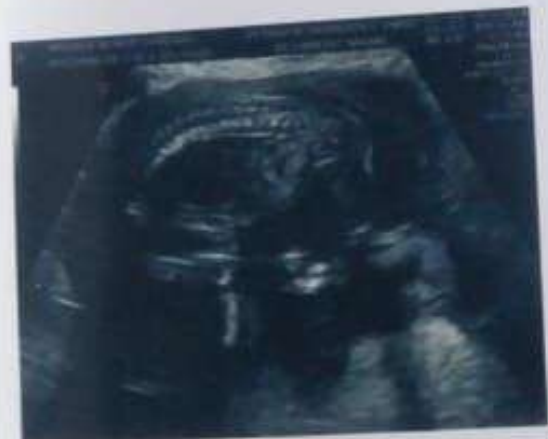

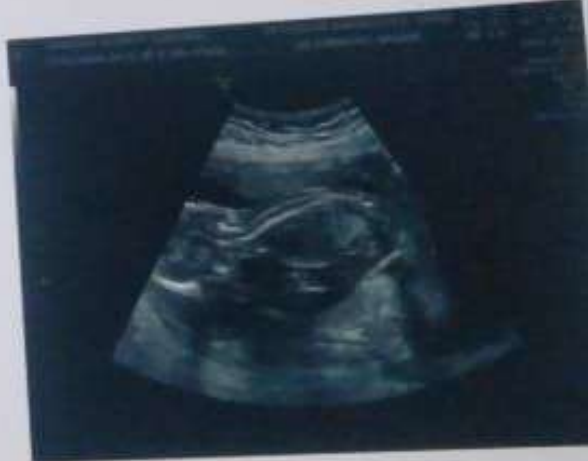

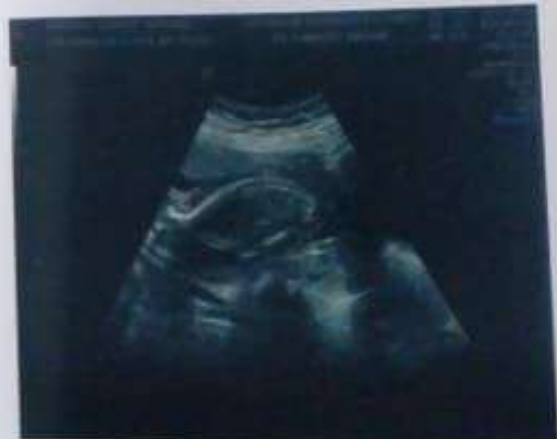

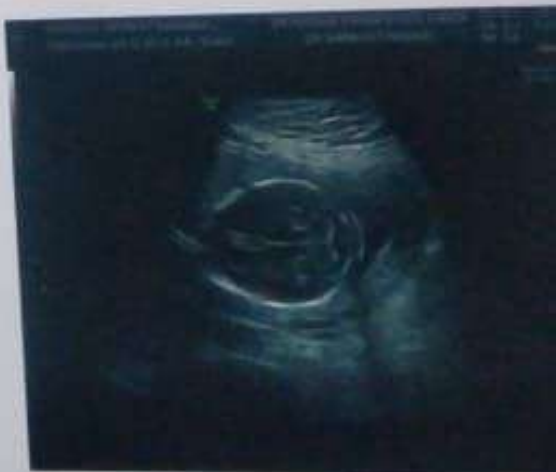

**Dr. Nagare
Diagnostics**

- ▶ 3D-4D Ultrasound
- ▶ Color Doppler
- ▶ Pathology

Dr. Shrikant Nagare
MBBS, DNB Radiodiagnosis
Reg No. 2006/01/0152

Shop No. 1, Upper Ground Floor, A Building, Bhansali Square, Shirdi
81121 91121 02423-221121 drnagarediagnostics@gmail.com

Patient Name: MRS. MANISHA INDRAJIT GANGAWAL	Date: 07 Dec 2024
Ref Phy: Dr. SANTOSH GONDKAR SIR	Age/Sex: 32 YEARS/F

OBSTETRIC SONOGRAPHY

Dating	LMP	GA	EDD
By LMP	10 Aug 2024	17w0d	17 May 2025
By USG		17w3d	14 May 2025
AGREED DATING IS (BASED ON LMP)			

A B-mode real-time obstetric scan was performed trans-abdominally.

FETUS SURVEY

There is a single intrauterine fetus. The fetus shows spontaneous movements and heartbeat.

The presentation is **Variable**.

The placenta is **Anterior** and of **Grade I** maturity.

The liquor is inadequate. Amniotic fluid index = 10cm. **Oligohydramnios**.

The cervix measures 4.4 cm in length. Internal OS is closed.

Fetal heart rate = 150 bpm.

BIOMETRY: - The fetal growth parameters are as follow :

	Measurement	Weeks Days	Percentile	Line Chart
BPD	37.1 mm	17w2d	65.5 Percent	+
HC	134.7 mm	17w3d	62.2 Percent	+
AC	114.3 mm	17w2d	57.2 Percent	+
FL	24.9 mm	17w4d	66 Percent	+
Fetal Weight	192 + Grams.	17w2d	67.5 Percent	+

RATIOS:

FL/AC	21.78 Percent	HC/AC	1.23
-------	---------------	-------	------

No obvious gross fetal anomaly is noticed in this examination.



**Dr. Nagare
Diagnostics**

- 3D-4D Ultrasound
- Color Doppler
- Pathology

Shop No. 1, Upper Ground Floor, A Building, Bhansali Square, Shirdi
81121 91121 02423-221121 drnagarediagnostics@gmail.com

Dr. Shrikant Nagare
MBBS, DNB Radiodiagnosis
Reg. No. 2006/01/0152

Patient Name: MRS. MANISHA INDRAJIT GANGAWAL	Date: 07 Dec 2024
Ref Phy: Dr. SANTOSH GONDKAR SIR	Age/Sex: 32 YEARS/F

SCREENING UTERINE ARTERY DOPPLER STUDY

Vessels	S/D	RI	PI	Remarks
Right Uterine Artery	3.58	0.72	1.45	Normal
Left Uterine Artery	2.91	0.66	1.24	Normal
Mean PI			1.34	Normal

IMPRESSION: -

- Single live intra uterine gestation of 17w3d gestational age.
- Presentation - Variable.
- Placenta is Anterior.
- Amniotic fluid index = 10 cm. Oligohydramnios.

Suggested follow up USG and Doppler monitoring

I, Dr. Shrikant Nagare declare that while conducting ultrasonography on this patient, I have neither detected nor disclosed the sex of her fetus to anybody in any manner.

Dr Shrikant Nagare
MBBS, DNB (Radiology)
Reg. MMC- 2006/01/0152