

18/12/24

① Mrs. Nandini Netam

Age - 34 y/f

Double Marker

DOB - 27/3/1993

LMP - 26/9/2024

Height - 4'9"

Weight - 45 kg



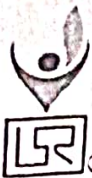

Life Care

SCAN & RESEARCH CENTRE
DIAGNOSTIC CENTRE

Om Parkar, Arya Nagar, Durg (C.G.) 491 001
Ph : 0788 2355701, 2355702, Mo : 9119999518
E-mail : lsr@lifecarescan.com | website : www.lifecarescan.com
Shlynath Complex, Beside Chouhan Estate, Dhillai (C.G.) 490 023
Ph : 0788-4910002, 4910003, Mo : 9109176001
E-mail : lsdhillai@gmail.com | website : www.lifecarescan.com
3T MRI, 128 Cardiac CT Scan, 4D USQ, DR Xray, BMD, CBC, Endoscopy, X-ray Mammography
Free Blood Sample Collection From Home/24x7 Service



Reg. No : D181224/33
NAME: MRS. NANDINI NETAM

REF. BY.: DR. MANSI GULATI

TEST REPORT

AGE: 31 YEARS

Date: 18.12.2024

SEX: F

TYPED BY - ASHISH TIWARI

ULTRASONOGRAPHY OF GRAVID UTERUS (NT SCAN)

- ❖ Single live intrauterine fetus with changing lie & unstable presentation is seen at the time of examination.
- ❖ CRL measures 6.57 cm corresponds to 12 weeks 6 day.
- ❖ Foetal cardiac activity is noted. Foetal heart rate 161 b/min.
- ❖ Nuchal translucency- 1.8 mm.
- ❖ Intra-cranial translucency- 2.5 mm.
- ❖ Nasal bone (2.6 mm), Tricuspid flow: within normal limits.
- ❖ Ductus venosus flow is normal.
- ❖ Placenta: Anterior wall, mid and lower uterine segment extending upto internal os. Grade-0 maturity.
- ❖ OS closed.
- ❖ Both ovaries appear normal in size and echotexture.
- ❖ Minimal subchorionic collection is seen, measuring 10 x 5 mm
- ❖ Urinary bladder shows normal uniform wall thickness with smooth inner margin.
- ❖ Right UTA
 - Pulsatility index - 1.7
- ❖ Left UTA
 - Pulsatility index - 2.3
 - Mean PI percentile - 2.0
 - Result - Normal

P.T.O.



**Life
Care**

**SCAN & RESEARCH CENTRE
DIAGNOSTIC CENTRE**

Om Parisar, Arya Nagar, Durg (C.G.) 491 001
Ph 0788-2355701, 2355702, Mo 8349999518
E-mail : Isr@lifecarescan.com | website : www.lifecarescan.com
Shivnath Complex, Beside Chouhan Estate, Bhillal (C.G.) 490 023
Ph 0788-4910002, 4910003 Mo 9109176001
E-mail : isdbhillal@gmail.com | website : www.lifecarescan.com
3T MRI, 128 Cardiac CT Scan, 4D USG, DR Xray, DMD, CDCT, Endoscopy, X ray Mammography
Free Blood Sample Collection From Home, 24x7 Service



NAME: MRS. NANDINI NETAM

TEST: **CEPHALIC PARS**

SEX: F

IMPRESSION:

- ❖ Single intrauterine gestational sac with single live fetus with heart activity seen at the time of examination with gestational age of 12 weeks 6 days.
- ❖ Expected date of delivery by ultrasound: 26.06.2025 +/- 10 days.
- ❖ Minimal subchorionic collection
- ❖ Uterine artery screen negative for PIH.
- ❖ Measured nuchal translucency (1.8 mm) is 54th percentile for present CRL.

Suggest:- Follow up anomaly scan at 19-21 weeks. Correlation with biochemical markers.

DECLARATION:- I Dr. Suraj Kabra: Declare that while conducting USG, I have neither detected nor disclosed the sex of her fetus to anybody in any manner.

All measurement including estimated fetal weight are subject to statistical variations.

Thanks for the reference,
With regards,

Dr. Girish Verma
M.D., D.M.R.D.
Consultant Radiologist

Dr. Suraj Kabra
MBBS, D.N.B.
Consultant Radiologist

Dr. Abhishek Das
MBBS, MD.
Consultant Radiologist

Dr. Ram Roshan
MBBS, D.M.R.D.DNB
Consultant Radiologist

These reports are for assisting doctors, physicians in their treatment and not for medico legal purpose and should be related clinically.