INDUMATI

NETRALAYA, SONOGRAPHY CENTER

Opp. Devaj Hotel,Behind Tirupati Traders,Shivaji Nagar, Ambedkar Chowk,Sillod.Mo. 09172910953

Name: Mrs. AKHTARI JAKIR PATHAN
Age: 38 Y
Sex: F

Date: 22-Dec-2024
Study: OBSTETRICS
Ref By: Dr. VISHAL P AKATE MBBS DOMS

OB NT Scan Report

LMP -15/09/2024 Gestational age by LMP- 14 wks. EDD by LMP- 22/06/2025

Uterus is bulky with Two intrauterine gestanal sacs of Monochorionic diamniotic twin type.

Maternal

Cervix measured 3.7 cm in length. Internal os is closed.

Right Uterine	1
Left Uterine	1.2
Mean PI	1.5

Fetus Survey Fetus A

Fetal A-Toward maternal right side.

Placenta Fundo Posterior

Liquor - Adequate.

Umbilical cord- Three vessel cord seen

Fetal activity present.

Cardiac activity present

Fetal heart rate -158 b/min

Biometry (Hadlock) Fetus A

CRL - 7.8 cm (13 W 6 D)

FL - 1 cm. (13 W 2 D)

Fetus A - Fetal maturity - 13 wks 4 days

D by USG -25/06/2025 (Corresponding with LMP).

neuploidy Markers Fetus A

Nasal bone : Two line seen.

Nuchal translucency : 1.1 mm.

Ductus venosus : No " A" wave reversal.

Tricuspid regurgitation : No TR.

Fetus Survey Fetus B

Fetal A-Toward maternal left side

Placenta - Fundo Posterior

Liquor - Adequate.

Umbilical cord- Three vessel cord seen

Fetal activity present

Cardiac activity present

Fetal heart rate -158 b/min

Biometry (Hadlock)Fetus B

CRL - 6.94 cm (13 W 1 D)

FL - 1 cm.

Fetus B - Fetal maturity - 13 wks 0 days

EDD by USG - 25/06/2025*(Corresponding with LMP)*

Aneuploidy Markers Fetus B

Nasal bone : Two line seen.

Nuchal translucency : 1.2 mm.

Ductus venosus : No " A" wave reversal.

Tricuspid regurgitation : No TR.

Dr. Vijaymala V. Akate
M.B.B.S., D.M.R.E. (Mumbai)

Shot on OnePlus
By mr.Ajinath 2024.12.23 15:35

INDUMATI

NETRALAYA, SONOGRAPHY CENTER

Opp. Devaj Hotel,Behind Tirupati Traders,Shivaji Nagar, Ambedkar Chowk,Sillod.Mo. 09172910953

Name: Mrs. AKHTARI JAKIR PATHAN
Age: 38 Y
Sex: F

Date: 22-Dec-2024
Study: OBSTETRICS
Ref By: Dr. VISHAL P AKATE MBBS DOMS

Fetal Anatomy

BRAIN

Skull - seen .Normal and smooth .Midline falx -seen. Midline falx -seen.

Normal Choroid Plexus - seen.

Normal No identifiable intracranial lesion.

NECK : No cystic lesion noted around neck. neck.

SPINE : Developing spine seen well.

FACE : Orbits seen Facial triangle seen.

HEART : Rate & rhythm is normal cardiac situs - cardiac situs -

- Normal. 4 chamber view is seen. is seen.

ABDOMEN :

Stomach shadow seen. Urinary bladder seen. seen.

Abdominal situs is normal.

Both kidneys and bladder normal.

LIMBS :

Upper limbs three segments and movements seen. movements seen.

Lower limbs three segments and movements seen. movements seen.

Fetal Anatomy

BRAIN

Skull - seen .Normal and smooth

Normal Choroid Plexus - seen.

Normal No identifiable intracranial lesion.

NECK : No cystic lesion noted around

SPINE : Developing spine seen well.

FACE : Orbits seen Facial triangle seen.

HEART : Rate & rhythm is normal

- Normal. 4 chamber view

ABDOMEN :

Stomach shadow seen. Urinary bladder

Abdominal situs is normal

Both kidneys and bladder normal.

LIMBS :

Upper limbs three segments and

Lower limbs three segments and

Impression - **MONOCHORINIC DIAMNIOTIC TWIN PREGNANCY WITH FETUS A OF 13 WKS 4 DAYS & FETUS B - 13 WKS OF MATURITY**

Suggest anomaly scan at 18 -22 wks

DECLARATION- I DR. VIJAYMALA V. AKATE while undergoing ultrasonography ON PATIENT HAVE NEITHER DETECTED NOR DISCLOSED THE SEX OF FETUS TO ANYBODY IN ANY MANNER.

Dr. Vijaymala V
M.B.B.S. D.M.R.E.(
Reg No. 2004/08

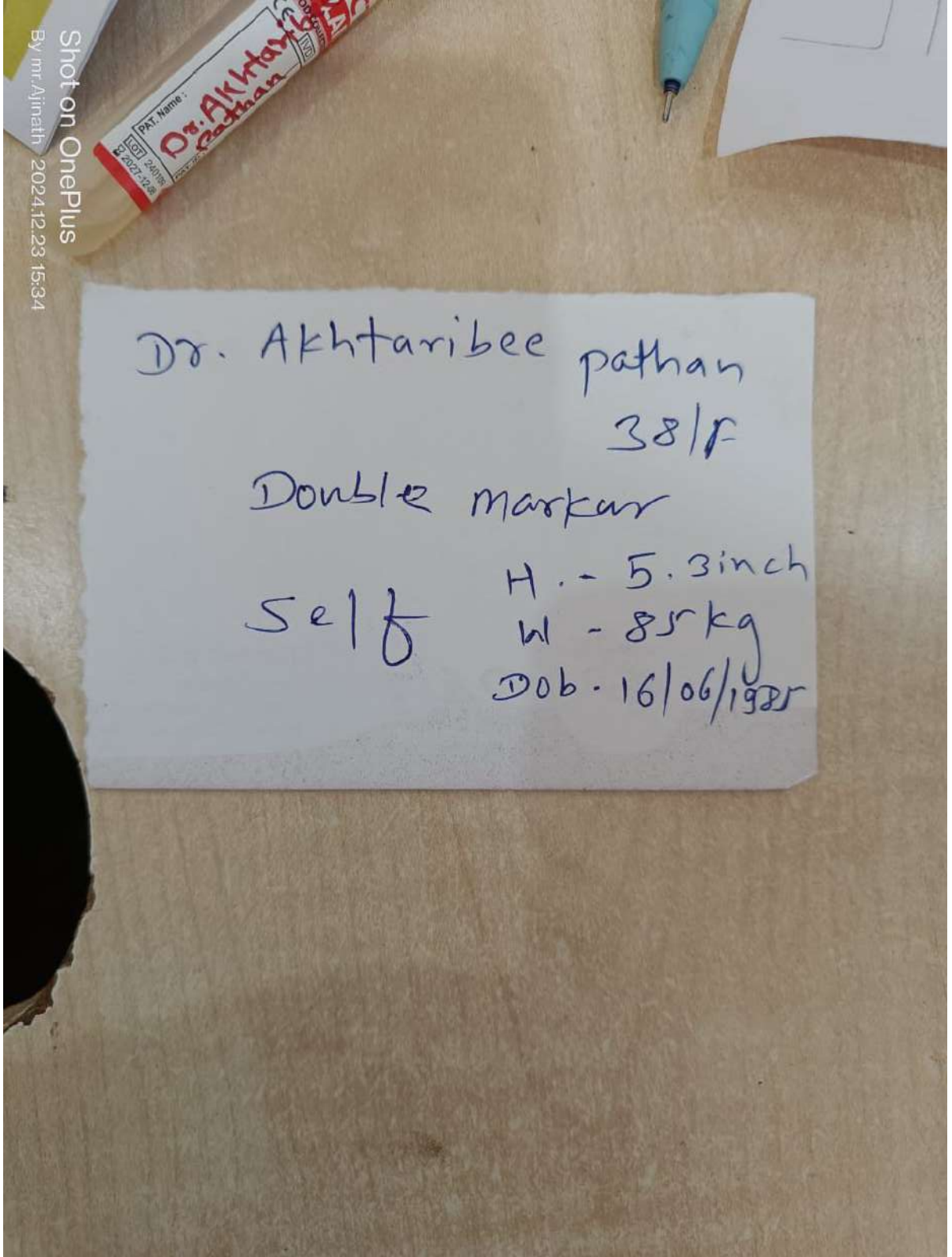

Shot on OnePlus
By mr.Ajinath 2024.12.23 15:34