

Age: 29 yrs

Married since: 7 yrs

Education wife: MSC

Occupation wife: Lecturer

LMP: (13/10/24)

USG(LMP)

Address: Ramnagar, A'bad

Husband: M. Pharm

Husband: Job

EDD: 20/09/25

USG EDD:

20/7/24

8.5 8.5 - 3.5
1.5 12
9.10
10.3

PrMc: 3/90d/R/M/PL

PaoH: G₁ - MTP - 0.7 - 7 yrs - 2.7 kg - 35 wks - 2.3 kg

G₂ - MTP K₁ - 1.5 MA

G₃ - MTP K₁ - 1.5 MA

G₄ - MTP K₁ - 1.5 MA - 2 yrs back

Past History: Hyperthyroidism 1st on PTU

Family History: -

Inj. TT: 1st dose: -

2nd dose: -

Booster Dose: -

H1, N1, (Swine Flue) Vaccine: -

Covid Vaccine: 1st

2nd

Diet - Veg / non veg / eggs

Booster Dose: -

USG pelvis - Rt. AFC - 16-17

Investigations: 20/5/24. Lt. AFC - 10-12

Hb: 12.6 (31/7/24)

Blood Group: -

HIV: -

HBsAg: -

FBS: 79.104 (22/12/24)

PLBS: -

OGTT: 72.516 (22/12/24)

RBS: -

TSH < 0.05 (31/7/24) < 0.01

OGTT:

U $\begin{cases} R \\ M \end{cases}$

Sonography:

HSG

1. 5.6 (27/11/24)

LHSA 22/10/57 (20/9/24)

Asthenospermia

2.

3.

4.

5.

RAODEO MATERNITY & CHILDREN'S HOSPITAL

Dr. Rupali Raodeo

M.D. (Gold medalist, Mumbai)

D.N.B., F.C.P.S., D.G.O.

Gynaecologist

205, Sector-B, N-1 Gidco,

Jalgaon road, Aurangabad

Ph. 0240-2481108, 2953111

ULTRASOUND REPORT

Name:

Age:

Mrs. Hemangli Raut

Date:

27/11/24

Gestation: Single/Multiple

Gestational Sac:

MSD:

mm:

WKS: 1

Fetal pole:

18

5.6

Crown-Rump Length:

mm:

WKS:

Fetal cardiac activity:

Yolk sac:

Not seen

Right Ovary:

+ (3 mm)

Left Ovary:

Cervical length:

(2)

Cervical breadth:

Adnexa:

27

Opinion:

Single intrauterine gestation of 5.6 wks

Dr. Rupali Raodeo

(HUS scan > 15 days for cardiac activity)

RAODEO MATERNITY & CHILDREN HOSPITAL

Dr. Rupali Raodeo
M.D. (Gold medallist, Mumbai)
D.N.B., F.C.P.S., D.G.O.
Gynaecologist

205, Sector-B, N-1 Cidco,,
Jalgaon Road, Aurangabad
Ph. 0240-2481108, 2472448
(0240)2953111

GYNAECOLOGICAL USG

Name: Mrs. Memangi Raut

Age: 28

Date: 20/5/24

UTERUS - Position:

Size: 62X32X34

Shape:

Endometrium: ET 7.5

Myometrium: ⊙

CERVIX:

⊙

OVARIES - Right: msft APC 16-17

Left: APC = 10-12

ADNEXA:

POD:

⊙

OPINION:

Normal usg pelvis except mild
changes of fibroids (K+71+)

Raodeo Maternity & Childrens Hospital
205, Sector-B, Infront of N-1 garden, Near Radha-Krishna Mandir, Jalgaon
Road, Cidco, N-1.

Road, Cidco, N-1.

Aurangabad

Patient ID: 2024050034
Name: Mrs. HEMAGI RAUT
Age: 28 Y
Sex: F

Ref By: SELF

Study: PEVLIC

Study: PEVLIC
Examined By: Dr. RUPALI RAODEO MD



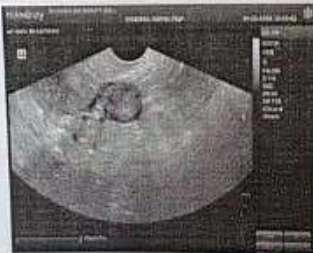

Dr. RUPALI RAODEO
MD