

DATE: January 08, 2025.

NAME: Shruti Jagtap

REF.BY: Dr. Ashwini Patil MBBS DGO

EXAMINATION: Obstetric Sonography.

FINDINGS: Single intrauterine gestation is seen.

Sac contours are regular.

The sac shows a foetus with normal contours.

Foetal heart activity is present.

The C.R.L is 61 mm corresponding to 12 weeks

04 day.

Nasal bone is (4.6 mm) well visualised and
neuchal fold thickness is 1.6 mm.

The placenta is developing posterior wall.

No adnexal pathology.

No internal bleed is seen.

Uterine artery PI value right 1.42 left 1.66.

Ductus venosus show normal flow.

COMMENTS : Single live foetus

LMP : 11.10.2024 D: 12 weeks 05 day

EDD : 18.07.2025 By USG

FHR : 157 BPM



Dr. Meghnad Padsalgikar declares that sex of foetus is not told.
Regd No 62679 to anybody in any manner.



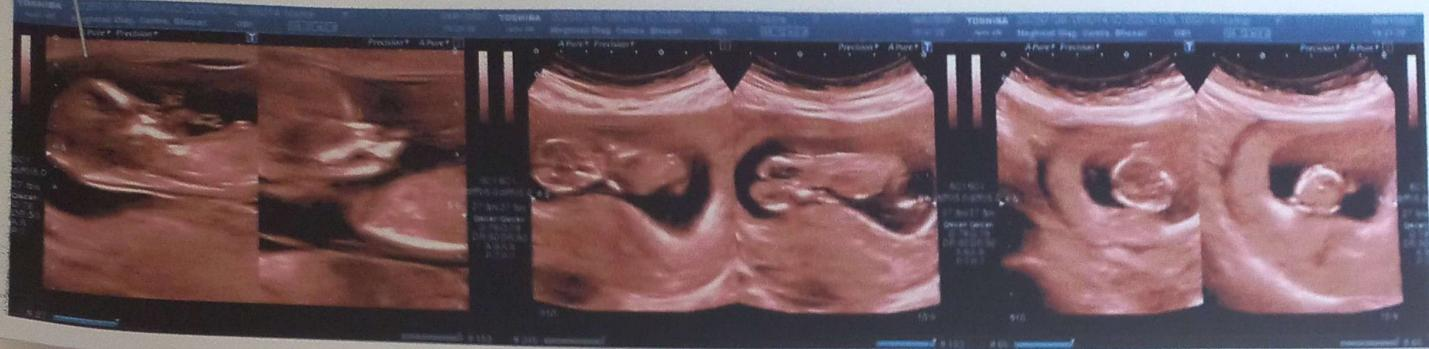

DATE: January 08, 2025.

NAME: Shruti Jagtap

REF.BY: Dr. Ashwini Patil MBBS DGO

EXAMINATION: Obstetric Sonography.

FINDINGS: Single intrauterine gestation is seen.

Sac contours are regular.

The sac shows a foetus with normal contours.

Foetal heart activity is present.

The C.R.L is 61 mm corresponding to 12 weeks
04 day.

Nasal bone is (4.6 mm) well visualised and
neuchal fold thickness is 1.6 mm.

The placenta is developing posterior wall.

No adnexal pathology.

No internal bleed is seen.

Uterine artery PI value right 1.42 left 1.66.

Ductus venosus show normal flow.

COMMENTS : Single live foetus

LMP : 11.10.2024 D: 12 weeks 05 day

EDD : 18.07.2025 By USG

FHR : 157 BPM


Dr. Meghnad Padsalgikar declares that sex of foetus is not told.
Regd No 62679 to anybody in any manner.