



27 January, 11:23

**भारतीय विशिष्ट पहचान प्राधिकरण****भारत सरकार****Unique Identification Authority of India
Government of India**

Enrollment No.: 1293/14007/02608

To
13/10/2012 Himanshi Singh
D/O: Purushottam Singh
Ward NO 13 deendyal colony Begumganj
Begumganj Begamganj
Begumganj Begamganj Raisen
Madhya Pradesh 464881
9907592575

39611881



UG396118815IN



आपका आधार क्रमांक / Your Aadhaar No. :

8307 4649 5521**आधार — आम आदमी का अधिकार** **भारत सरकार
GOVERNMENT OF INDIA**

Himanshi Singh
Year of Birth : 1993
Female

**8307 4649 5521****← Reply****आधार — आम आदमी का अधिकार**

Mrs. Himanshi Singh

DOB:- 21/9/92

LMP:- 25/10/24

Age:- 32yr 4 month 4 days.

NAME- Smt Himanshi Singh

AGE/SEX- 32 yrs/F

REF.BY.DR.- Savita Vishwakarma

USG- PELVIS

DATE- 25.01.2025

- Single viable foetus .
- BPD - 18.9 mm - 13 Weeks. 0 D.
- FML - 7.2 mm - 12 Weeks .1 D.
- Foetal cardiac pulsations are present .
- Placenta is fundal posterior but doesn't reach the os.
- Volume of liquor amnii is adequate .
- Visible spine is normal.

IMPRESSION - *Single viable foetus .*

- App. gestational age - 12 weeks.4 D.
- App. weight - 58 Gms. +/- 16%.
- N.T. - 1.8 mm. N.B. - 3.1 mm.
- FHR.-158 /Mt.
- EDD- 06.08.2025 .
- Fundal posterior low placenta but doesn't reach the os.

P.K.

(P. Kohli)



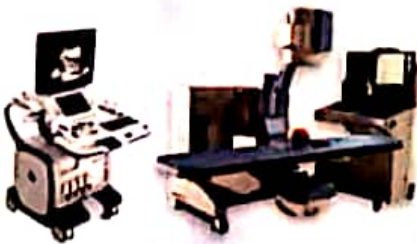

Note : Ultrasound scan being an investigation with technical limitations is not infallible and being the study of images needs clinical correlation.

म्यूनिसिपल स्कूल के सामने, इंडियन बैंक के नीचे
गंगा कॉम्प्लेक्स, कटरा बाजार, सागर
☎ : क्ली. 244792 मो. : 8959942130

Date : 20/1/25

Pt. Name : Mrs. Himanshi Singh

R_X

Age / Sex : 32 yrs / F Weight : 76 kg

LMP : 25/10/24

GDD : 30/1/25

40
Bunna ANC
Backache
white discharge

K/C/O
Diabetic &
Hypothyroidism

BP : 100/60 mm
Hg

P
- Candid V gel
LA

plv
white discharge

Plt
12-13 wks

- 1b - Gramex MD
1 sos x 5 tabs

- Symp. Novaberry
1owl ————— 1owl + water

Adv
USG - obs for
HT scan + MB
Scan → 12 wks 4D Single viable
- 58 gm
- 158 / wt

Dr. Savita
Dr. Savita Vishwakarma
BAMS CGO CCH
Reg. No. 53001
HT - 1.8 mm
MB - 3.1 mm
GDD : 6/8/25

- fundal posterior low placenta

Adv
Dual marker

दवाईयाँ डॉक्टर को दिखाकर प्रयोग करें।

पता - हनुमान बाग, क्षमा हार्डवेयर वाली गली, आरती मेडिकल के सामने, वेगमगंज, जिला-रायसेन