

Patient name	Mrs. KUMARI DEEPA	Age/Sex	28 Years / Female
Patient ID	VAR/278/2025	Visit No	1
Referred by	Dr. VIPULA VERMA	Visit Date	03/02/2025
LMP Date	05/11/2024 LMP EDD: 12/08/2025[12W 6D]		

OB - First Trimester Scan Report

Indication(s)

Referred for combined first trimester screening
Real time B-mode ultrasonography of gravid uterus done.
Route: Transabdominal
Single intrauterine gestation

Case History

Gravida - 1, Para - 0

Maternal

Cervix measured 3.10 cms in length.

Right uterine PI : 1.3.
Left uterine PI : 0.81.
Mean PI : 1.05 (5%ile)

Fetus

Survey

Placenta - Anterior
Liquor - Normal
Umbilical cord - Two arteries and one vein
Fetal activity present
Cardiac activity present
Fetal heart rate - 155 bpm

Biometry(Hadlock)



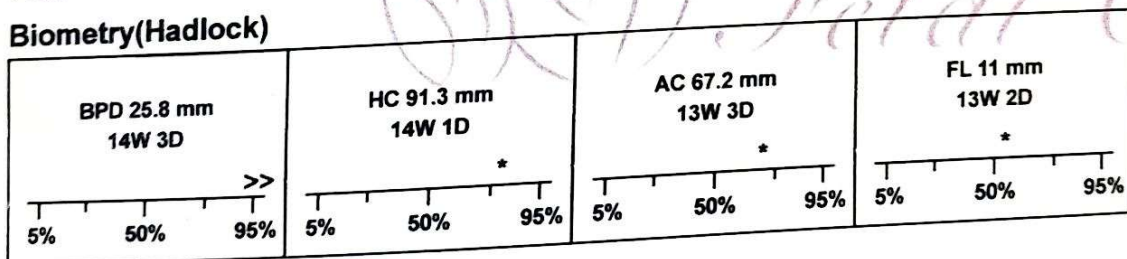

CRL - 67.3 mm(13W)

IT - 1.2 mm

Aneuploidy Markers

Nasal Bone : 2.9 mm - Present
Nuchal translucency : 1.3 mm Normal.
Ductus venosus : Normal flow.
Tricuspid regurgitation : Absent.

Fetal Anatomy

Head

Fetal skull appear normal
Midline falx seen
Both lateral ventricle appear normal



Hand Charitable Hospital



Tulip's



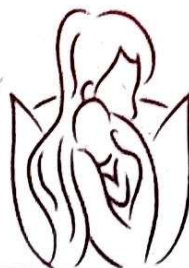

Fetal Care

Patient name	Mrs. KUMARI DEEPA	Age/Sex	28 Years / Female
Patient ID	VAR/278/2025	Visit No	1
Referred by	Dr. VIPULA VERMA	Visit Date	03/02/2025
LMP Date	05/11/2024 LMP EDD: 12/08/2025[12W 6D]		

Neck

Fetal neck appeared normal.

Spine

Spine appeared normal. No evidence of significant open neural tube defect

Face

Fetal profile, Pre maxillary triangle and orbits seen.

Thorax

Both lungs appeared normal

Heart

Situs, Axis normal

Four Chamber view seen

Both inflow tract, RVOT and arches seen

Abdomen

Abdominal wall and stomach bubble seen.

KUB

Both kidneys and bladder appeared normal.

Extremities

All three segments of both upper and lower limbs seen

Fetal doppler

Ductus Venosus PI : 0.72

Impression

Single live Intrauterine gestation corresponding to a gestational age of 12 Weeks 6 Days

Gestational age assigned as per LMP

Placenta - Anterior

Liquor - Normal

Suggested- Double Marker Test

To wait for Combined First trimester report

1- Review at earliest if Combined FTS screen is positive

2- Review at 20 weeks for detailed anatomy scan if Combined FTS is negative.

First trimester screening for Downs

Maternal age risk 1 in 1083

Fetus	Risk estimate - NT	Risk estimate - NT + NB	Markers name
A	1 in 6371	1 in 21235	

Dr Tulika Joshi MBBS, DNB, Fellow Fetal Med

CONSULTANT FETAL MEDICINE, FMF ID 234699, JMC/7752, CONTACT 9263679996

Patient name	Mrs. KUMARI DEEPA	Age/Sex	28 Years
Patient ID	VAR/278/2025	Visit No	1
Referred by	Dr. VIPULA VERMA	Visit Date	03/02/2025
LMP Date	05/11/2024 LMP EDD: 12/08/2025[12W 6D]		

Disclaimer

Ultrasound scanning cannot detect all fetal anomalies. Even though this scan has been performed as per current international guidelines for fetal imaging, certain anomalies may go undetected due to technical limitation, maternal habitus, unfavorable fetal position or abnormal amount of amniotic fluid. Assessment of small body parts like fingers and ears does not come within the scope of the targeted anomaly scan. Subtle anomalies like mild facial dysmorphism of the posterior palate or small cardiac septal defects and anomalies that evolve towards later gestation may not be until after birth. All cases of trachea-oesophageal fistula and imperforate anus is difficult to detect on prenatal scan considering its pitfalls in presentation.

I declare that while conducting ultrasonography/image scanning on the Kumari Deepa patient, I have neither detected nor disclosed the sex of her fetus to anybody in any manner.


Dr. Tulika Joshi MBBS, DNB
CONSULTANT FETAL MEDICINE, FMF ID 234699
Contact 9263679996



Santevita HOSPITAL
because you need a healthy future...

9430349057



1

Patient Name : Mrs. Kumari Deepa

Sex / Age : Female/28 Yrs

UHID No : 139522

Date / Time : 01/02/2025 4:48PM

No : 1

Contact No. :

Sponsor : SANTEVITA TARIFF

Address : SINGH MORE

Visit Type : First Visit

Consultant Name

Dr. Vipula Verma

Gynaecology & Obstetric

Med. Reg. No.: JCMR- 1771/09

Vital Signs

BP

: 99/64

Pulse

: 99%

RR

: 20/pt

Temp

: 98.4°F

Weight

: 51.8 kg

Height

: 155 cm

BMI

: 21

SpO2

: 99%

Other

Presenting Complaints :

cto - Amenorrhoea - 3/12.
Nausea

Known Drug Allergy :

Not known

o/n - Prim. R.C - 1st pt.

Relevant Past Medical / Family history :

mpn - LMP - 5.11.24
EDD - 12.8.25

1592/2013

Local / Systemic Examination :

Diet :

(N)

o/n - R.C - 1st pt.
IP

cto/nm
or

Investigations :

PIA - soft & 80
W/O P.

- USG for FUB
NT scan.

- Double Marker.

Next Follow-up :

This is an important document, Please keep it safe and carry it in your next visit.

Contact No.: +91 7360033390

(0651) 7111 555

+91 7360033390

1 H.B. Road (Near Firayalal Chowk), Ranchi - 834001
e-mail : info@santevitahospital.com



MediBuddy

— Your Health Buddy —

1250213892

934138

Contact us: +91 9999991555

CIN No.: U72300TN2013PTC092385

GST No.: 29AAHCP3193M1ZR

TRF/Receipt

Pickup Date: 04/02/25

Sample Description: ☒ Fasting ☐ PP ☐ Random

Patient Name: Kumari Deepa

Age: 22

Gender: M / F

Booking ID: 1250213892

Package Detail (s)

Amount

① Double Marfa - 10/04/1998

weight → 52 kg, LMP - 05/11/24

Height

Total: 155 cm

- ☒ Serum in Plain/Gel
- ☐ Blood (EDTA/Citrate)
- ☐ Urine ☐ Stool
- ☐ Lithium Heparin (IC)
- ☐ Other (s)



MB1291493



MediBuddy

I consent about HIV test, its procedure, limitation along with its transmission and prevention consent for my HIV test(s) to be conducted."

SIGNATURE:

Clinical History.....

Medical History (if any).....

DO SIGNATURE:

Doctor/Physician for Interpretation of results.

- ☐ All dispute/claims concerning to reports are subjects to the courts of Karnataka. ☐ It is recommended that you
- ☐ Maximum liability of service provider would not exceed the amount charged by the service provider for the p

PHASORZ TECHNOLOGIES PRIVATE

Registered Add.: 4B, 3rd Cross Street, Rajarajeswari Nagar, Madipak

Corporate Add.: Tower D, 4th Floor, IBC Knowledge Park, 4/1, Bannerghatta

Call - 600091, Tamil Nadu

Bengaluru - 560029, Karnataka

