

OB Report

ID: 27-01-2025-093908

Name: POOJA L

Age

Birthdate

Gender

Sonographer

Gestations: 1

Diagnostic Conclusion

LMP: 04-11-2024

GA: 12 W 0 D

EDD: 11-08-2025

AverGA: 11 W 1 D

AverEDD: 17-08-2025

B Measurements

CRL: 4.46 cm (Latest)

11WID+6D

16.41%

17-08-2025

Hadlock

M Measurements

FHR

Time: 0.92 s (Aver)

FHR: 131 bpm

Description

Ultrasound Tips

This report is used for clinical reference only. Not used as prove material.

Date

Doctor's signature (or stamp)





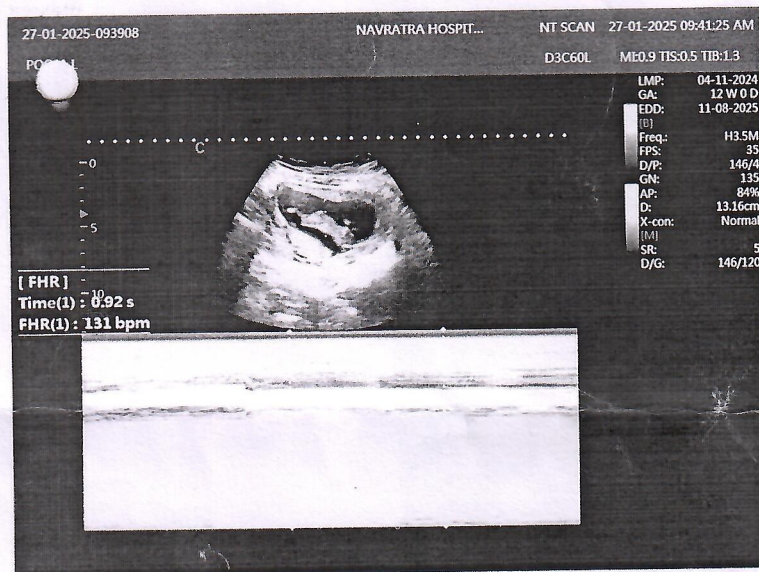

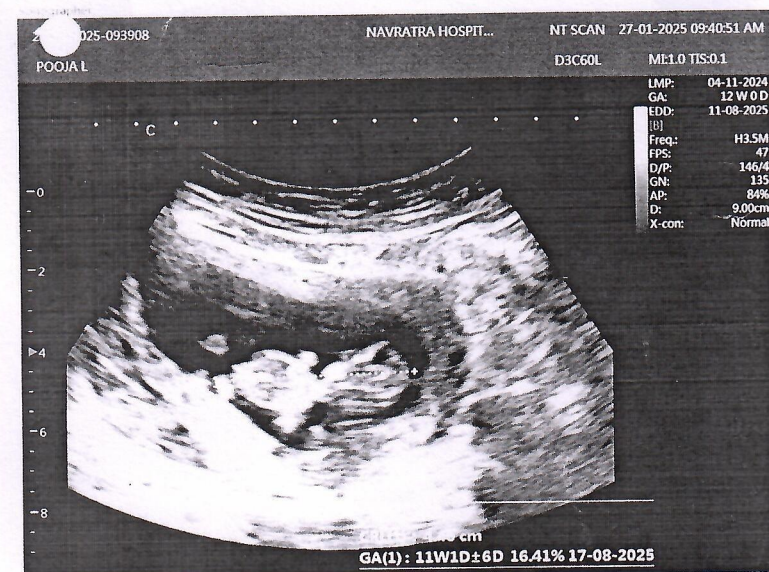

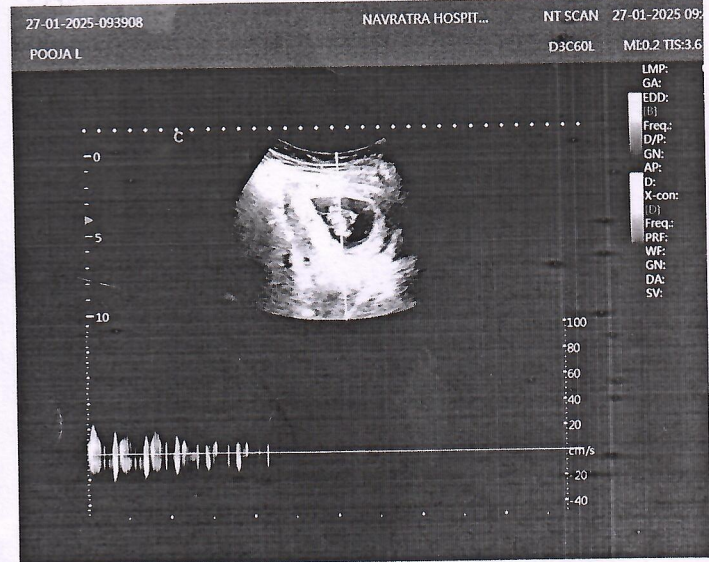

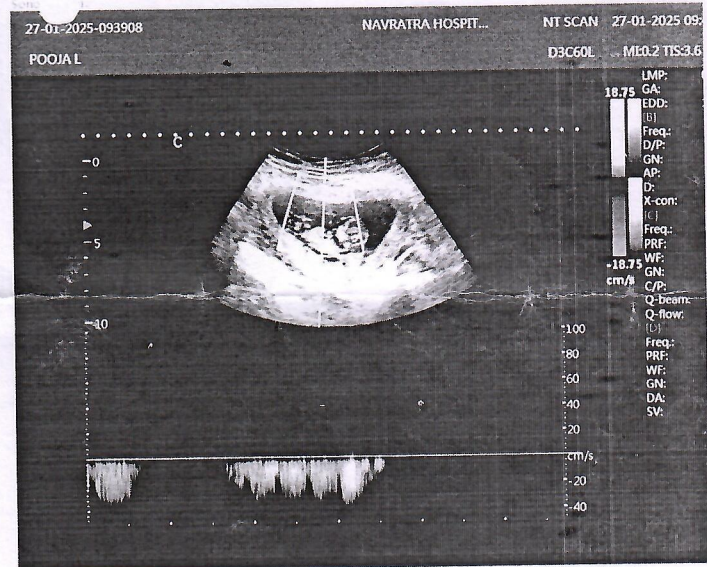

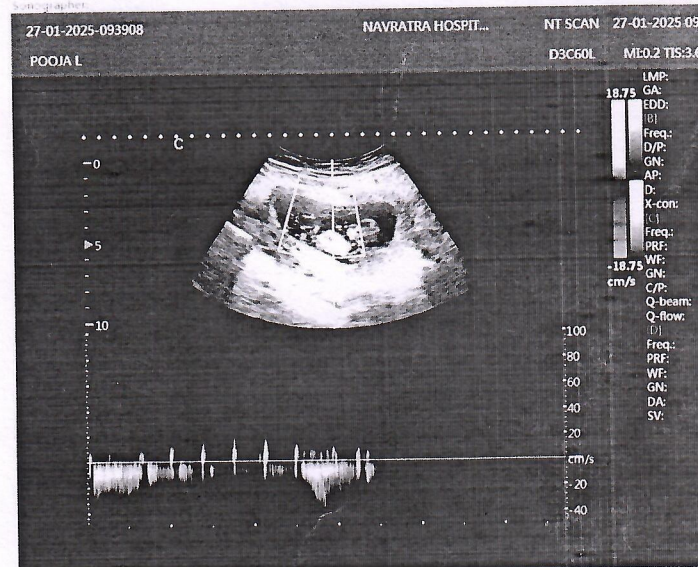

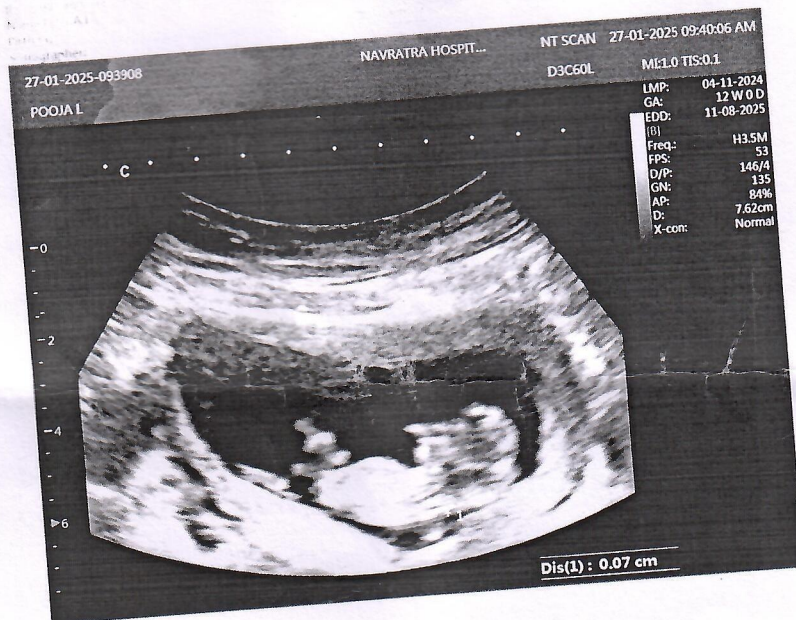

आपका स्वास्थ्य... आपके हाथ...



श्री नवरात्र मेडिकल अँड रिसर्च सें

स्व. श्री अंतुजी लेंडे स्मृति प्रित्यर्थ
श्रीमति सुशिलाबाई केशवरावजी चापले
भांडेवाडी, पारडी, नागपुर, फोन नं. 9657765500
स्व. श्रीमति नीताबेन हरीशभाई कृष्णानी
स्मृति प्रित्यर्थ श्री नवीन कृष्णानी
सोनोग्राफी

पुरा दिन से

सोनोग्राफी
पेंथोलॉजी
डेंटल
एक्स-रे
ई. सी. जी
फिजिओथे

USG – Early OBG

Date : 27/01/2215
Name of Patient : MRS. POOJA LANJEWAR
Ref. by : DR. R. TIKHILE, MADAM

LMP: 04/11/2024 ,Menstrual Age: 12 Wks 0 Day

Single intrauterine gestation sac with single fetal pole showing regular cardiac activity.

Fetal heart rate regular and is normal. FHR: 131 BPM

CRL: 4.46 cm.

Sonic Gestational Age : 11 Wks 1 Day

Sonic EDD : 17/08/2025

Nuchal translucency – 0.7 mm.

Nasal bone appears normal, ductus venous flow appears normal.

Liquor is adequate for gestational age.

Cervical length & internal OS is normal appearing.

OPINION: -

Sonography study reveals -

- Single live intrauterine fetus of sonic GA - 11 weeks 1 day
- Adv- clinical correlation & f/u.**

I declare that while undergoing ultrasonography / image scanning on patient neither detected nor disclose the sex of foetus to anybody in any manner.

Dr. ASMITA NIMJE (PARATE)
MBBS DMRD
Consultant Radiologist

Age:- 28

Bl. group:- B+ve

weight:- 41

Height:- 4.7

D.O.B:- 20/02/1996

L.m.p:- 4/11/2024