

डॉ. आर. एच. दर्डा

MBBS, EX. TALUKA HEALTH OFFICER

फिजीशियन अंड सर्जन

Regd. No. 68007

समय : सुबह ११ से ३, शाम ७ से १०

दर्डा हॉस्पिटल

NMC Reg. No.-849

Dr

डॉ. अनिता आर. दर्डा

MBBS, DGO (ICMCH)

प्रसूती व स्त्री रोग तज्ञ

Regd. No. 74888

समय : सुबह १२ से ३, शाम ७ से ९

दवाईयाँ खाने के पहले डॉक्टर को दिखायें।

रविवार समय : सुबह ११ से २

हर बार यह कागज साथ लायें।

हॉस्पिटल : इतवारा स्टेशन रोड, बिनाकी, नागपूर - ४४००१७

8999797908

Sarika moundekar

Jklr

Adv

double marker test

(P-1553539)

LMP:- 4/11/2024

W : 64

MoNO:- 8767792426

Date Bo:- 8/9/1996

height:- 149

Age :- 28

Dr. Anita R. Darda

M.B.B.S., DGO

Gynaecologist

Regd. No. 74888

उपलब्ध सुविधाएँ

- | | | | |
|----------------------------------|------------------------|------------------------------------|--|
| ■ शासनमान्य गर्भपात केंद्र | ■ सुसज्जित ऑपरेशन कक्ष | ■ रक्तचाप, शुगर तपासणी | ■ हर्निया, हायड्रोसेल, अपेन्डीक्स, पाईल्स, |
| ■ कुटुंबकल्याण शल्यक्रिया केंद्र | ■ फिटल मॉनीटर | ■ लेप्रोस्कोपीक शल्यक्रिया | ■ भगंदर व सभी प्रकार के ऑपरेशन कि सुविधा |
| ■ वंध्यत्व निवारण केंद्र | ■ ई.सी.जी. | ■ हड्डी के ऑपरेशन कि सुविधा | ■ चमडी के रोग का चर्म रोग तज्ञ द्वारा ईलाज |
| ■ प्रसूती सुविधा | ■ नेब्युलायझर | ■ ए.सी. रुम, स्पेशल रुम व जनरल रुम | ■ सोनोग्राफी केन्द्र |

SONOLINE (Ph.2644889)
BHAWATKAR DIAGNOSTIC CENTRE

Dr. Mrs. Manisha Bhawatkar
M.B.B.S., D.M.R.E (FMF203671)
(Mumbai)
Reg.No 1025/03/2003 *Consultant in FETAL MEDICINE*
& *RADIOLOGIST Certified fellow SCHOLAR MD, INDIA.*
101, Karamsheel Heights, Infront Of Maharashtra Emporium, Dr Ambedkar Marg, Indora Square, Nagpur

Dr. Ashish Bhawatkar
M.B.B.S. D.M.R.D. (FMF203670)
(Govt. medical college, Nagpur)
Reg. No. 083558 *Consultant in FETAL MEDICINE*
& *RADIOLOGIST Certified fellow SCHOLAR MD, INDIA.*

Patient name Mrs. SARIKA MOUNDEKAR
Patient ID E79654-25-02-05-11
Referred by Dr. ANITA DARDA MBBS DGO
LMP date 04/11/2024, LMP EDD: 11/08/2025[13W 2D]

Age/Sex 28 Years / Female
Visit no 1
Visit date 05/02/2025

OB - First Trimester Scan Report

Indication(s)

NT SCAN

Real time B-mode ultrasonography of gravid uterus done.

Route: Transabdominal

Single intrauterine gestation

Maternal

INTERNAL OS CLOSED

Right Uterine	2.85	

Left Uterine	1.58	
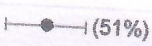

Mean PI	2.215	

Fetus

Survey

Placenta : Anterior
Liquor : Adequate
Fetal activity : Fetal activity present
Cardiac activity : Cardiac activity present
Fetal heart rate - 159 bpm

Biometry (mm)

CRL	61.3, 12W 4D	

BPD	22.2, 13W 4D	

HC	81, 13W 3D	

AC	67.5, 13W 3D	

Fetal doppler

Ductus Venosus PI 0.85 

IT - 1.7 mm

3. SARIKA MOUNDEKAR / E79654-25-02-05-11 / 05/02/2025 / Visit No 1

Chromosomal Abnormalities (mm)

Chromosomal Abnormalities 2.83 (28%)

Seen

1.16 (6%)

Normal

Flow Normal flow

Flow

Flow No TR

Flow

Flow Anatomy

Flow structure appeared normal. Midline falx seen.

Flow lateral ventricle appeared normal.

Flow identifiable lesion seen.

Flow appeared normal.

Flow spine, appears normal

Flow evidence of cleft /palate seen

Flow evidence of significant open neural tube defect seen.

Flow face seen in coronal and profile views.

Flow orbits nose and mouth appeared normal.

Flow lungs seen. No evidence of pleuropericardial effusion seen.

Flow evidence of SOL in thorax.

Flow normal cardiac situs. Four chambers, three vessels view normal. Overall heart appeared normal. Cardiac normal.

Flow normal situs appeared normal.

Flow normal insertion of three vessel cord seen.

Flow stomach and bowel appeared normal.

Flow four limbs overall appeared normal.

Flow obvious congenital anomaly noted as per this scan.