



# VIJAYA DIAGNOSTIC CENTRE®

Pearl Garden, Beside Bhavya's Anandam Apartments, Nizampet, Hyderabad-500090

## TEST REPORT

Name : Mrs. KOPPELA SUPRIYA  
Age/Gender : 28 Years/Female  
Registration ID : 250460002498  
Ref. By : Dr. SAMIT SEKHAR

Registered on : 03-Feb-2025 08:40  
Released on : 03-Feb-2025 16:26  
Printed on : 03-Feb-2025 18:14  
Regn Centre : Nizampet - 46

### DEPARTMENT OF RADIOLOGY AND IMAGING SCIENCES ULTRASOUND ABDOMEN

- History** : CHECK UP.
- Liver** : Normal in size ( 12.0 cm) and shows homogenous echotexture. No focal or diffuse pathology seen. There is no evidence of intrahepatic biliary dilatation. CBD and portal vein appear normal.
- Gall Bladder** : Physiologically distended and shows no wall thickening. No evidence of calculi/mass.
- Pancreas** : Visualized extent of Head , body appear normal in size , shape and echotexture. Rest of the tail is obscured due to excessive bowel gas shadowing.
- Spleen** : Normal in size ( 7.1 cm), shape and echopattern.
- Kidneys** : Right kidney : Not Visualized in the right renal cyst fossa  
Left kidney : Not Visualized in the left renal fossa  
Ectopic kidney noted in the left infra umbilical region, measuring 9.8 x 4.7 cm.
- Urinary Bladder** : Well distended. No wall thickening seen. No evidence of calculi / mass.
- Uterus** : Not Visualized.
- Ovaries** : Right ovary : 3.8 x 1.8 x 2.8 cm Volume = 10 cc  
Left ovary : 4.5 x 1.9 x 3.0 cm Volume = 14 cc  
Both ovaries appear bulky, showing multiple cystic lesions noted peripherally with central echo-genic stroma.



# VIJAYA DIAGNOSTIC CENTRE®

Pearl Garden, Beside Bhavya's Anandam Apartments, Nizampet, Hyderabad-500090

## TEST REPORT

Patient Name : Mrs. KOPPELA SUPRIYA  
Gender : 28 Years/Female  
Registration ID : 250460002498  
By : Dr. SAMIT SEKHAR

Registered on : 03-Feb-2025 08:40  
Released on : 03-Feb-2025 16:26  
Printed on : 03-Feb-2025 18:14  
Regn Centre : Nizampet - 46

### DEPARTMENT OF RADIOLOGY AND IMAGING SCIENCES ULTRASOUND ABDOMEN

Findings

: No ascites.

Impression

: \* BILATERAL POLYCYSTIC OVARIAN DISEASE. - SUGGESTED  
CLINICAL AND HORMONAL CORRELATION.

\* ECTOPIC KIDNEY ON LEFT SIDE

\* UTERUS NOT VISUALIZED

\* RIGHT KIDNEY NOT SEEN IN THE RIGHT RENAL FOSSA

- FOR CLINICAL CORRELATION / LIKELY MRKH - TYPE-2

- SUGGESTED MRI PELVIS FOR FURTHER EVALUATION.



Swathi-m

DR. MUMMADI SWATHI  
Consultant Radiologist  
Registration No: 64379

----- End of Report -----

Kindly submit the request within 72 hours of the date of sample collection. The reported results cannot be held responsible for any loss or retention unless otherwise specified by the laboratory. Kindly submit the request within 72 hours of the date of sample collection. The reported results cannot be held responsible for any loss or retention unless otherwise specified by the laboratory.



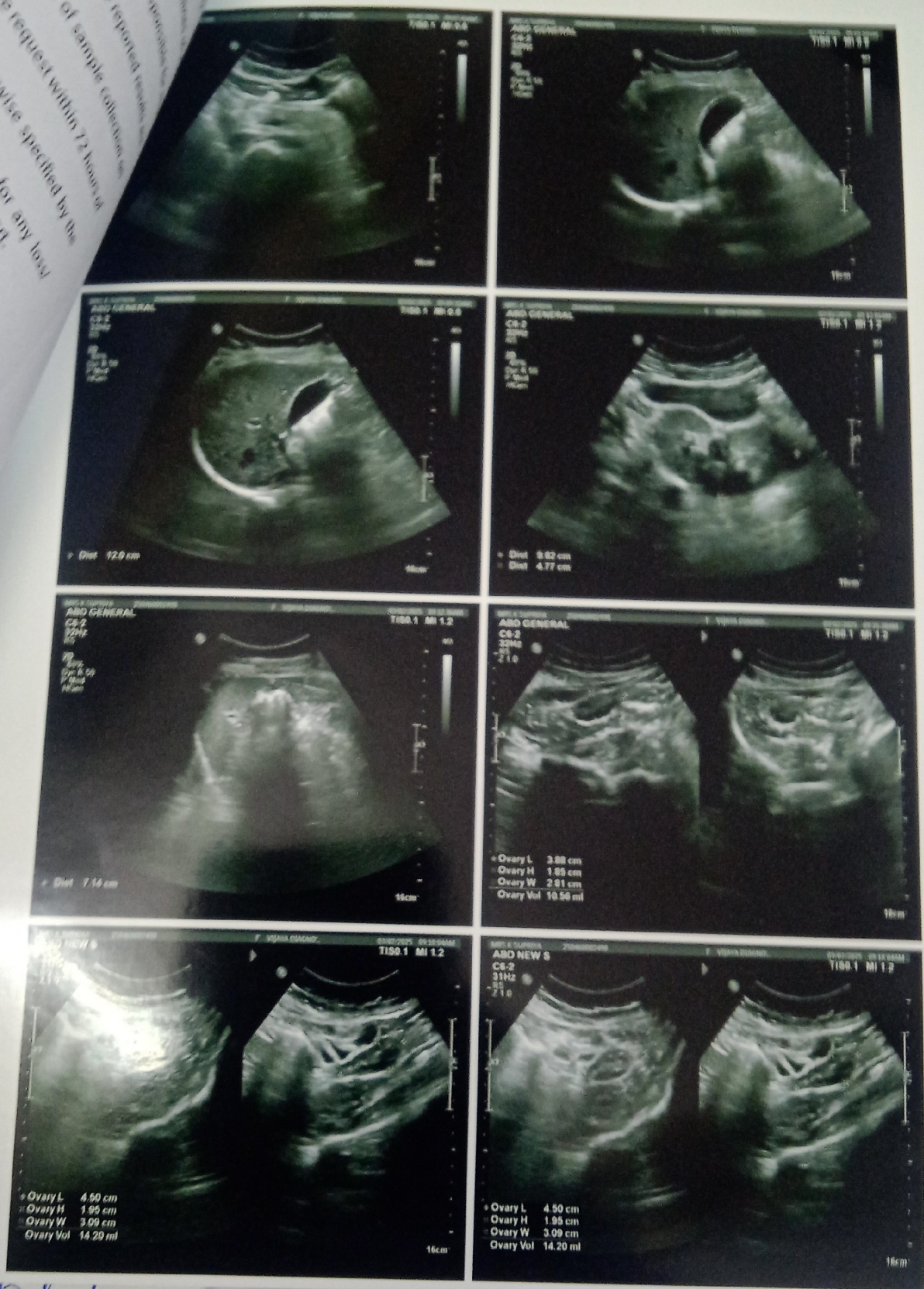

Self...

12/2/12  
S/B RSP  
Adw - Lap

RI- Rend agans  
Adv: Kom 24 pg

# Galaxy CARE Laparoscopy Institute

Reg. No.

Patient's Name: Supriya Renukelly

Finding

Treatment

12 JUL 2017

S/B R SPP

— Reports noted  
SFSH, LH, AMH

— Adh  
Lap vaginoplasty

Estimate Uter polyps

GW / SDK

Sby & delay

Age 20ms

unmarried

At the age of 16yrs :- mlt Dr.

One brother

Mother eyes

31-07-2017 - hysterectomy done

At - Rnd again

Av: Kong 21 PG

⇒

marry

⇒ vaginoplasty

↓  
Thurs  
↓

for...



# Galaxy CARE Laparoscopy Institute

25-A, Karve Road, Erandwane, Pune - 411 004, India.  
Tel.: +91-20-30244100 / 2 / 3 Fax: +91-20-25466122

Reg. No A17-1323.

Consultant

Dr. Shailesh  
Rantambekar

10 JUL 2017

ent's Name: Miss. Supriya Bhumeshtreddy Penpelly

ress: Papade Wasti, Fatsungi, Hirdpore, Pune.

Mob. No. 9021997721 Tel. No.: 9763093779.

upation: Age: 20 Sex: M/F

erred by Dr.: Self.

pose of Visit:

## OPD CASE PAPERS

| Finding                                                                                                                                                                                                                                                                                                                                                   | Treatment |
|-----------------------------------------------------------------------------------------------------------------------------------------------------------------------------------------------------------------------------------------------------------------------------------------------------------------------------------------------------------|-----------|
| <p>10 JUL 2017</p> <p>S/BR Anjali.</p> <p>ayer: female, e Primary amenorrhoea.</p> <p>e USG (25/5/11) - s/o pelvic fused kidneys -<br/>pancake kidneys.</p> <p>Ovaries &amp; uterus not visualised.</p> <p>USG (27/5/13) - Ectopic left kidney<br/>? Absent Rt kidney.<br/>? Absent uterus.</p> <p>(28/5/13) Psn - 7.64 mIU/ml<br/>LH - 18.55 mIU/ml.</p> |           |