

MRS. NIKITA VISHNU MISAL

OM SONOGRAPHY CENTER

13 Feb 2025



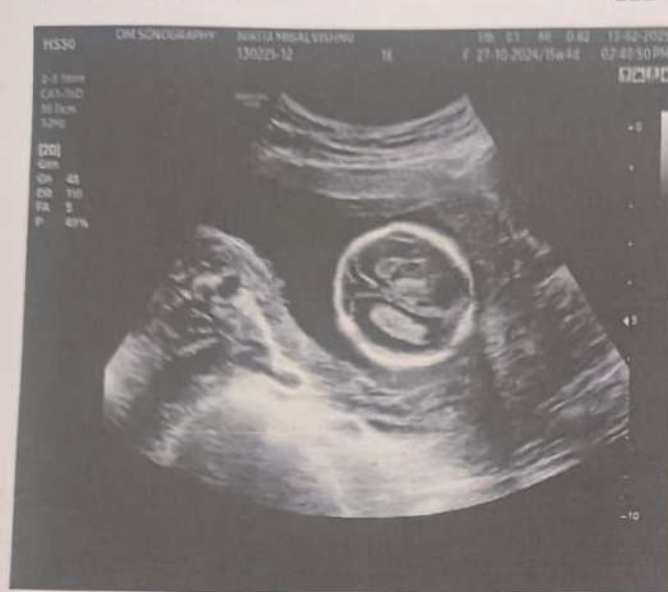

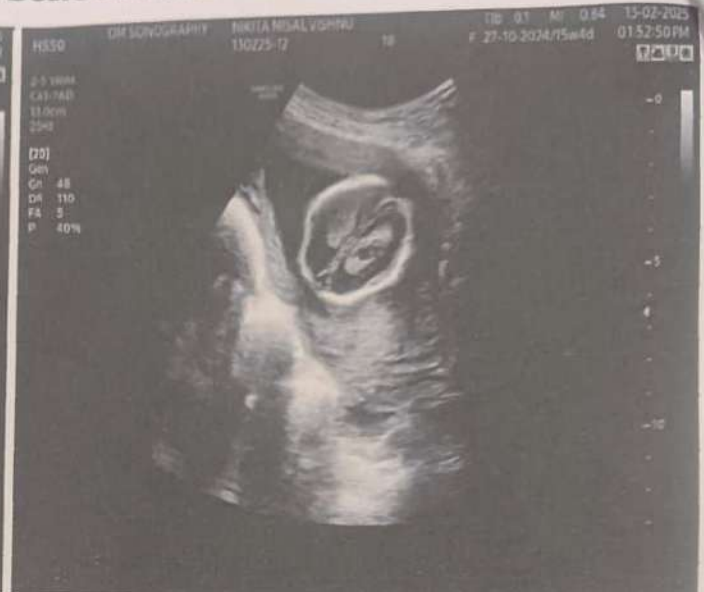

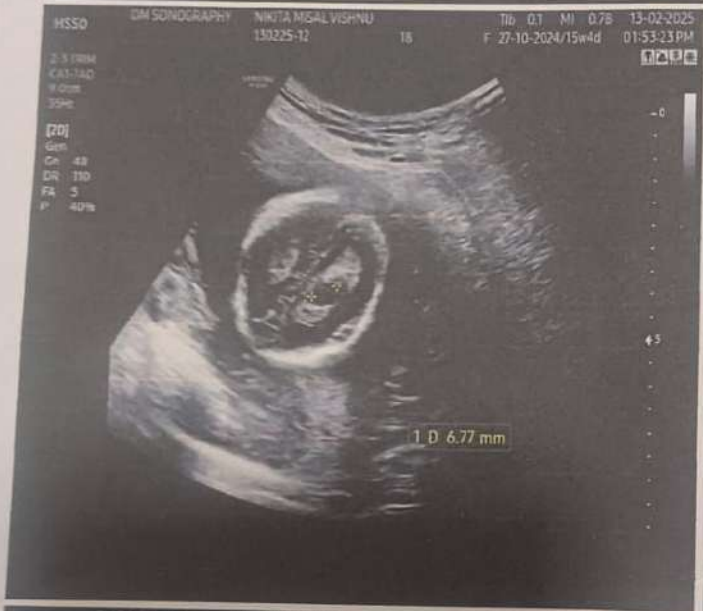

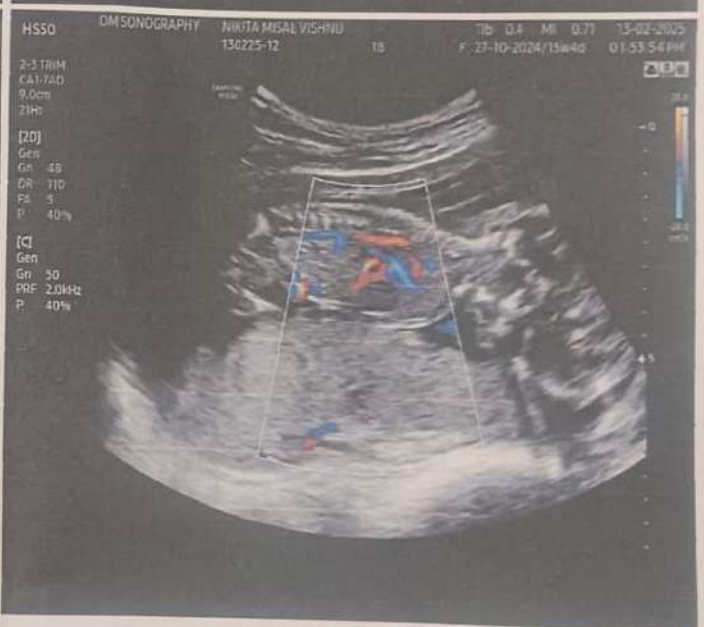

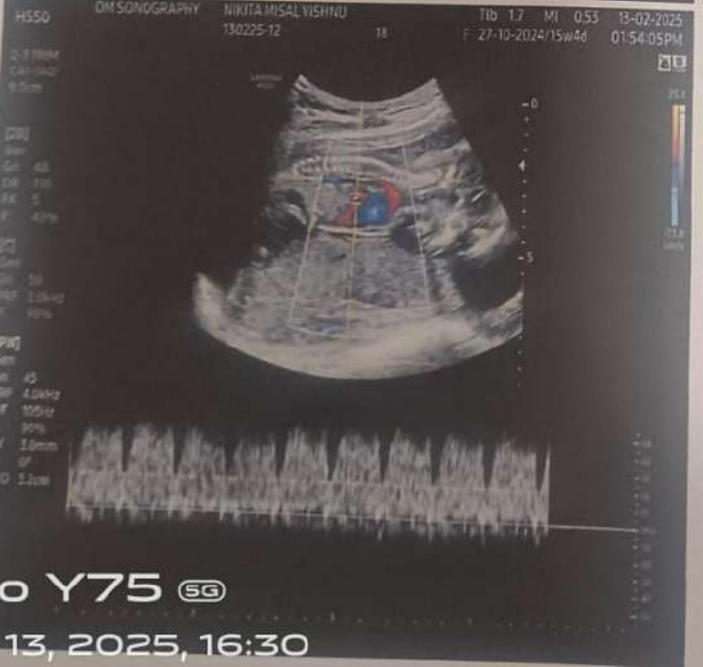

vivo Y75 5G

Feb 13, 2025, 16:30



Girnare Hospital



(Om Sonography)

Reg No. 198/CHJ/2020

Name	: MRS. NIKITA VISHNU MISAL	Age/Sex	: 18 YEARS/F
Ref By	: Dr. VRUSHALI GIRNARE	Date	: 13 Feb 2025

OBSTETRIC DATING SCAN

LMP: 27 Oct 2024 GA: 15w4d EDD: 03 Aug 2025

Single live intrauterine gestation with changing lie.

The fetus shows spontaneous movements and heartbeat FHR= 151bpm. **Small choroid plexus cyst of 6.77mm noted on left.**

The placenta is posterior. Cervical length = 3.0cm.

The liquor is adequate.

BIOMETRY:

Biparietal diameter	=	35.47 mm	16w6d	94.3	+ — + — +
Head circumference	=	125.34 mm	16w2d	75.2	+ — + — +
Abdominal circumference	=	101.44 mm	16w1d	72.2	+ — + — +
Femur length	=	19.39 mm	15w5d	53.2	+ — + — +

Estimated fetal weight = 137 g.

IMPRESSION

SINGLE LIVE INTRAUTERINE AGA FETUS OF 16w1d ULTRASOUND MATURITY.

N.B. choroid plexus cysts are soft aneuploidy markers will mostly disappear 26/27wks

Adv: Quadruple marker test sos, Anomaly Scan at 22 weeks.

DR. Kalyan S Chilwant
M.B.B.S. D.M.R.E
Consultant Radiologist