



DHEKIAJULI POLY CLINIC

MAIN ROAD DHEKIAJULL PUBLIC BUS STAND, OPP LIC OFFICE
(A GOOD HEALTH GROUP SUBSIDIARY)

5

PATIENT NAME: Puja Devi

AGE: 26 Yrs

SEX: F

REFERRED BY: Self

DATE :27-10-24

EARLY PREGNANCY SCAN

Findings:

Single live intrauterine gestation noted.

CRL measures: 2.04cms (8 wks 4 day). **EDD BY SCAN: 04-08-2025**

Regular fetal cardiac activity noted, FHR:163 BPM.

No subchorionic hemorrhage.

No adnexal abnormality. Internal os closed.

Cervix appears normal.

POD-Clear.

IMPRESSION:

Single live intrauterine gestation corresponding to 8 weeks 4 day.

SUGGESTED : Follow-up


Consultant Gynecologist

DHEKIAJULI POLY CLINIC

Obstetric Report

Patient Name:POOJA D 26YR

Birthday:

Age:0

Sex:

Patient ID:2024-12-27-0003

Sonographer:

Gestations 1
CRL 2.04 cm Avg
CRL_GA 8w4d
CRL_EDD 04-08-2025

FHR 163.38 bpm
Average GA 8w4d
Average EDD 04-08-2025

Ultrasound Image:



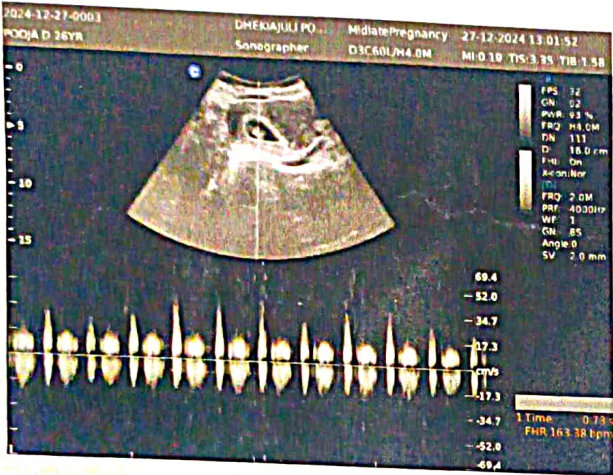

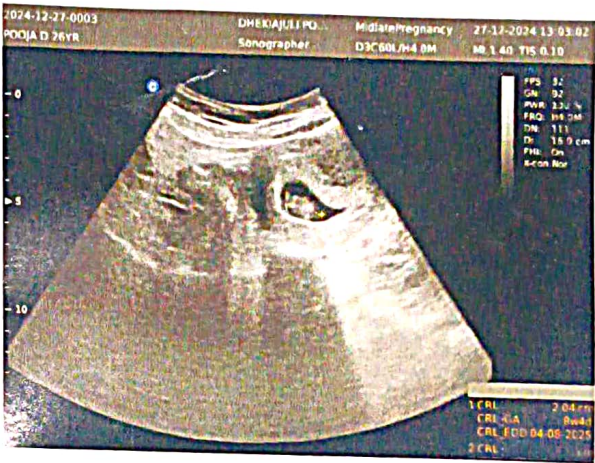

Description

Doctor's signature(or stamp)

Date

This report is used for clinical reference only, Not used as prove material.