

Obstetrics Report

Page 1/2

DHANWE HOSPITAL

Date of Exam: 02.02.2025

Patient / Exam Information

Patient ID: E73794-25-02-02-1
Name: NEHA BAHEKAR
Age: Female
Sex: Female

Gravida: 1
Para: 1
AB: 1
Ectopic: 1
Fetus: 1

LMP: 05.11.2024
GA(AUA): 12w4d
EDD(AUA): 13.08.2025

EDD(LMP): 12.08.2025
GA(LMP): 12w5d

Ref. Phys.
Comment

Ref. Phys.
Indication

Sonographer

DR.MRS.VISHAKHA
DHANWE

2D Measurements	AUA	Value	m1	m2	m3	Meth.	GP	GA
IT		1.40 mm	1.40			last		
CRL (Hadlock)	☒	60.09 mm	60.09			last	23.6%	12w4d
NT		1.20 mm	1.20			last		

Doppler Measurements	Value	m1	m2	m3	m4	m5	m6	Meth.
Left Uterine								
PS	221.45 mm/s	221.45						last
ED	95.25 mm/s	95.25						last
TAmx	130.34 mm/s	130.34						last
MD	80.96 mm/s	80.96						last
RI	0.57	0.57						last
PI	0.97	0.97						last
S/D	2.32	2.32						last
HR	101 bpm	101						last
Right Uterine								
PS	454.81 mm/s	454.81						last
ED	192.88 mm/s	192.88						last
TAmx	240.12 mm/s	240.12						last
MD	188.12 mm/s	188.12						last
RI	0.58	0.58						last
PI	1.09	1.09						last
S/D	2.36	2.36						last
HR	91 bpm	91						last
Fetal Heart Rate								
Ventricular FHR	171 bpm	171						avg.

डॉ. सौ. विशाखा धनवे
M.B.B.S., D.M.R.E.

सोनोग्राफी, एक्स-रे व सी.टी. स्कैन तज्ञ
Reg. No. 2009/02/0257



धनवे
सोनोग्राफी अँड
एक्स-रे सेंटर

■ जन्मना-खानसाब हाववे, बस स्टँड जवळ, जुने बायरलेस
अपॅरिमेंट बाजुला, गिखली, (: 08266) 284848, मो. 04406 08444
ने: Mrs. Neha Shubham Bahekar
अ: 29 Years
: F

Date: 02-Feb-2025
Study: OBSTETRICS
Ref By: Dr. Vitthal Kaluse DGO.DNB.(OBY)

OBSTETRIC ULTRASOUND (NT SCAN)

Indication- Evaluation of fetal growth & well being
LMP 05/11/2024 AGA by LMP 12 wks 05 days Assigned EDD by LMP 12/08/2025

E/o single live intrauterine pregnancy with changing presentation and lie
Cervical length is 34 mm. internal OS is closed
Placenta is developing posteriorly, homogenous, maturity grade zero, intact
in lower uterine segment. Lower edge is touching the internal os at present examination
Liquor is adequate for this gestation. Movements and cardiac activity regular HR 171 bpm

FETAL BIOMETRY

CRL 60 mm 12 weeks 04 days
AGA by USG 12 weeks 04 days EDD by USG 13/08/2025

Markers	Findings	Remark
Nuchal translucency	1.2 mm	Normal
Intracranial translucency	1.4 mm	Normal
Nasal bone	1.9 mm	Normal
Ductus venosus flow	triphasic flow	Normal
Tricuspid regurgitation	Absent	Normal
Two inflows & two outflows in fetal heart	Visualised	Normal
Choroid plexus, limb buds	Visualised	Normal
Uterine artery PI	Right 0.1 Left 0.9	Normal

IMPRESSION - 12 wks 04 days single live intrauterine pregnancy with satisfactory activity

Adv-Anomaly scan at 18-20 weeks of pregnancy

THANKS & REGARDS... Dr. Vitthal Kaluse DGO.DNB.(OBY)

Dr. Vishakha V. Dhanwe declare that while conducting ultrasonography on this patient, I have neither detected nor disclosed the sex of her foetus to anybody in any manner.

Dr. Vishakha Dhanwe
M.B.B.S., D.M.R.E.
Reg. No. 2009/02/0257

Name: NEHA BAHEKAR

Patient ID: E73794-25-02-02-1

GA Reference: GA(LMP)

Graph



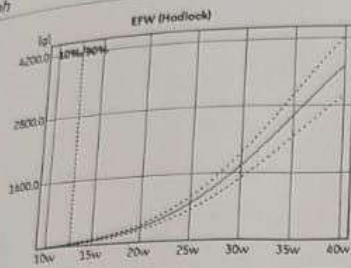

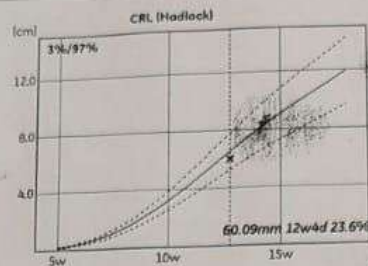

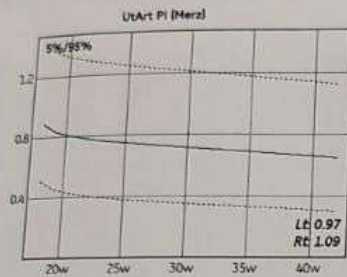

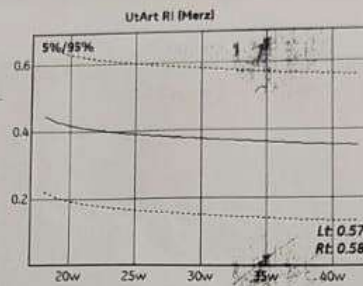

Date: 02.02.2025

Perf. Physician:

Sonographer:

DR.MRS.VISHAKHA
DHANWE

DHANWE