



SAHAYOG HOSPITAL, BHANDARA

Name	MRS KOYAL MAYUR...	ID	18-02-2025-0002	Exam. Date	18-02-2025
Gender	Female	Age	28yr 6m		
Diag. Physician	DR BHARAT LANJE...	Exam Type	FEATAL DATING		

(a) Avg., (m) Min, (M) Max, (L) Last

[OB]

Gravida 1

GA(LMP) 12w5d

Pctl. Crite... AUA

LMP 21-11-2024

AUA 12w5d

EDD(LMP) 28-08-2025

EDD(AUA) 28-08-2025

Fetal Biome...					GA		SD			
Avg.		1	2	3	12w5d±6d		Rem...	Rem...		
CRL	6.40	6.40			cm					
Fetal Cranium					GA		SD			
Last		1	2	3						
NT	1.39	1.39			m	Ma	-2.23*	Yagel		
NB	0.27	0.27			cm		-0.66	Sonek		
General		Avg.	1	2	3	Avg.		1	2	3
Fetal HR	157	157			b...					
Lt. Uterine A		Avg.				1	2	3	SD	
PSV		56.03				55.44	56.32	56.32	cm/s	
EDV		21.41				22.00	22.00	20.24	cm/s	
TAPV		32.27				32.50	32.48	31.83	cm/s	
TAMV		18.85				18.92	18.94	18.68	cm/s	
PGmax		1.26				1.23	1.27	1.27	mmHg	
PGmean		0.46				0.46	0.46	0.46	mmHg	
S/D		2.62				2.52	2.56	2.78		
D/S		0.38				0.40	0.39	0.36		
RI		0.62				0.60	0.61	0.64		
PI		1.07				1.03	1.06	1.13		
Rt. Uterine A		Avg.				1	2	3	SD	
PSV		78.32				-79.20	-79.20	-76.56	cm/s	
EDV		10.56				-9.24	-9.24	-13.20	cm/s	
TAPV		26.88				-27.09	-27.07	-26.47	cm/s	
TAMV		13.99				-14.19	-14.13	-13.65	cm/s	
PGmax		2.45				2.51	2.51	2.34	mmHg	
PGmean		0.49				0.49	0.49	0.50	mmHg	
S/D		7.42				8.57	8.57	5.80		
D/S		0.13				0.12	0.12	0.17		
RI		0.87				0.88	0.88	0.83		
PI		2.52				2.58	2.58	2.39		

Comment

DECLARATION

Dr. Vinaya (Lanjewar) Dec... Dr. BHARAT B. LANJEWAR
M.S. (Obst & Gynac) Fellowship...
in Reprouctive Medicine I have...

Dr. Bharat Lanjewar
MD (Obst & Gynac)
FCPNDT Reg. No. 23

Note : Disparity in Final Diagnosis Can Occur due to technical pitfalls i.e. False Positive & False Negative result. Hence please correlate all USG observations with Clinical & Other Investigations. Some foetal Congenital anomalies may be masked due to large size of foetus positioning and Oligohydromnios, No legal liabilities is accepted, Not for medico, legal purpose

Name	MRS KOYAL MAYUR KAWA..	Exam. Date	18-02-2025
ID	18-02-2025-0002	Gender	Female
BirthDate	14-08-1996	Age	28yr 6m
Height		Weight	
HR	bpm	BSA	
BMI		Accession#	
Institution	SAHAYOG HOSPITAL, BHA..	Diag. Physician	DR BHARAT LANJEWAR
Ref. Physician		Sonographer	DR BHARAT LANJEWAR
Exam Type	FEATAL DATING	Description	OBSTERIC USG NT SCAN

X Fetus A

[Pctl. Criteria: AUA]



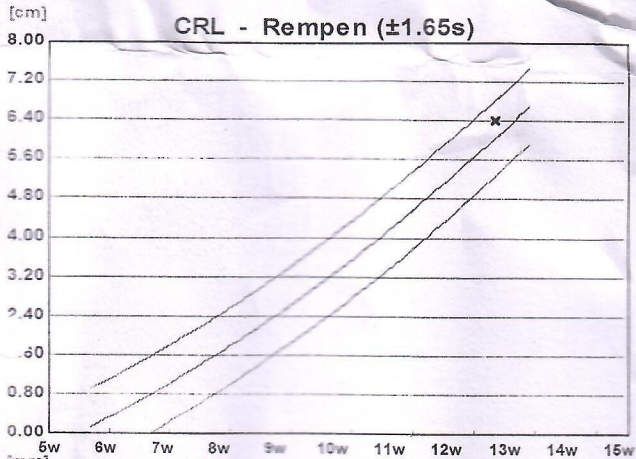

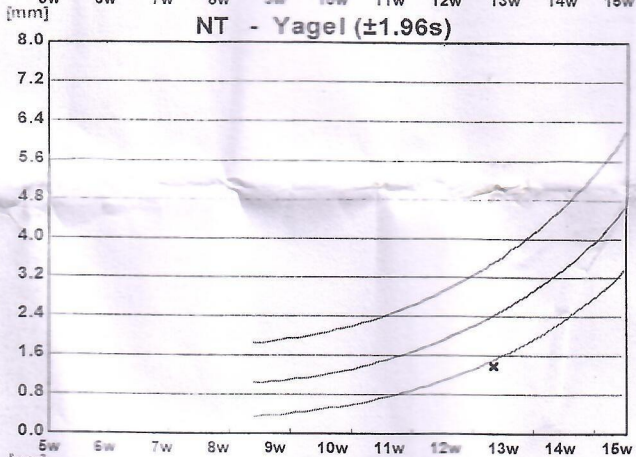

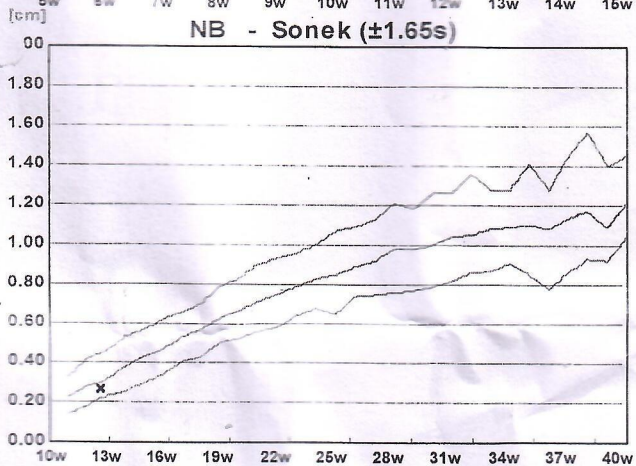

DECLARATION

Dr. BHARAT B. LANJEWAR M.D. Sonography
 declare that while performing sonography
 I have Neither detected nor suspected the
 sex of her fetus in any manner

18-02-2025 02:04:35 PM

- 1 -

Dr. BHARAT B. LANJEWAR M.D.
 MNC REG No. 45542
 OBST & GYNABCOLOGIST

SINGLE LIVE FOETUS OF 12.5 WEEKS MATURITY,
PLACENTA POSTERIOR.
LIQUOR ADEQUATE. NT, IT SEEN APPEAR NORMAL, NASAL BONE SEEN, DV
DOPPLER APPEAR NORMAL. 4 CHAMBER HEART SEEN, NO TR, THREE VESSELS
UMBILICAL CORD SEEN,
NO OBVIOUS FOETAL MALFORMATIONS SEEN AT PRESENT TIME OF SCANNING.
CX NORMAL. MEAN UTERINE DOPPLER PI IS 1.795 THAT IS 66 PERCENTILE IS
NORMAL.

