



मेधा डायग्नोस्टिक्स
32 Slice अडवांस्ड सीटी स्कॅन
4D/3D सोनोग्राफी अँड डिजिटल एक्स-रे सेंटर

डॉ. जितेश के. शेर्कुरे
DR. Jitesh K. Serkure
MBBS-GMC, Nagpur
MD - Radiology IGGMC Nagpur.
DNB - Radiology, NBE, Delhi.
(Reg No. 2016/12/4963)
नगर परिषद गार्डनच्या बाजूला, खिस्तानंद चौक जवळ, नागपूर रोड, ब्रह्मपुरी, जि. चंद्रपूर

Name: Mrs. Sneha Sachin Lanje	Age: 31 Years	Sex: F
Ref: Dr. Sneha Lanje (Parwate) Mam		Dt.: 04 Mar 2025

COLOUR DOPPLER -

	RI	PI	S/D	Percentile of PI
Right Uterine Artery	0.7	1.9	4.1	99 Centiles
Left uterine Artery	1.0	3.7	--	Pathological

Right uterine artery and left uterine artery reveal high resistance flow.

CONCLUSION:

- Single live intrauterine pregnancy corresponding with 13 weeks 1 day.
- The fetal growth is consistent with period of amenorrhea.
- Nuchal scan is within normal limits.
- High resistance flow in bilateral uterine artery. (High risk of preeclampsia/TUGR)

Assigned EDD by LMP -08/09/2025

Suggest- Dual marker and combined risk assessment.
Anomaly scan between 19-20 weeks.

All fetal measurements including fetal weight are subject to known statistical variations. Not all anomalies can be detected on ultrasound due to varying fetal position, amounts of liquor, fetal movements and abdominal wall thickness.

DECLARATION OF DOCTOR - I, Dr Jitesh Serkure declare that while conducting ultrasonography/image scanning, I have neither detected nor disclosed the sex of her foetus to anybody in any manner.

DR. JITESH K. SERKURE
MBBS, MD (Radiology)
DNB(Radiology)
Consultant Radiologist.
MBBS, MD, DNB.
Radiology
Reg. No. 2016124963

© For Appointments : 9307867598 / 9665424695

Investigation have their own limitations. The science of radiology diagnosis is on the interpretation of various shadows, produce by both the normal and abnormal tissues. This report represent some of the various possibilities. Please note that radiographic findings needs clinical correlation and other investigation for final diagnosis. Further evaluation and follow up is suggested for each and every imaging report. This document is not for medical/legal purposes.



AnyScanner



Name: Mrs. Sneha Sachin Lanje	Age: 31 Years	Sex: F
Ref: Dr. Sneha Lanje (Parwate) Mam		Dt.: 04 Mar 2025

REAL TIME ULTRASOUND - FIRST TRIMESTER (NT SCAN)

Parameters	Value	Parameters	Value
LMP	02/12/2024	EDD by LMP	08/09/2025
Menstrual Age	13 Weeks 1 days	EDD by present scan.	08/09/2025
Average GA by USG	13 Weeks 1 days	EDD by first dating scan	--

Single live intrauterine fetus with normal cardiac activity and fetal movements.

RL : 7.0 cms = 13 weeks 1 day

Normal cardiac activity seen. Fetal heart rate - 161 bpm.

Nuchal translucency measures 0.6 mm. (< 5 centiles - within normal limits)

Nasal bone is well visualized and appears ossified.

Intracranial translucency is well visualized.

Ductus venous show normal flow in atrial systole.

No e/o tricuspid regurgitation.

Amniotic fluid is adequate.

Placenta is differentiated developing posteriorly with grade 0 maturity.

Internal os is closed. Cervix measures 4.4 cms.

Fetal stomach, spine, limbs, four chamber heart are well visualized and appears normal.



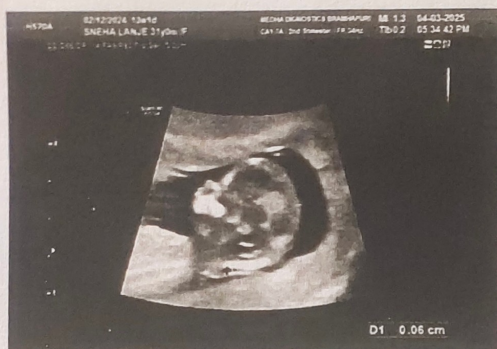

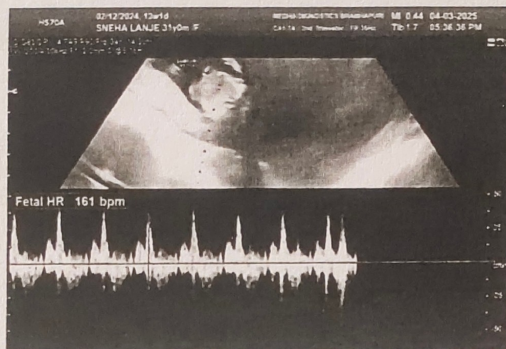

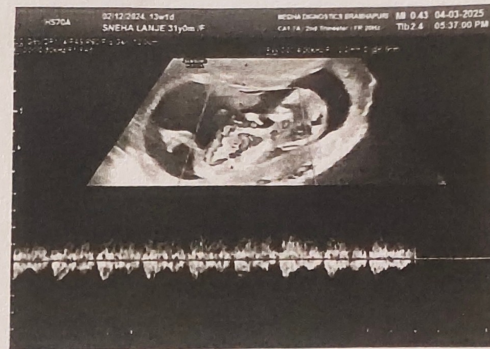

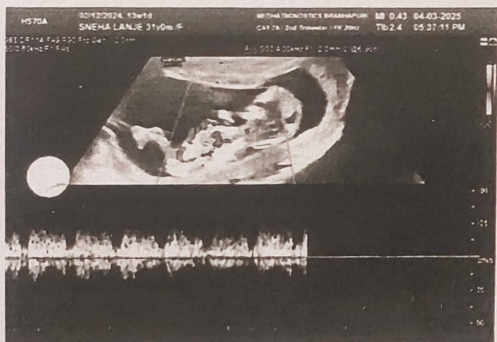

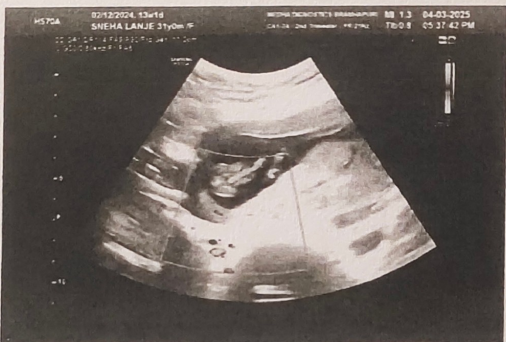

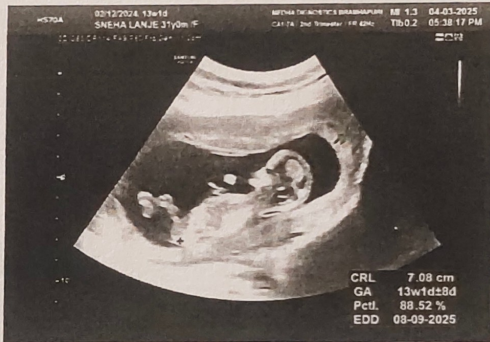

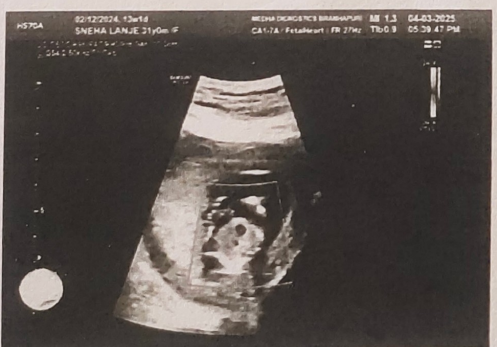

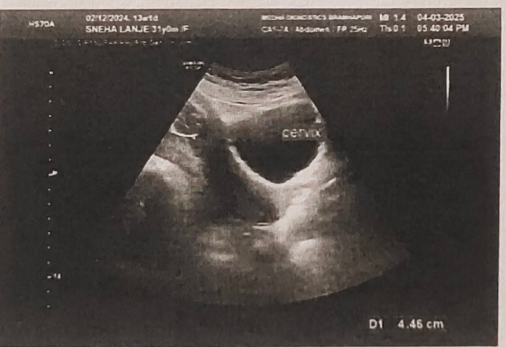

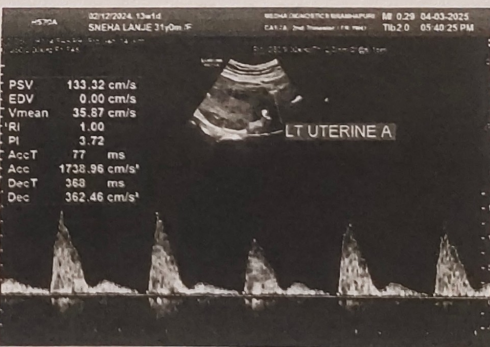

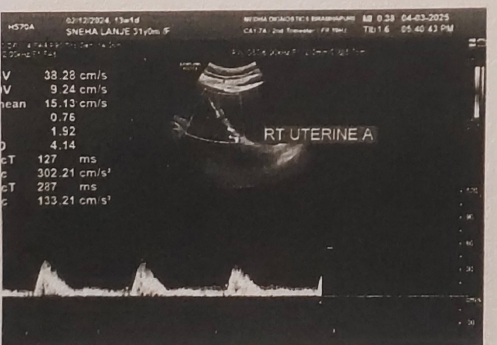

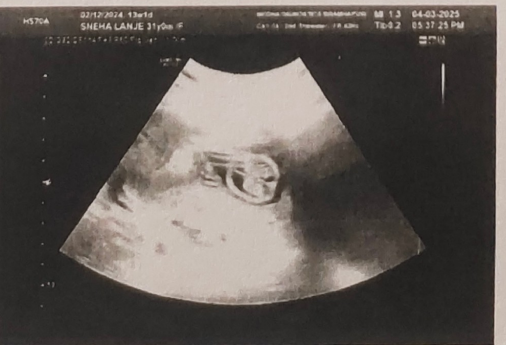

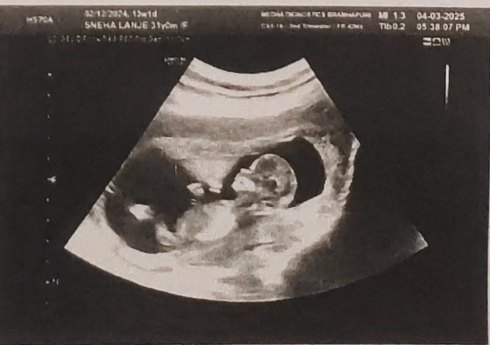

Name	SNEHA LANJE	ID	04-03-2025-0046	Exam. Date	04-03-2025
Gender	Female	Age	31yr 0m		
Institute	MEDHA DIGNOSTICS...				

[OB]

LMP	02-12-2024	EDD(LMP)	08-09-2025	GA(LMP)	13w1d
AUA	13w1d	EDD(AUA)	08-09-2025	Pctl. Criteria	EDD(LMP)

Fetal Biometry	Avg.	1	2	3	GA		Pctl.		
CRL	7.08	7.36	6.67	7.08	cm L...	13w1d±8d	Hadlo...	88.52	Remp...
General				Avg.	1	2	3		
Fetal HR				161	161			bpm	Last