

RAKESH URO CARE

डा० अभिनव कुमार

एम०बी०बी०एस० (पैट), एम०एस० (जेनरल सर्जरी),
एम०सी०एच० (यूरोलॉजी), एफ०एम०ए०एस० (यूरोलॉजी) पुणे,
पूर्व सिनियर रेजिडेन्ट-फोर्टिस हॉस्पिटल, नई दिल्ली,
पूर्व यूरोलॉजिस्ट मेडिकल कॉलेज, त्रिवेन्द्रम, केरल



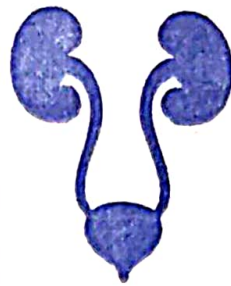

Near Drishtipunj Eye Hospital,
Saguna More, Bailey Road,
Patna | Mob.: 6299700519

मूत्र एवं गुर्दा रोग विशेषज्ञ

BIOPSY FORM

Date

Name : Shri Bhogwan Roy

A/S : 73/M

Disease : Prostatomegaly

History : No LUTS & AOK

Operation : Trans Rectal Biopsy L & R

Specimen : Prostatic tissue Core

Investigation : Kindly do H & E of given
Prostate for
PSA:- 7150.0

LABORATORY TEST REPORT

Name	: Mr. SHRI BHAGWAN RAI	Reg. No	: 0532503040003
Sample ID	: A1874975	SPP Code	: SPL-BH-111
Age/Gender	: 73 Years/Male	Collected On	: 04-Mar-2025 12:14 PM
Referred by	: Dr. ABHINAV KUMAR (MBBS, MS, M.CH, FMAS)	Received On	: 04-Mar-2025 01:42 PM
Referring Customer	: Rakesh Uro Care	Reported On	: 04-Mar-2025 03:40 PM
Primary Sample	: Whole Blood	Report Status	: Final Report
Sample Tested In	: Serum		
Client Address	: Shop.No.4,Shyama Residency		



CLINICAL BIOCHEMISTRY

Test Name	Results	Units	Biological Reference Interval
-----------	---------	-------	-------------------------------

Prostate-specific Antigen (PSA)	>150.00	ng/mL	0.0-4.0
---------------------------------	---------	-------	---------

(Method: CLIA)

Interpretation:

- PSA is a glycoprotein present in the cytoplasm of the epithelial cells and ducts of the prostate and in the prostatic carcinoma.

Increase PSA has been seen in:-

- Prostatic cancers.
- Benign prostatic hyperplasia.
- Prostatitis.
- Prostatic infarction.
- In the case of rectal manipulation of the prostate