

Patient Name	SMT. PRINCY SACHDEV	Date: 01.03.2025
Ref. by	DR. MRS U NNIIGAM. DGO	

OBSTETRIC SONOGRAPHY (NT, NB SCAN.)

LMP: 04.12.2024 - 12.3 WKS.

BPD	21.8 mm	13.4 wks
FL	9.4 mm	12.6 wks
CRL	66.4 mm	13.0 wks
NT	1.4 mm	

- Nasal bone seen, approximate length is 3.2 mm.
- Single live intrauterine fetus is seen in **unstable** presentation at the time of examination.
- Fetal cardiac activity is noted.
- Fetal muscular movements noted.
- Amniotic fluid is normal for the period of gestation.
- Fetal stomach and visualized spine appears normal.
- Placenta is **anterior** and situated in **upper** segment.
- Placenta shows **Gr 0** maturity.

It is not possible to visualize entire fetus/ all fetal parts on routine scan, hence possibility of missing out congenital anomaly/ies will always remain there. This scan does not include evaluation of cardiac status and anomaly also. Possibility of missing out multiple pregnancies at any stage of gestational period remains there.

OPINION - SINGLE LIVE INTRAUTERINE FETUS OF AVERAGE MATURITY OF 13 WEEKS 1 DAYS $\pm$ 1.5 WKS. NORMAL FLW NOTED IN DUCTUS VENOSUS. KINDLY CORRELATE WITH BLOOD MARKER REPORTS.

PS : All concerned are here by requested to bring / send the report for correction of any typographical mistake (which is purely un intentional.)

[Handwritten signature]



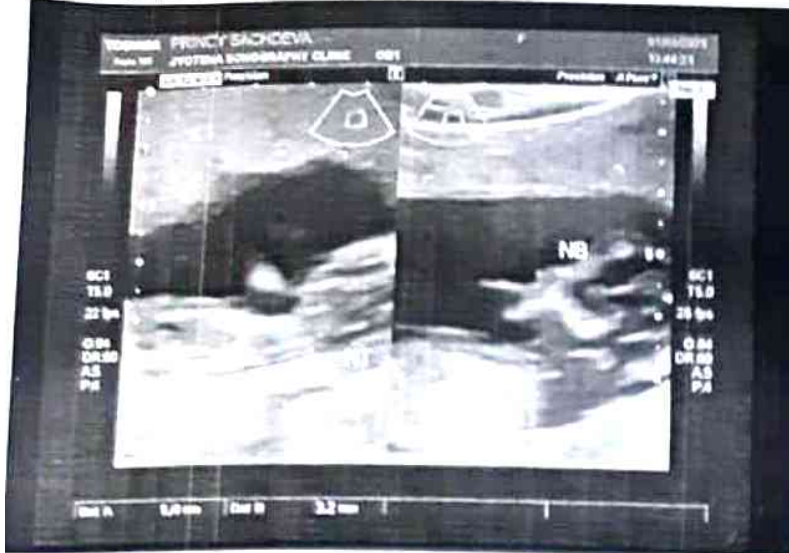

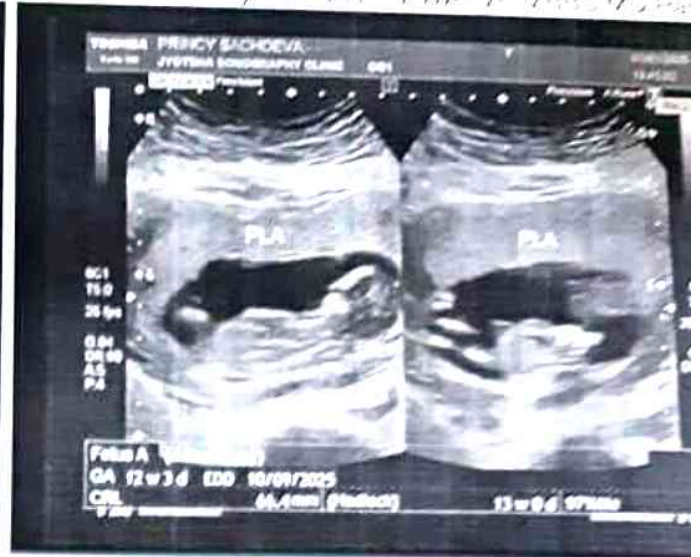

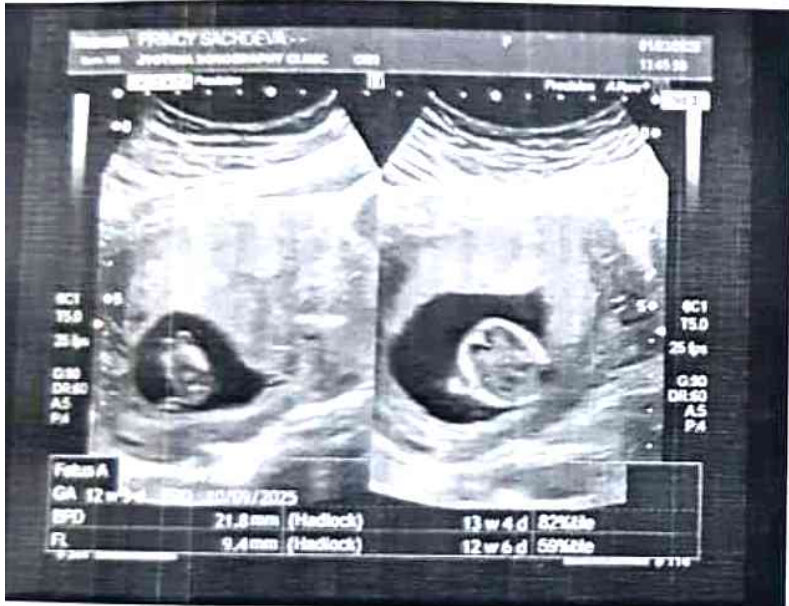

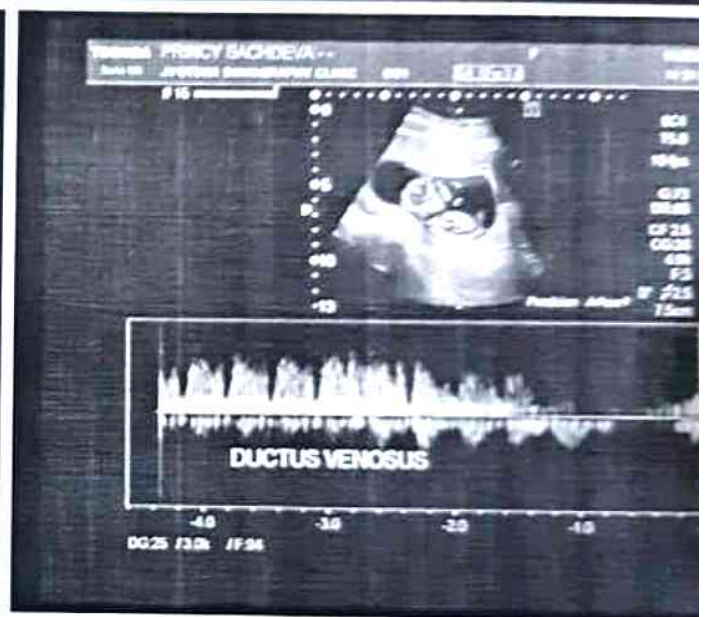

- Fetal stomach and visualized spine appears normal.
- Placenta is **anterior** and situated in **upper** segment.
- Placenta shows **Gr 0** maturity.

It is not possible to visualize entire fetus/ all fetal parts on routine scan, hence possibility of missing out congenital anomaly/ies will always remain there. This scan does not include evaluation of cardiac status and anomaly also. Possibility of missing out multiple pregnancies at any stage of gestational period remains there.

OPINION – SINGLE LIVE INTRAUTERINE FETUS OF AVERAGE MATURITY OF 13 WEEKS 1 DAYS $\pm$ 1.5 WKS. NORMAL FLW NOTED IN DUCTUS VENOSUS. KINDLY CORRELATE WITH BLOOD MARKER REPORTS.

PS : All concerned are here by requested to bring / send the

डॉ. भीमती उमा मिश्राम

एम.बी.बी.एस., डी.जी.ओ.
उत्तुलि एवं स्त्री रोग विशेषज्ञ
Reg No. 12737/MH



कहली नर्सिंग होम

शहीन द्वार, नई बस्ती, कहली
मोबा : 9877479181
फोन : 07622-432181

● भ्रूणसंरक्षक का समय : प्रातः 11 बजे से 3 बजे तक ● शाम 6 बजे से 8 बजे तक ● (उपचार अवकाश) ●

नाम Pratibha Sachdev W/o Nareesh Sachdev उम्र 32/4 दिनांक 26/02/25

पता 01119

रक्त समूह Infant

प्ले 94610

Temp - 4/10/24

11/02/25

PM 11/11

Adv.

CBC

Blood Group

Blood Sugar

TSH

HIV

HBSAG

VDRL

Urine M

AL Sugar

NT Scan 12-14 Week

Double Marker

Target Scan 18-20 Week ✓

Quadruple Marker

जॉब की अगली तारीख

Adh Nigleed
Double Marker

Cap mayer

Loose Temp

100 min
Temp

4/3/25

2 min 4/3/25
Cap mayer
Loose Temp

me

1



भारत सरकार
Government of India



प्रिन्सी सचदेवा
Princy Sachdeva
जन्म तिथि/DOB: 26/06/1993
महिला/ FEMALE

7069 8244 3456

VID : 9165 3041 2282 8763

मेरा आधार, मेरी पहचान

Issue Date: 13/09/2012

More
Share

OCR

Note