

Dr. Verma's Multispeciality Hospital (V.M.H.)

डॉ. नेहा माडुरवार (वर्मा)

M.B.B.S., M.S., D.N.B., (Gynaec & Obstetrics)
F.M.I.S., Laparoscopic Surgeon &
Fertility Specialist
Fellowship in Infertility Treatment



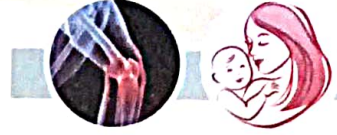

डॉ. अमित व्ही. वर्मा

M.B.B.S., D. Ortho (Mumbai)
Trauma, Joint Replacement
& Arthroscopy Surgeon

Nagpur OPD Timing : Morning - 11.00 am to 2 pm Evening - 7.00 pm to 9.30 pm
Khaperkheda OPD Timing : Morning By Appointment Evening - 3.00 pm to 6.00 pm
(Sunday strictly by Appointment Only)

Patient Name :

Date:- 06/03/2025

Name of patient: - Mrs. PRIYANKA SURYAVANSHI

Age: - 35 Yrs.

Ref by : - Dr. NEHA MADURWAR (MBBS, MS, DNB, FMIS)

OBSTETRIC SONOGRAPHY

- Single, LIVE, Foetus seen in uterine cavity.
- Gestation age of foetus 13 weeks 5 day which is corresponding with Menstrual age. (LMP 05/12/2024 calculated gestation age 13 weeks 0 days).
- Foetal heart activity seen. Heart rate is 168beats/minutes.
- Foetal movements present.
- Chorionic frondosum (future placenta) is posterior, TOUCHING INTERNAL OS
- Internal OS closed.
- THERE IS A SUBCHORIONIC HAMEATOMA IN LOWE R SEGMENT OF UETRUS OF SIZE 2.3 CMS X 1.0 CMS .
- Fetal spine and both upper and lower limbs visvalised
- Gastric bubble seen
- Nuchal translucency is 1.1mm
- Nasal bone visvalised .
- MEASUREMENTS:-
 - CRL (Crown Rump Length) ----- 7.3 Cm = 13 weeks 4day.
 - BPD [Biparital Diameter] ----- 2.4 cm = 14 weeks 1 days.
 - HC [Head circumference] ----- 8.3 cm = 13 weeks 4 DAYS.
 - FL [Femoral length] ----- 1.3 cm = 14 weeks 0 days.
 - AC [Abdominal circumference] — 7.1 cm = 13 weeks 5 days.
- EDD by LMP----- 11/09/2025
- EDD BY USG – 06/09/2025
- Cervical length is 4.5 cms
- Estimated fetal weight – 83 gms
- THERE IS A UTERINE FIBROID OF SIZE 2.2 CMS X 2.1 CMS
- THERE IS A LEFT CORPUS LUTEAL CYST OF SIZE 3.0 CMS X 2.6 CMS

Dr. Neha Madurwar Verma
M.S., D.N.B., Obstetric and Gynecologist FMIS
V. Care Clinic, Regd. No. 2011/05/1620

