

Plot No. 4, H. No. 546/768N, LGF-1, Hardoi Road,
Near Era Medical College, Sarfaraz Ganj, Lucknow-226003

Date 13/03/25 Temp Test Requisition Form Collection Time 11:58 AM
Name Mrs. Savika Kathayat Age/Sex 35/F
Address
Phone
Test to be done DR. Anup Singh

→ NIPT

Height 5 feet 1 inch

Weight 51 kg

Are you Taking Any Medicines ? D.O.B - 01/12/1989

Any other Significant Information

Sample taken by *Shubham*

No. of Vials
Received

Sample Received at Lab by

Signature

NAME: MRS. SARIIKA KATIYAR REF BY: DR. ANITA SINGH	AGE: 36 YRS/ FEMALE DATE: 13/03/2025
---	---

EARLY MORPHOLOGY SCAN (NT/NB SCAN)

LMP: -19/12/2024, GA by LMP: - 12weeks 0days. EDD by LMP: -25/09/2025

Single intrauterine gestation is seen containing a foetus. Foetal movement and cardiac activity are normal. Placenta is posterior with grade 0 maturity. Retroplacental area is clear. Amniotic fluid is adequate in volume.

CRL – 5.8cm, 12weeks 2days.

Gestational age is 12weeks 2days, EDD by USG – 23/09/2025

Foetal heart rate	=	163Bpm
Nuchal Translucency	=	1.2mm
Intracranial Translucency	=	0.3mm
Nasal Bone	=	3.9mm

Nasal bone is visualized and is normal. Ductus venosus shows normal waveform. No gross anomaly seen. Umbilical cord has two arteries. No TR seen. Foetal limbs appear normal. Cervical length is normal 4.6 cm. Internal Os is closed.

MATERNAL UTERINE ARTERY DOPPLER SCREENING

UTERINE ARTERY	PI	RI	NOTCH	REMARKS
Right side	2.1	1.0	No notch	
Left side	1.8	0.7	No notch	Bilateral no notch

IMPRESSION:

SINGLE LIVE FOETUS OF 12WEEKS 2DAYS MATURITY WITH NORMAL EARLY MORPHOLOGY SCAN.

Declaration of doctor conducting ultrasonography / Image scanning. I, Dr. Anand Srivastava the undersigned declare that while conducting ultrasonography/ image scanning, I have neither detected nor disclosed the sex of her fetus to anybody in any manner.

Please correlate clinically and further investigations.



Dr. ANAND SRIVASTAVA
 MBBS, DMRD (IPGMER-SSKM, KOLKATA)
 DNB (RADIO DIAGNOSIS-MEDANTA, GURUGRAM)

DISCLAIMER: THE SCIENCE OF RADIODIAGNOSIS IS BASED UPON THE INTERPRETATION OF VARIOUS SHADOWS PRODUCED BY BOTH NORMAL AND ABNORMAL STRUCTURES IN HUMAN BODY AND IS NEITHER ACCURATE NOR COMPLETE. FURTHER CLINICO-PATHOLOGICAL CORRELATION IS MANDATORY FOR FINAL DIAGNOSIS. THIS REPORT IS NOT MEANT FOR MEDICO-LEGAL PURPOSE

TRANSCRIBED BY: -ADITI

Contact: +91 808 116 5611 | +91 639 356 4456 | Email: anaykadiagnosticsimaging@gmail.com

Address: Awadh Square, Sector - I, Ashiyana, Lucknow



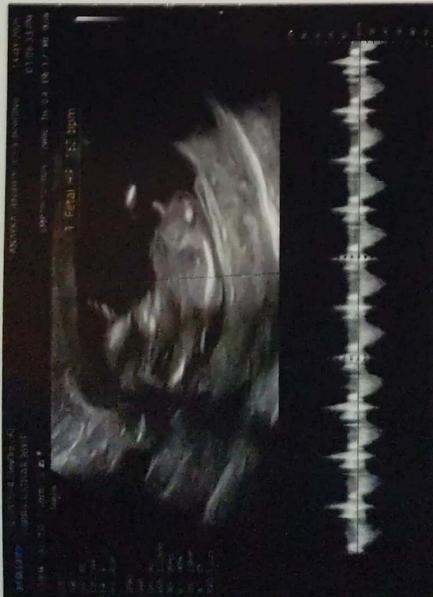

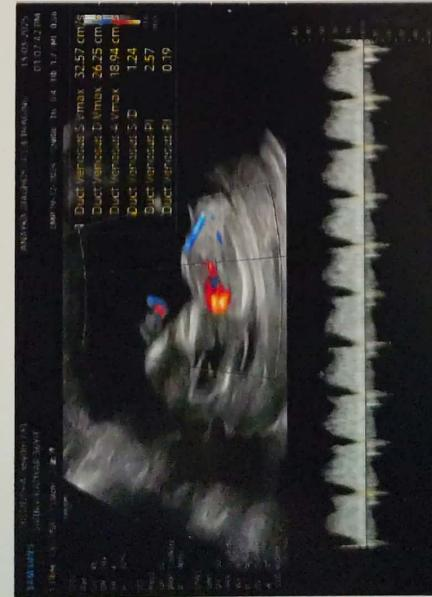

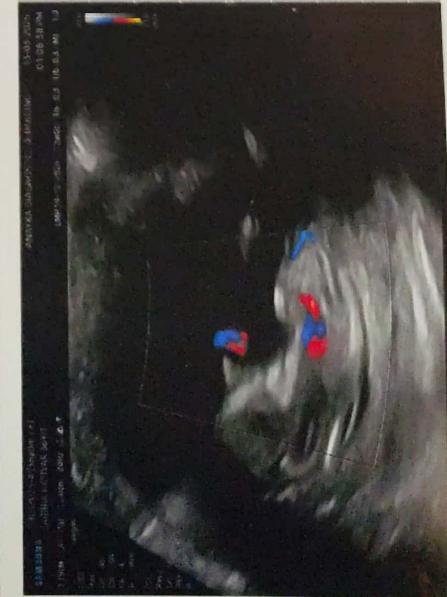

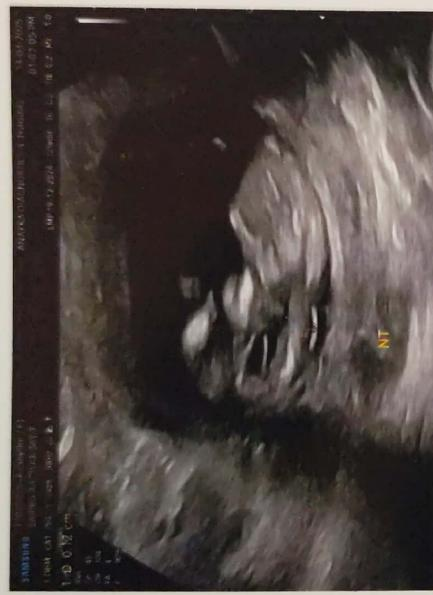

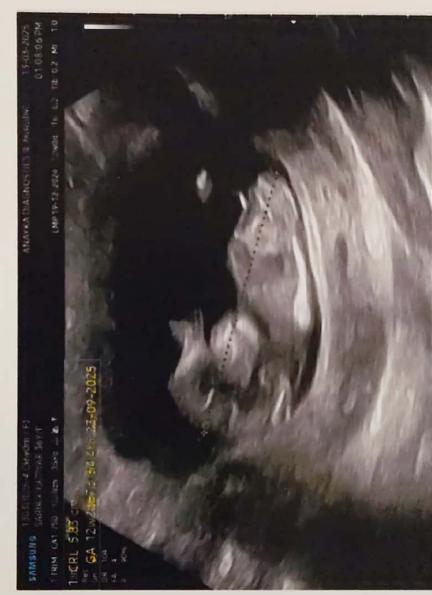

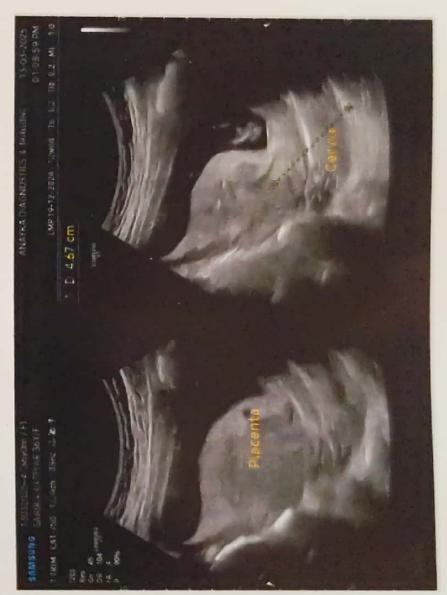

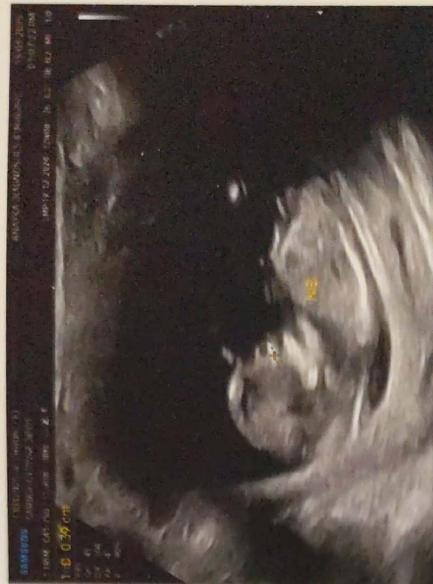

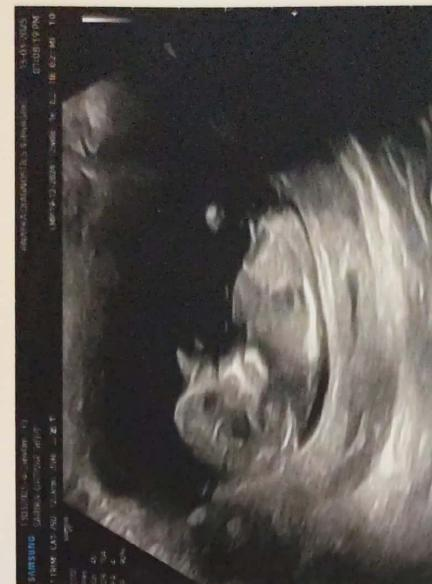

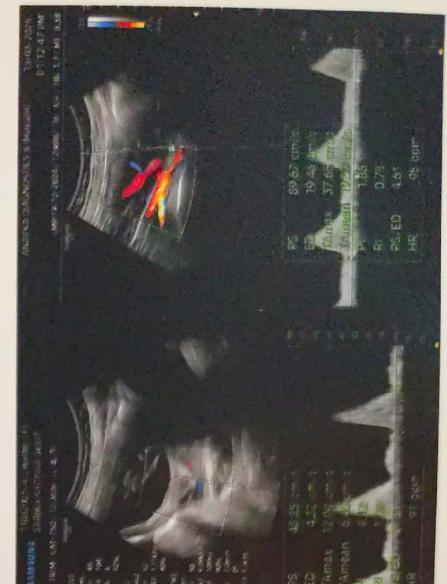

भारतीय विशिष्ट पहचान प्राधिकरण
भारत सरकार
Unique Identification Authority of India
Government of India

नामोंकन नं. / Enrollment No 1171/02553/00875

To,
सारिका कटियार
Sarika Katiyar
D/O Sheela Katiyar
PLOT NO-940, RADHA VIHAR, RAWAT PUR
Rawatpur S.O
Rawatpur Kanpur Nagar
Uttar Pradesh 208019
9935537021

Ref: 152 / 06D / 156291 / 156412 / P



UE272989610IN



आपका आधार क्रमांक / Your Aadhaar No. :

2974 3390 7163

आधार — आम आदमी का अधिकार



भारत सरकार
GOVERNMENT OF INDIA



सारिका कटियार
Sarika Katiyar
जन्म वर्ष / Year of Birth : 1989
संतुलिता / Female



2974 3390 7163

NOTE_B_PRO

D CAMER

आधार — आम आदमी का अधिकार



Scanned with OKEN Scanner